



fibroid



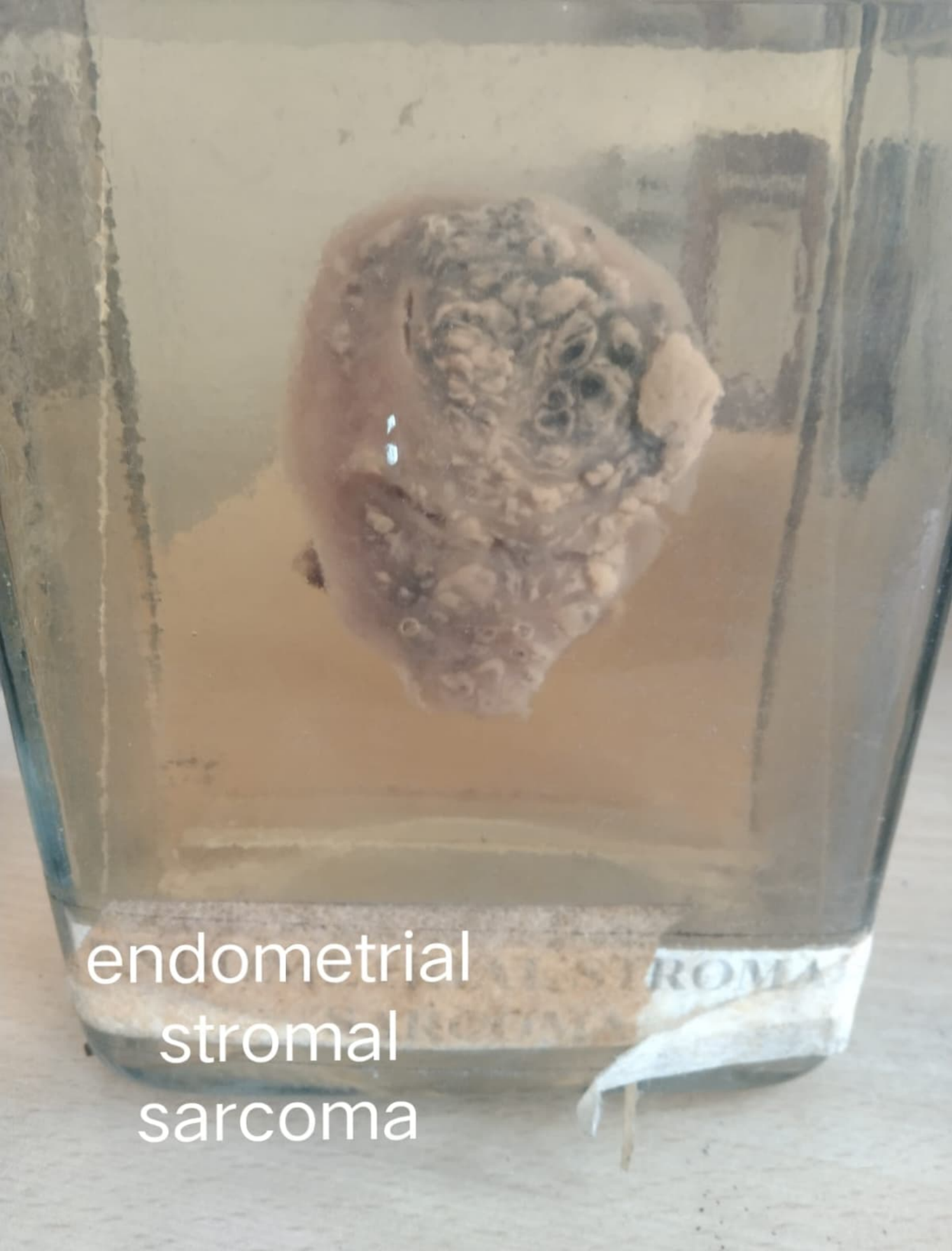

endometrial
stromal
sarcoma



benign cystic
teratoma



tubal



anencephaly



Circumvallate
placenta



Ca Cervix



v.mole