Supine view Xray: dilated bowel with complete rings- small bowel obstruction - feather like appearance in jejunum



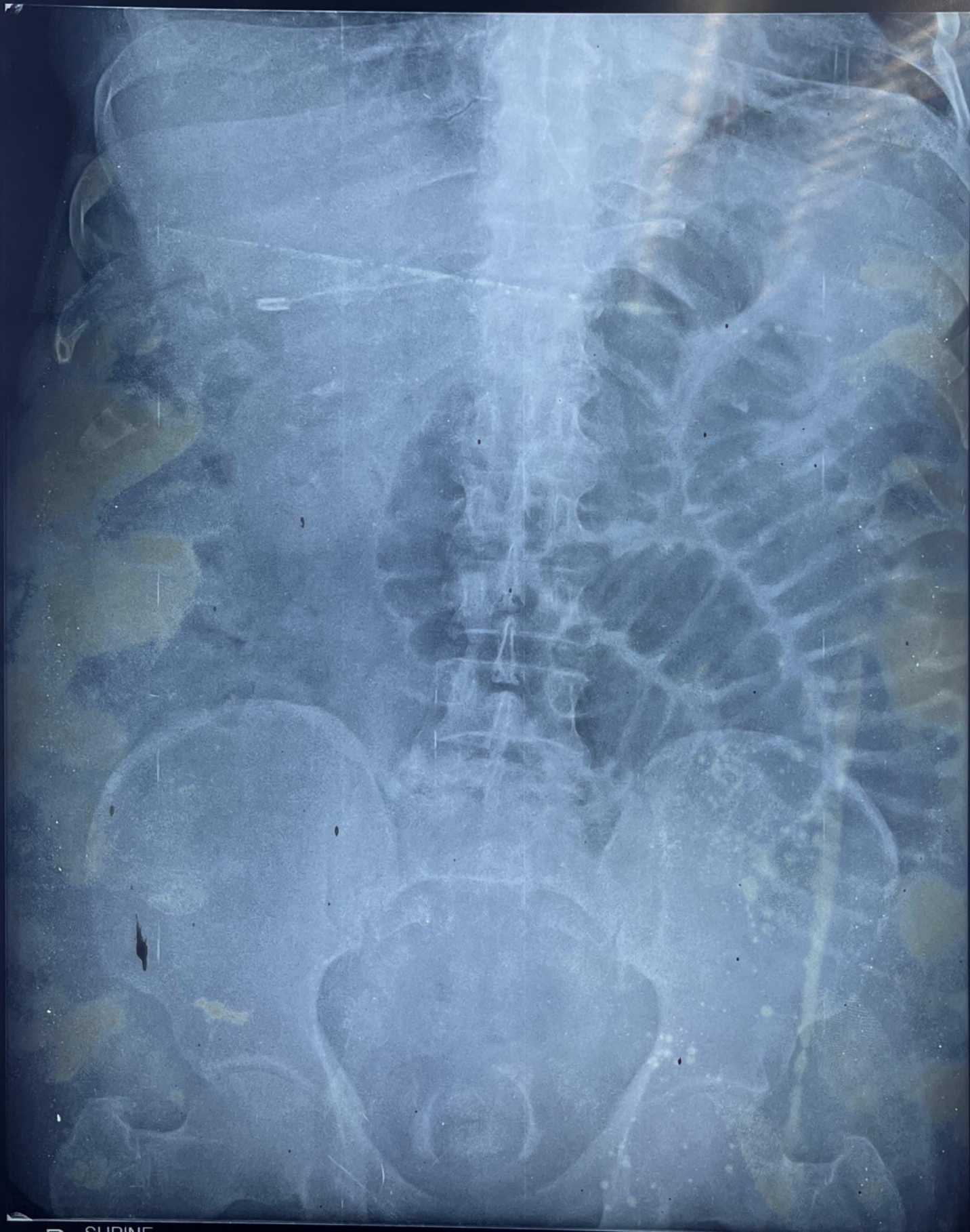

Free air under diaphragm-hollow viscus perforation



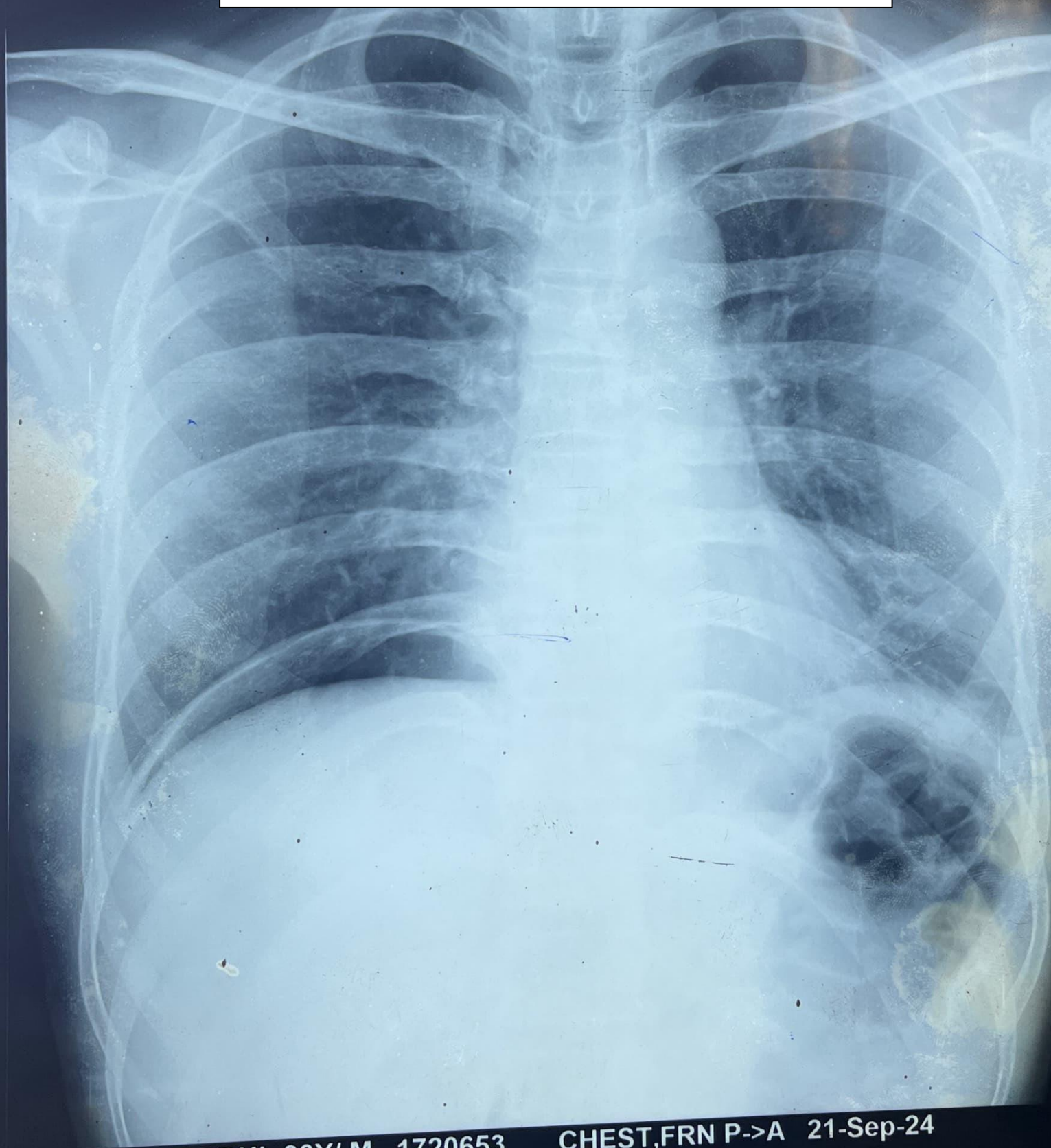

ABDUL 30Y/ M 1720653 CHEST,FRN P->A 21-Sep-24
GOVERNMENT MEDICAL COLLEGE, ERNAKULAM

BRIGHTNESS

POWER

R

.Free air under diaphragm- hollow viscus perforation

RASHEED 36Y/M 16293995 CHEST,FRN P->A 03-Feb-24
GOVERNMENT MEDICAL COLLEGE FRNAKUL AM

BRIGHTNESS
CONTROL

POWER

PRADEEP / 43Y\1412386\M\01-Jun-2023\CHEST

LOURDES HOSPITAL, KOCHI
W 4082 L 2039

PRADEEP / 43Y
1412386
M
01-Jun-2023/1
Im 1

Left massive hemothorax with mediastinal shift to right

L



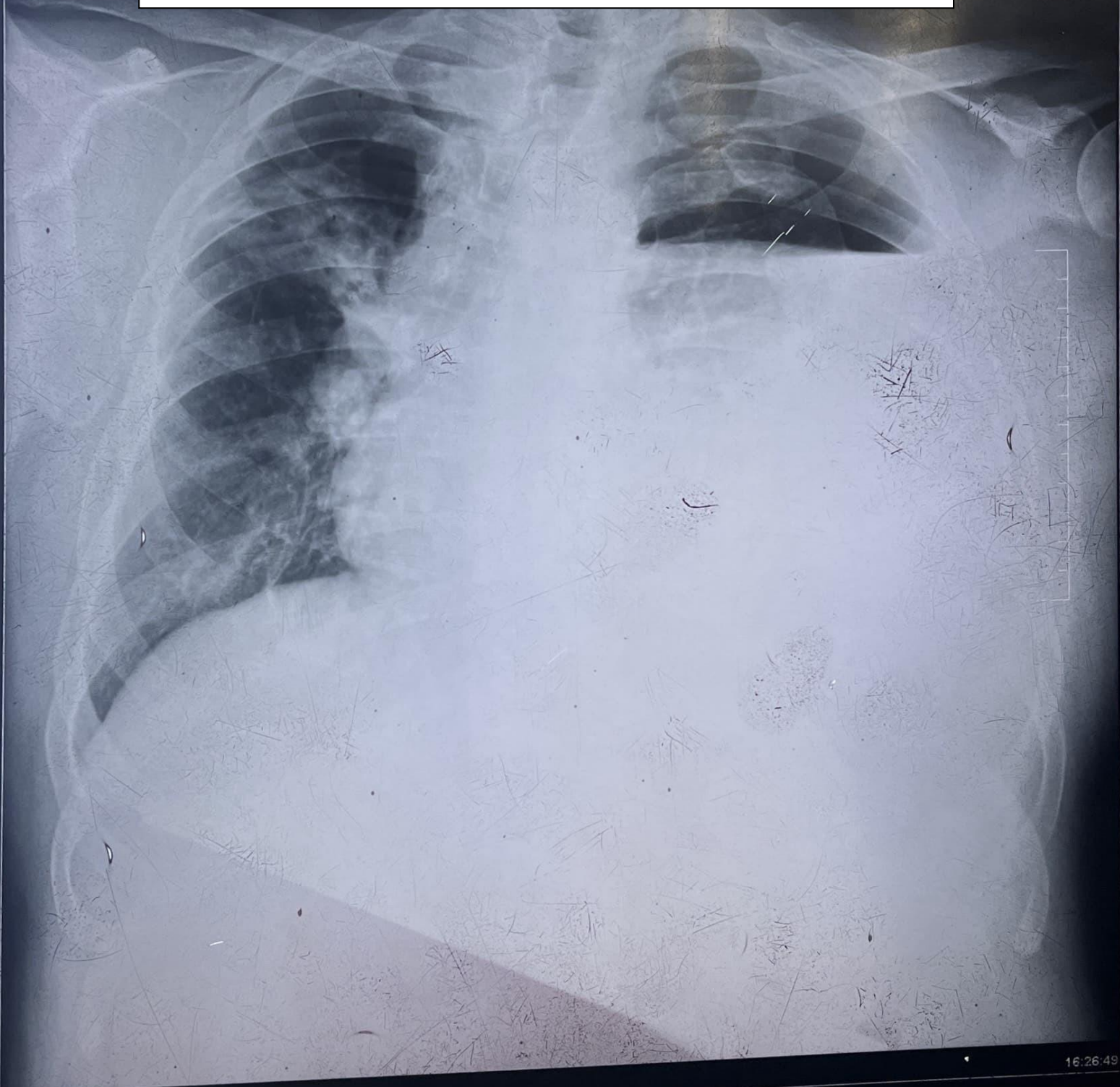

16:26:49

LOURDES HOSPITAL, ERNAKULAM

BRIGHTNESS
CONTROL

POWER

ated by,

Xray Erect view- multiple air fluid levels suggestive of intestinal obstruction



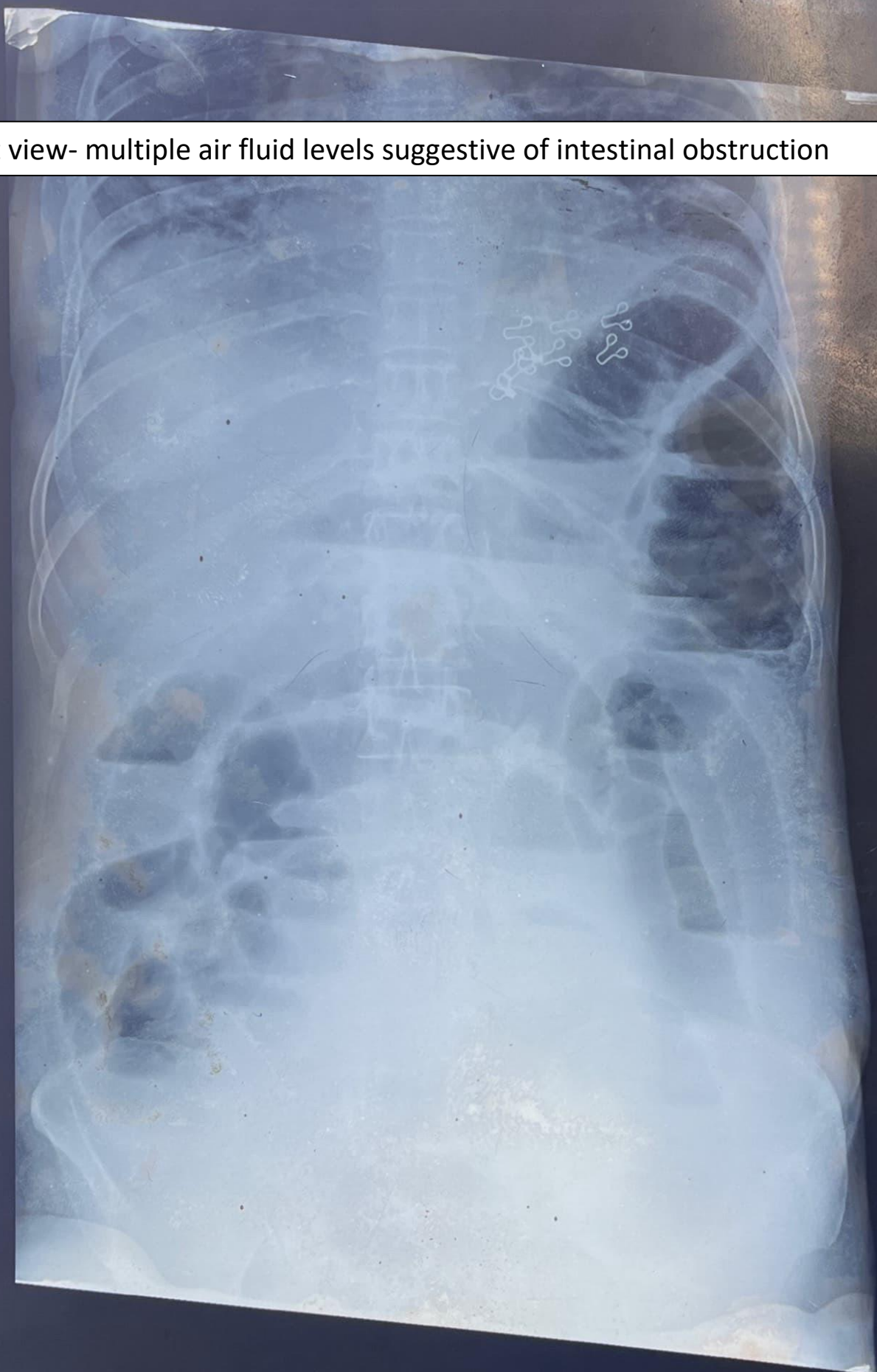

UPRIGHT

PUSHPA 45/F 14994 ABDOMEN, UPRIGHT 29-09-22
GOVERNMENT MEDICAL COLLEGE, ERNAKULAM.

Xray erect view- multiple air fluid levels intestinal obstruction

®

8cm

Xray erect view- multiple air fluid levels intestinal obstruction...
? coarse opacities on right side- suggestive of fecal impaction

R

RAGHAVAN 80/M 820956 ABDOMEN UPRIGHT 29-12-2018
GOVERNMENT MEDICAL COLLEGE ERNAKULAM

.Xray erect view- multiple air fluid level,complete rings- small bowel obstruction



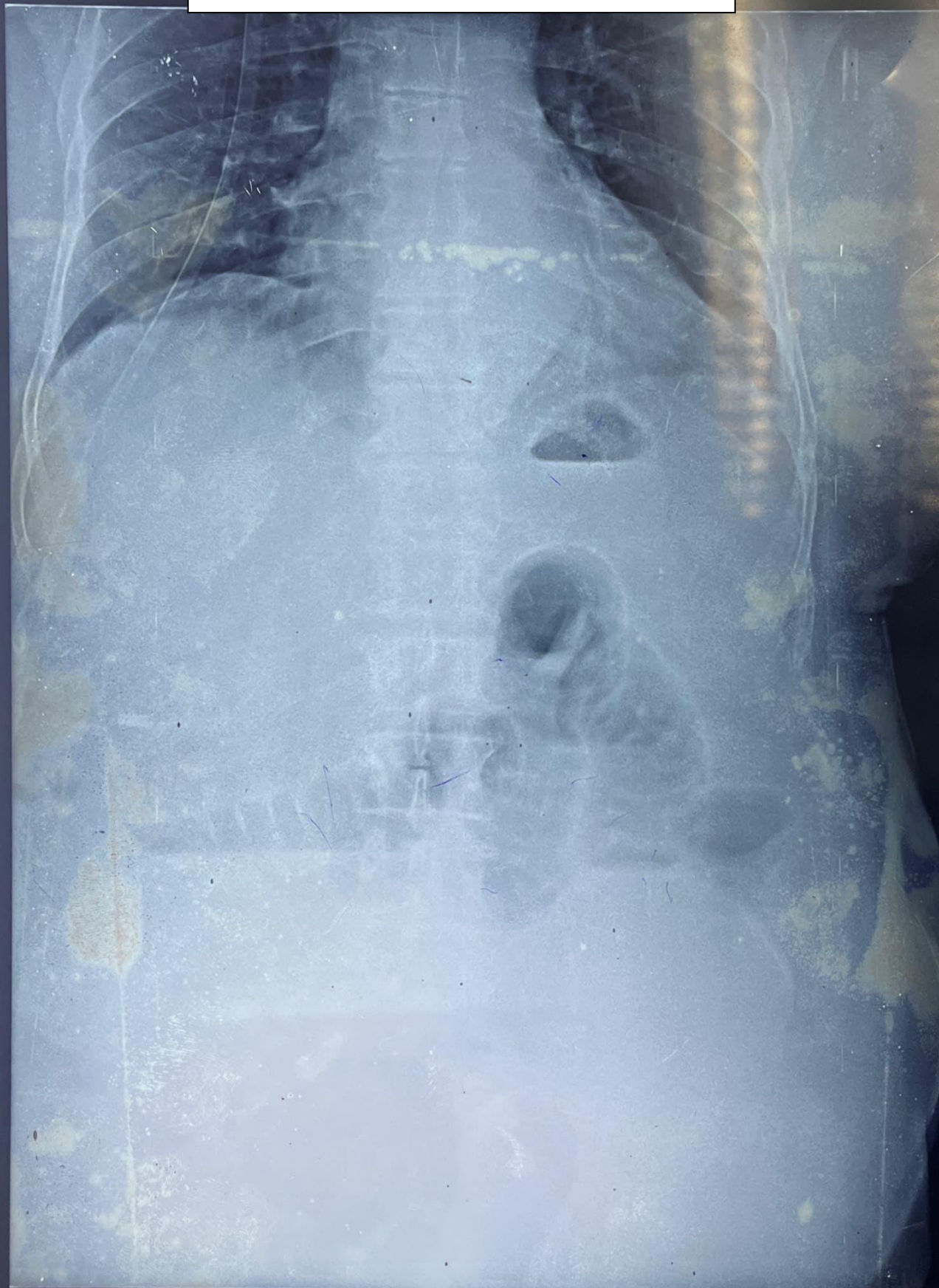

ERECT L

®
SUPINE

Xray supine - dilated loops, mild obstruction, rectal gas shadow present

Xray supine - haustration + rings--> small+large
bowel obstruction



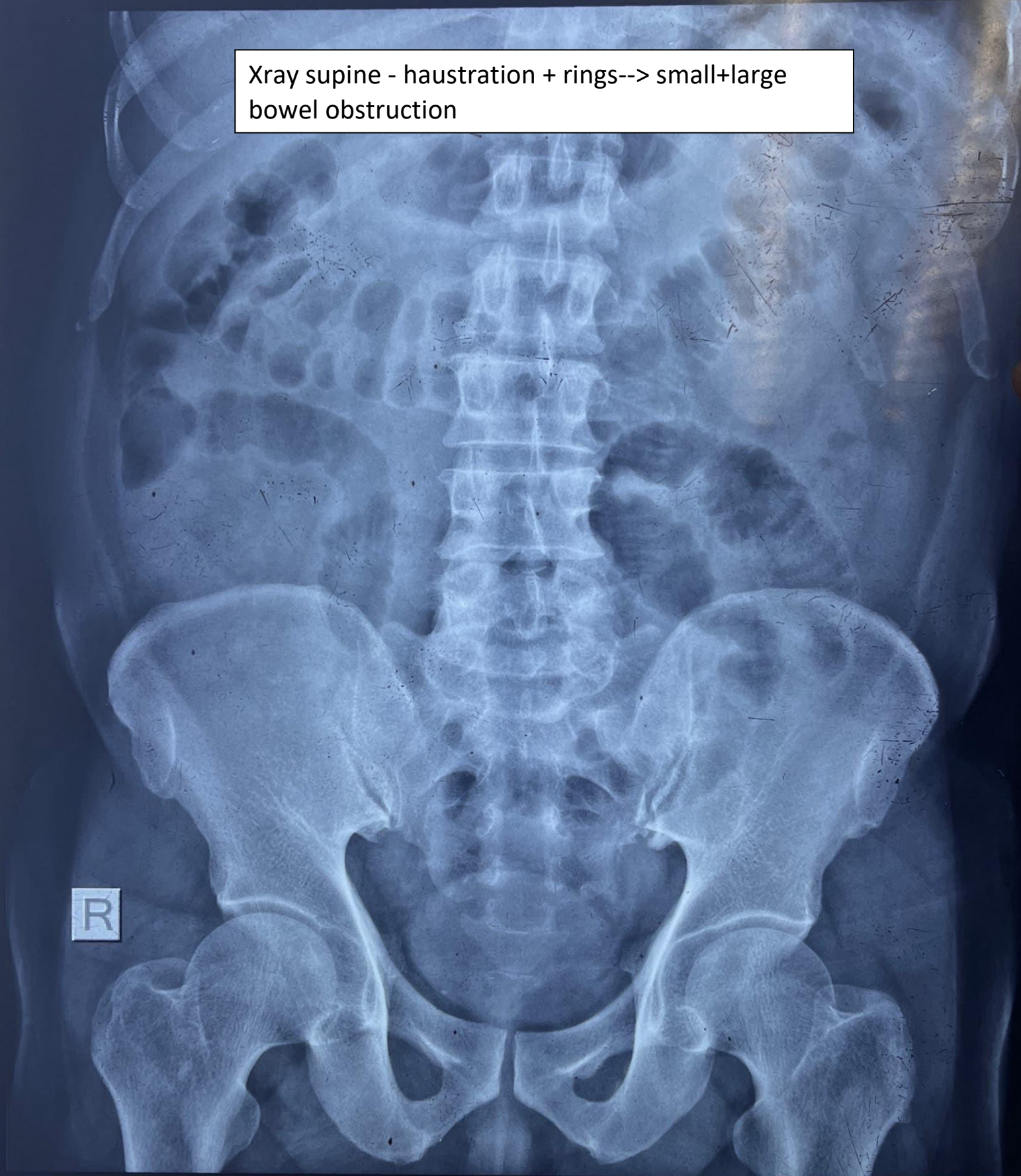

T tube cholangiogram with duodenal filling+ few filling defects

423 R

Obstruction- Large bowel



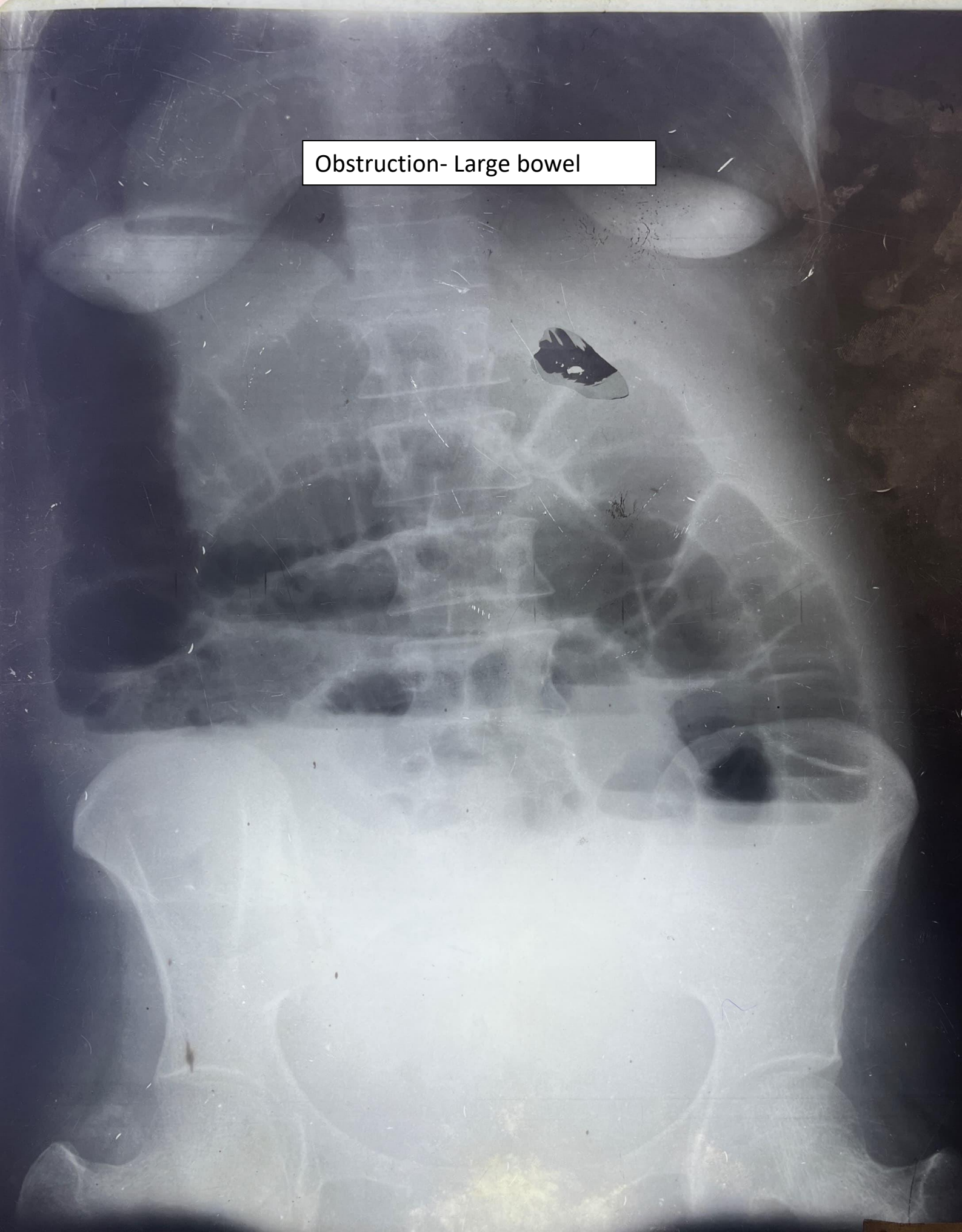

IVP+ ureteric calculi

2129 R

KLQKKO H2 322806

R

Xray shoulder joint with clavicle feature + rib fracture
and hemothorax



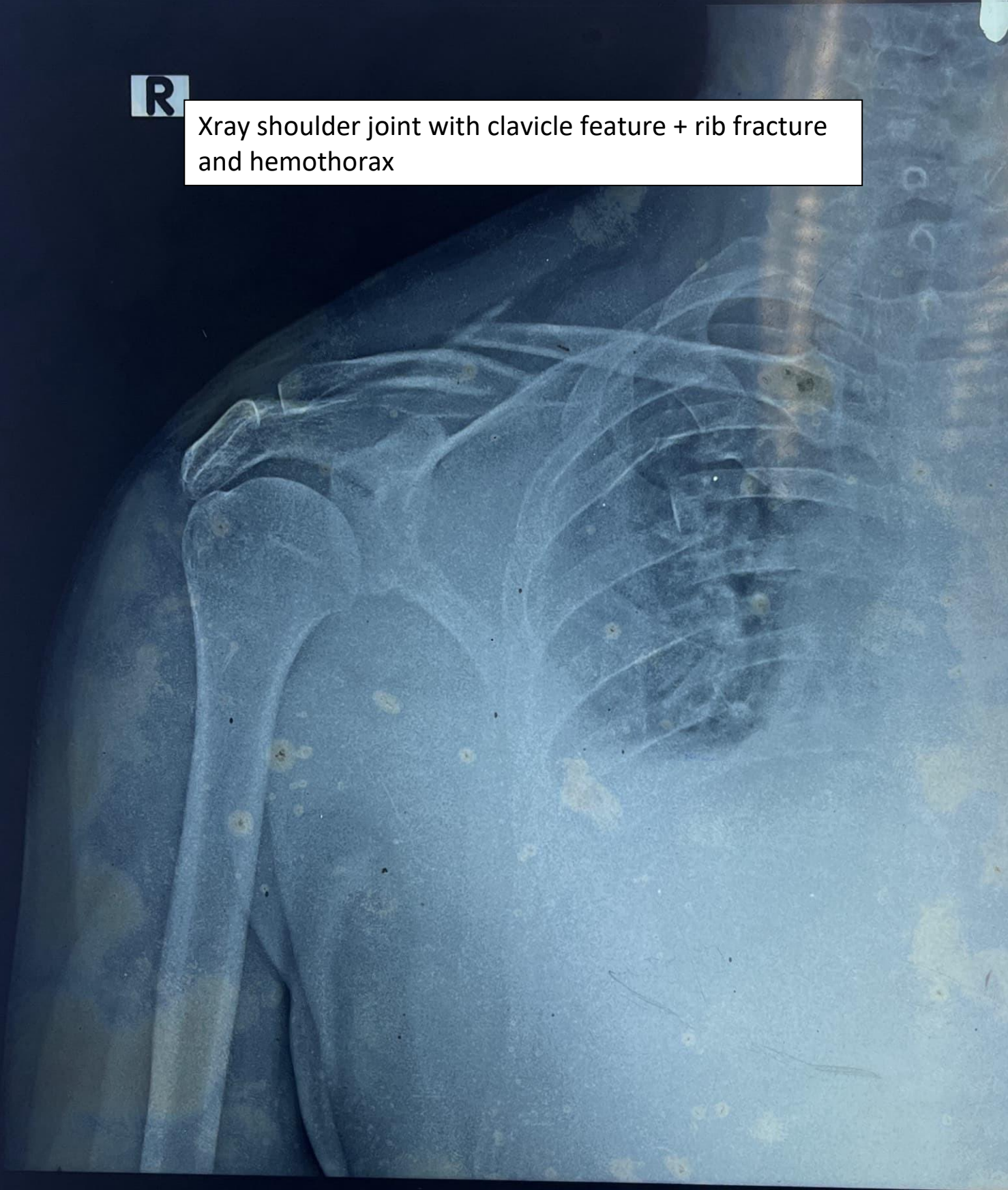

SABU 44Y/M 149909 SHOULDER JNT,FRN 14-10-22
GOVERNMENT MEDICAL COLLEGE,ERNAKULAM.



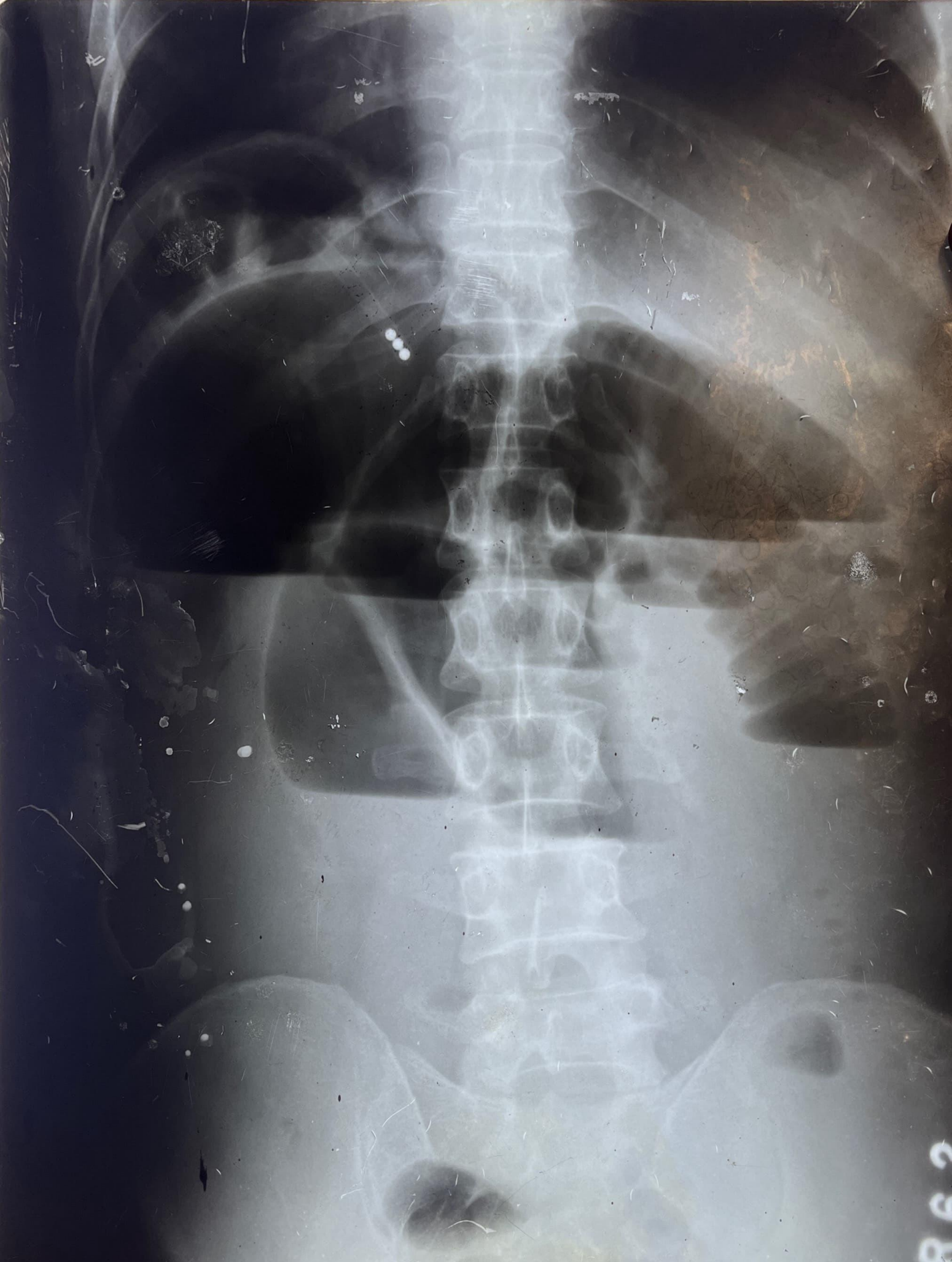

free air under diaphragm+ obstruction

Right sides lower rib fractures...obliteration of
cardiophrenic and costophrenic angle also
....s/o hemothorax also

