

CORNEAL ULCER



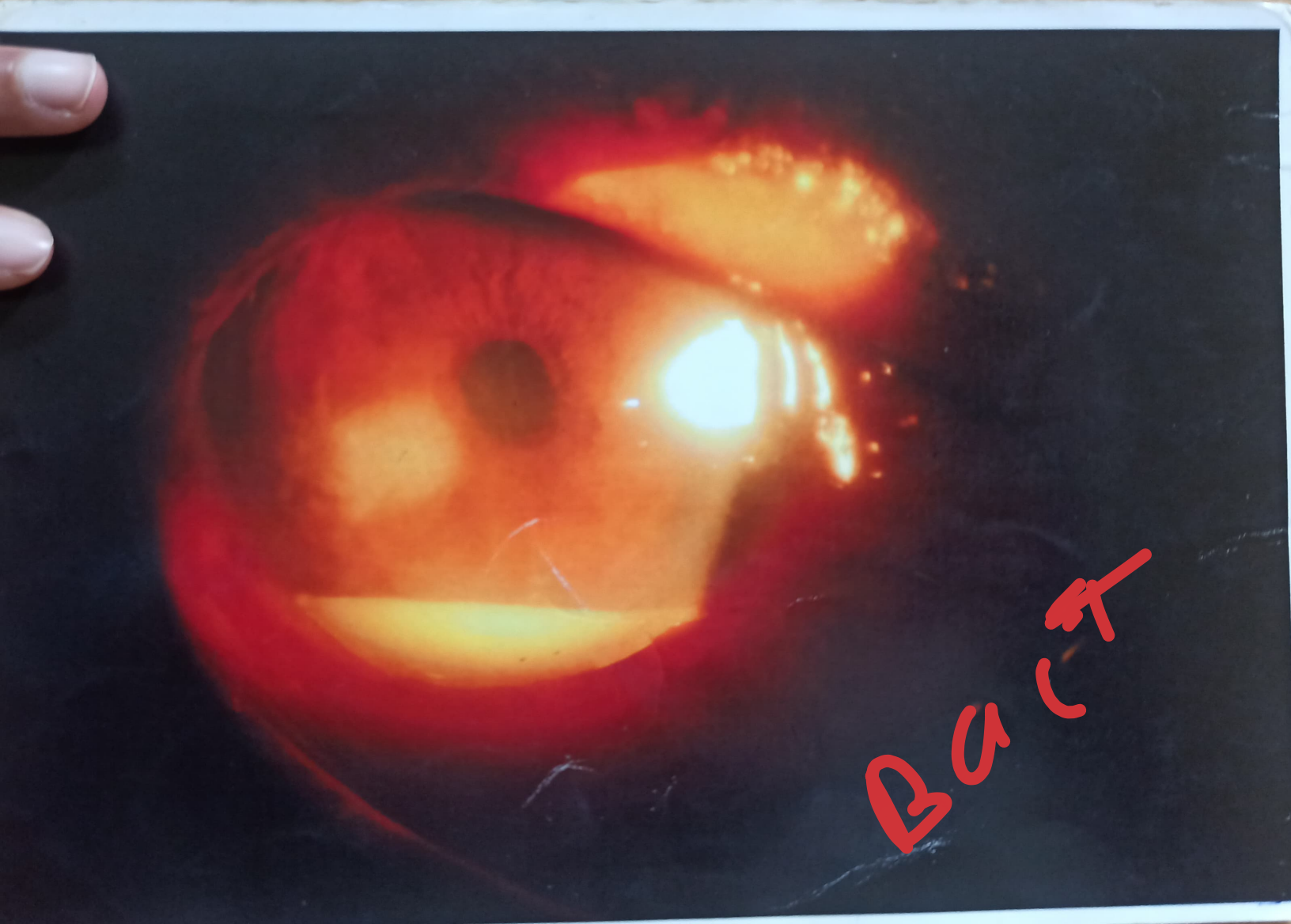

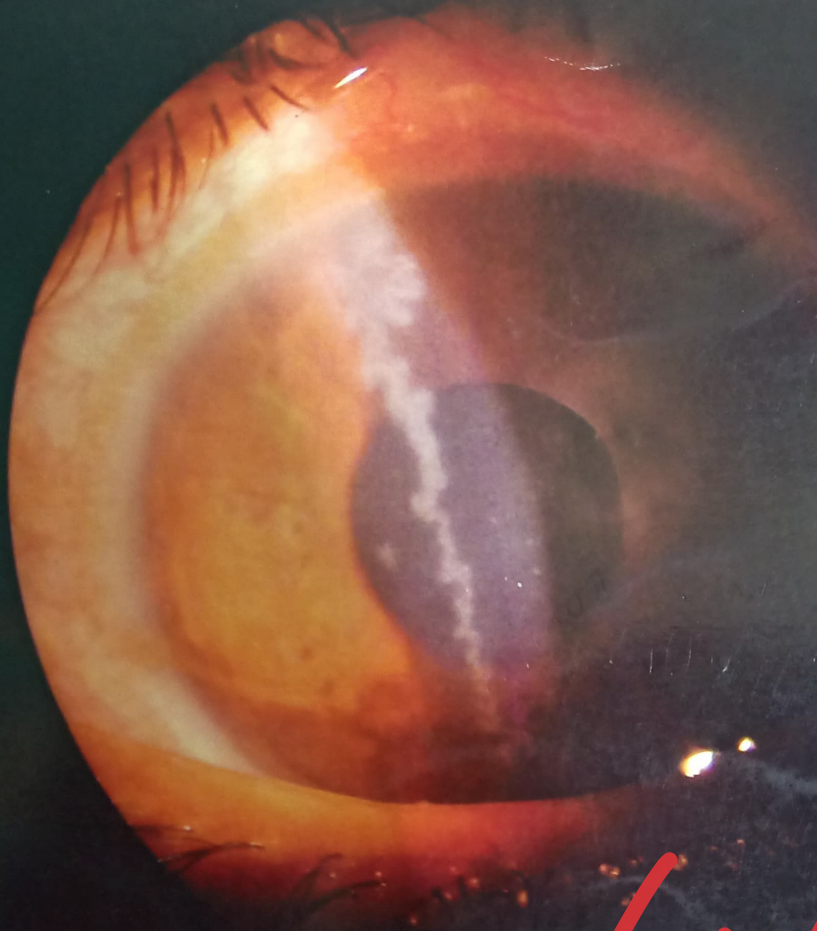

DENDRITIC ULCER

lesion



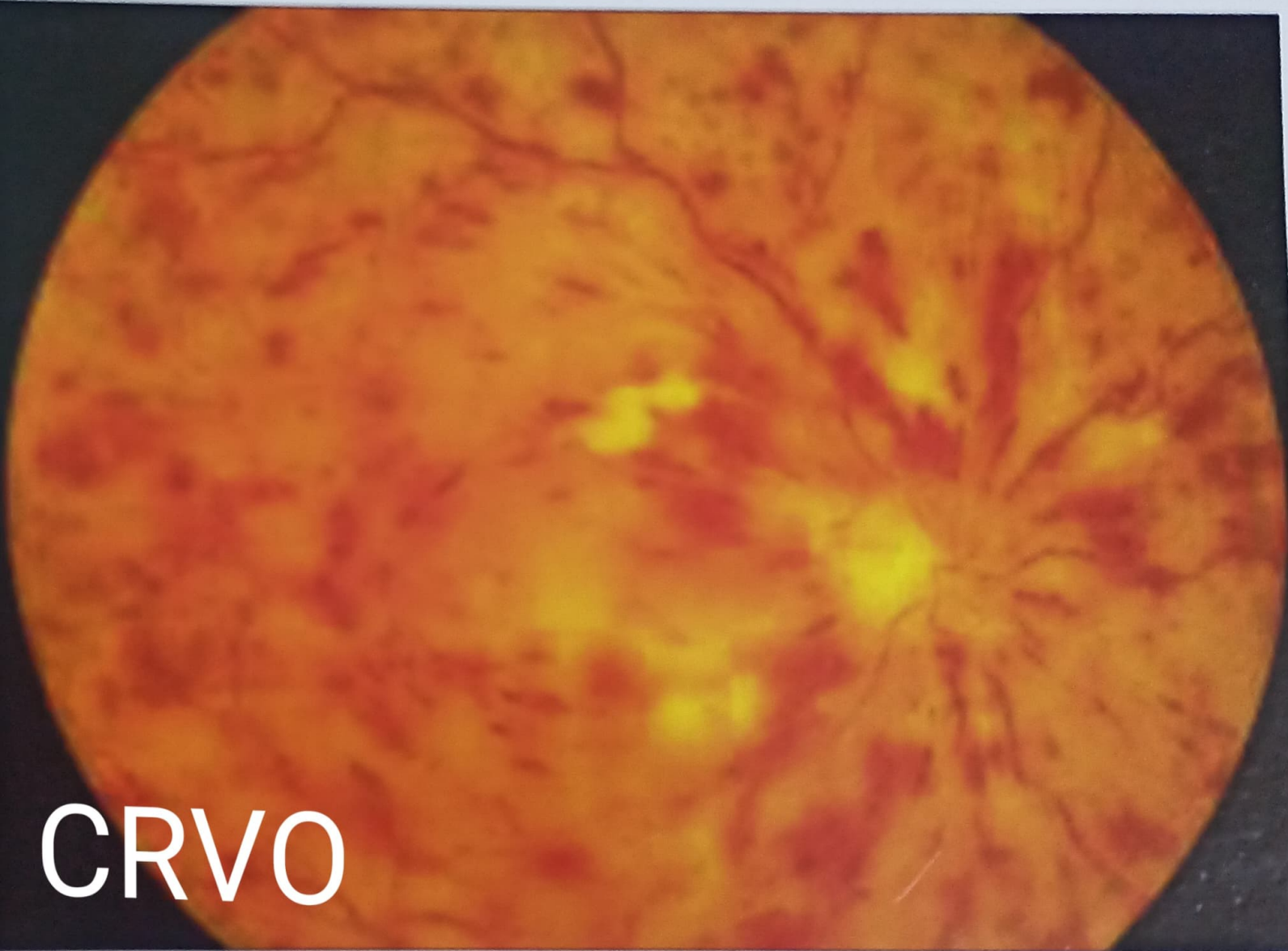

CRVO



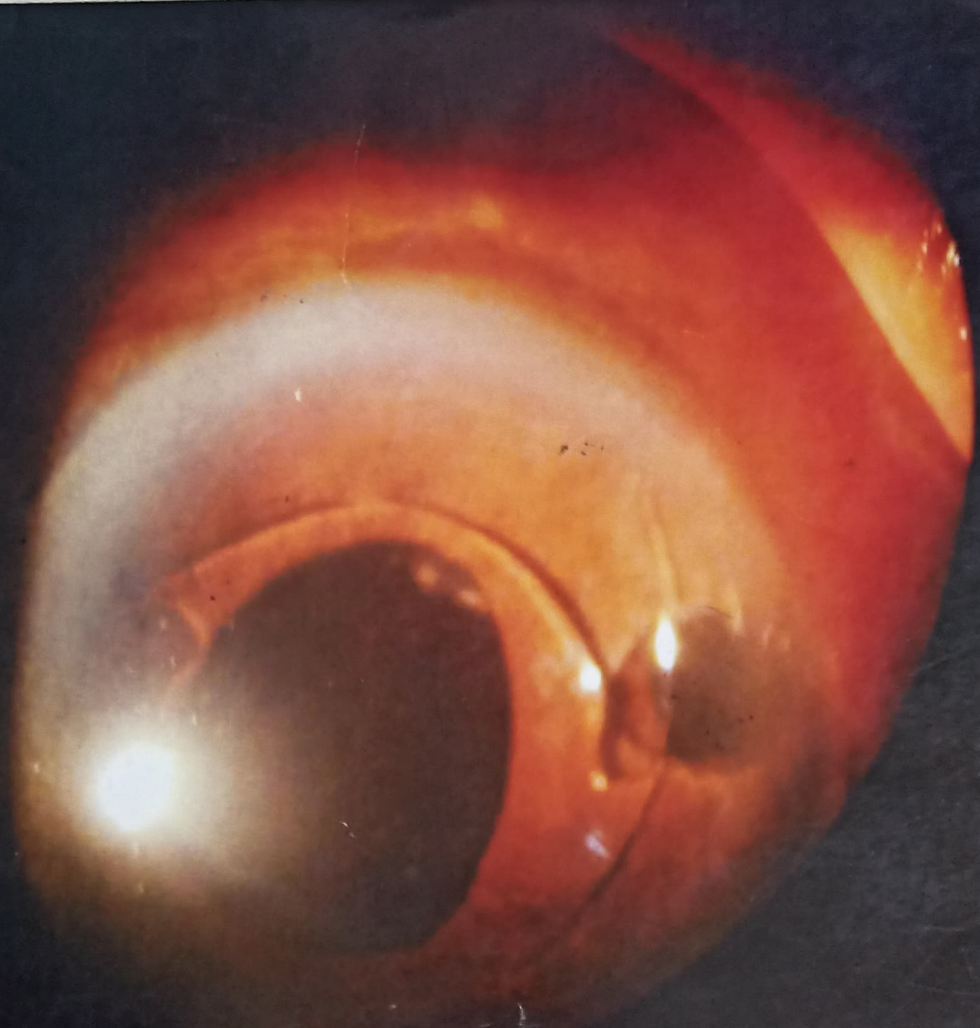

ANTERIOR CHAMBER IOL



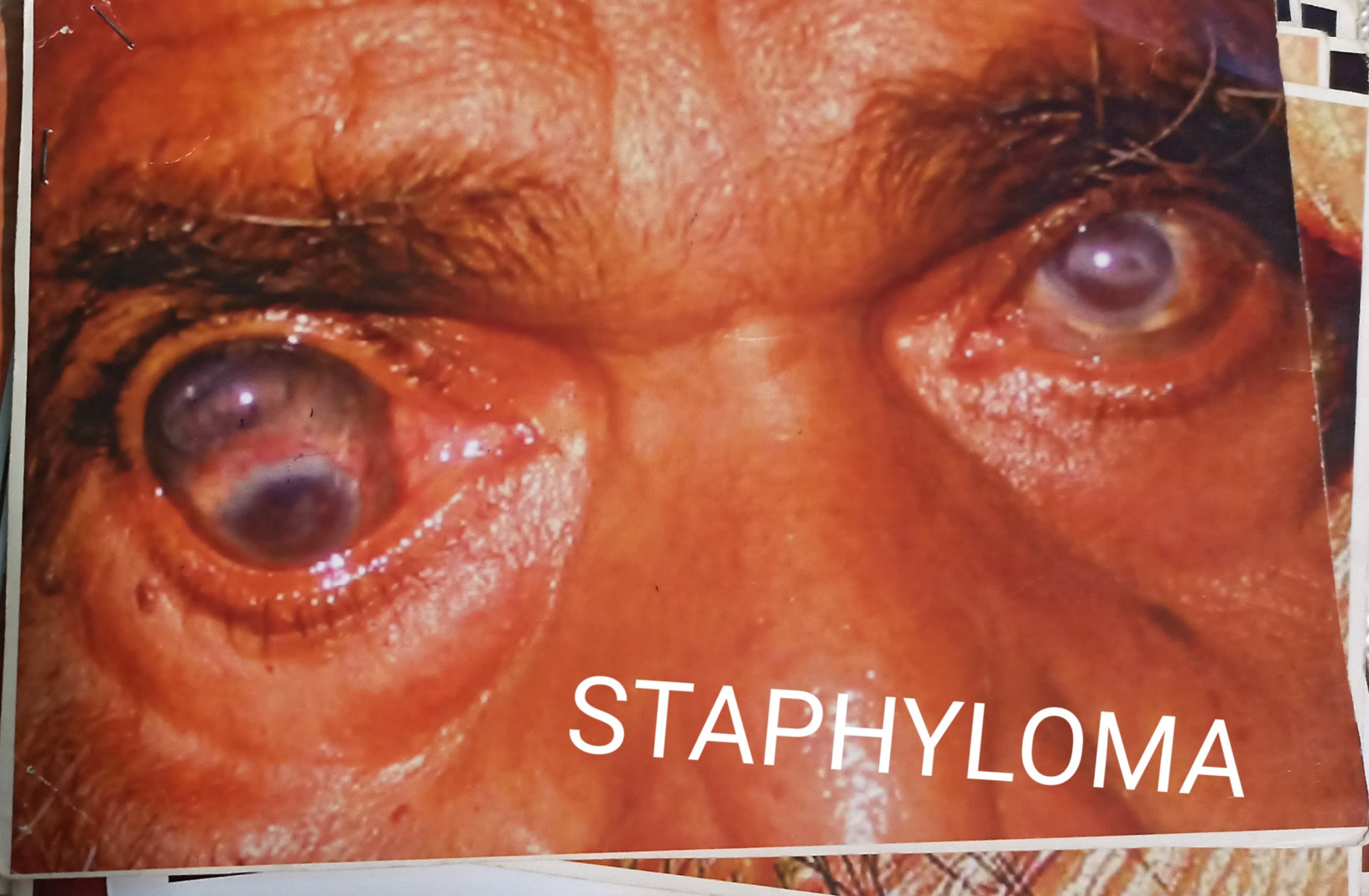

STAPHYLOMA



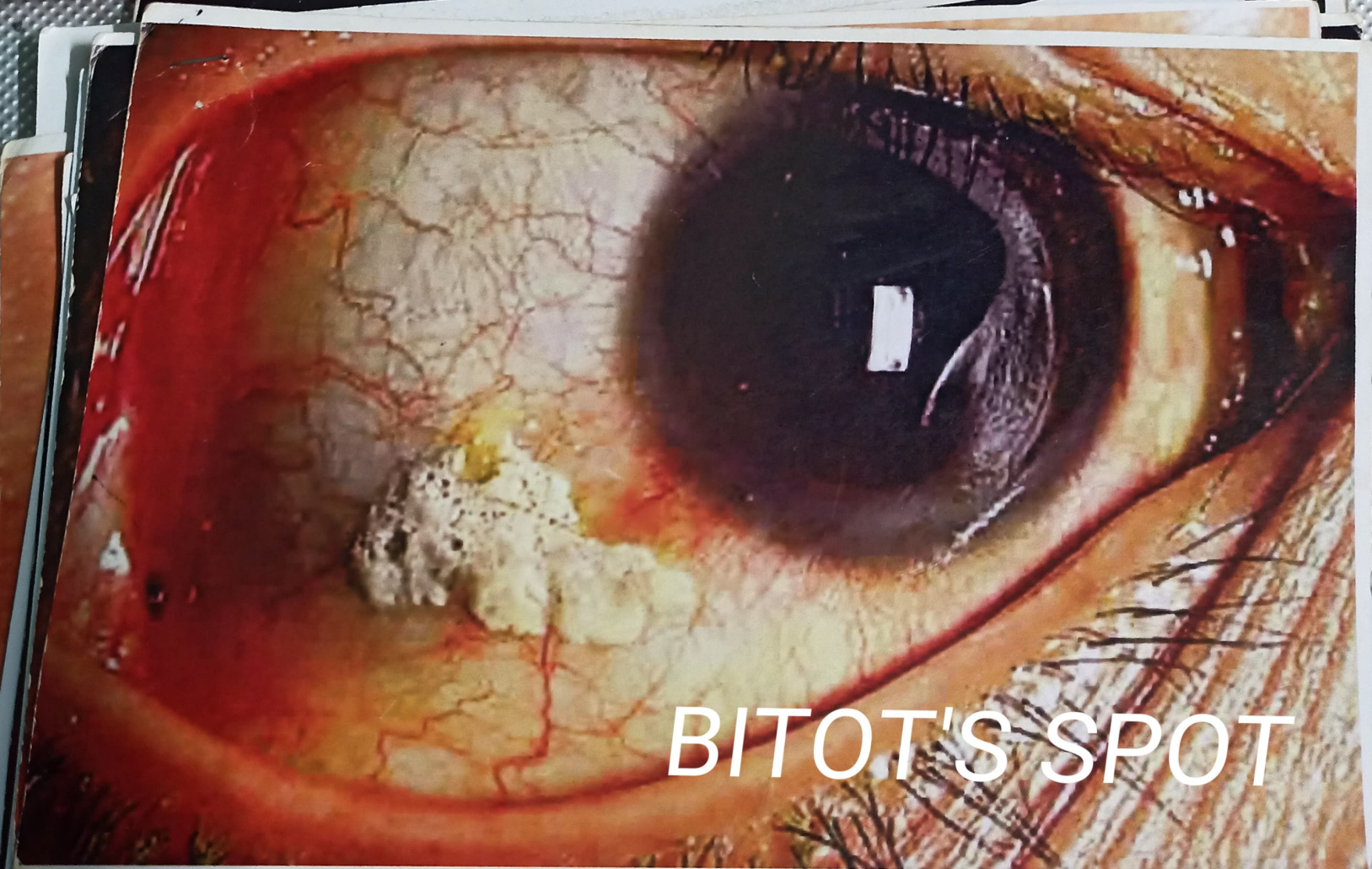

BITOT'S SPOT

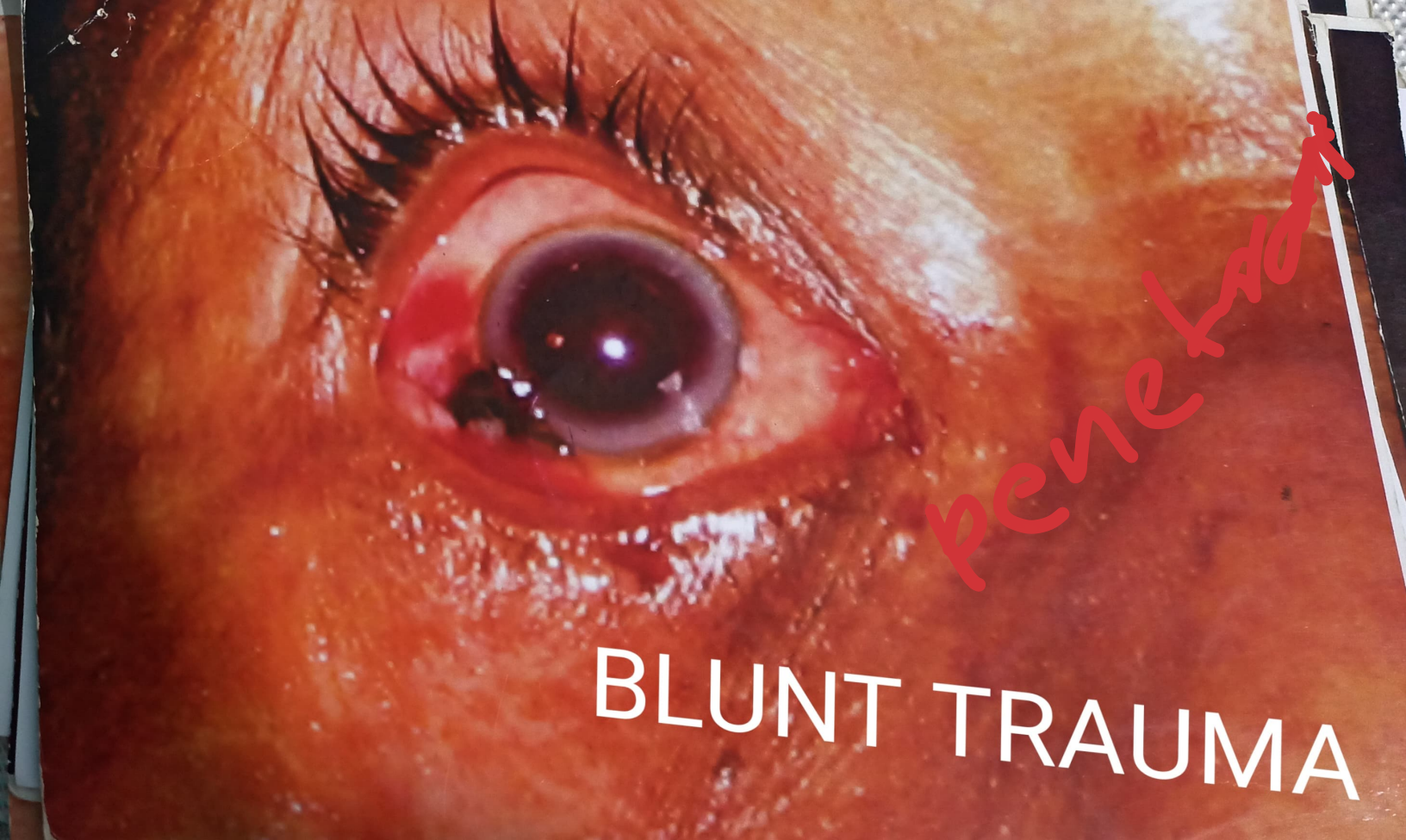

penetrating

BLUNT TRAUMA



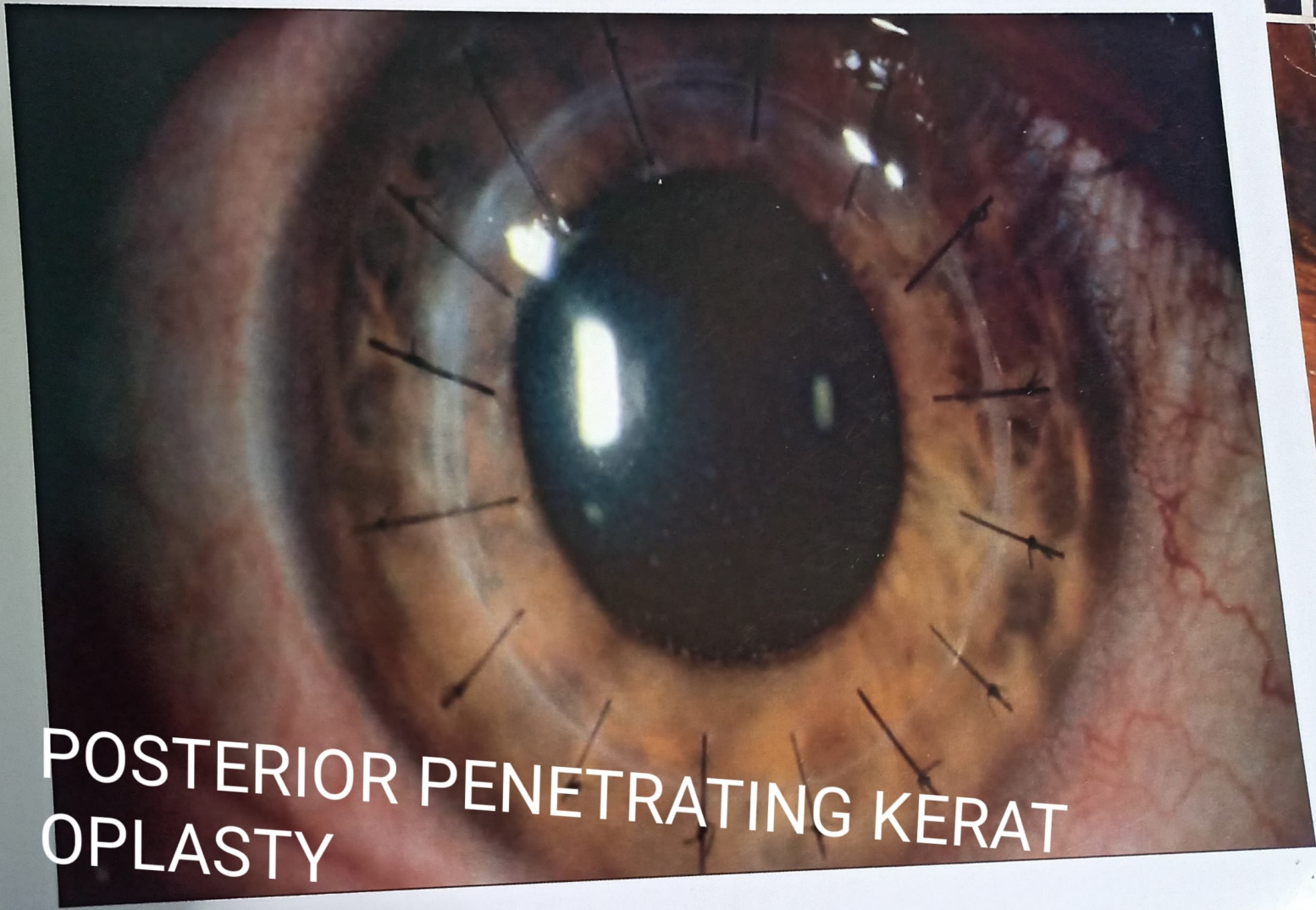

POSTERIOR PENETRATING KERATOPLASTY



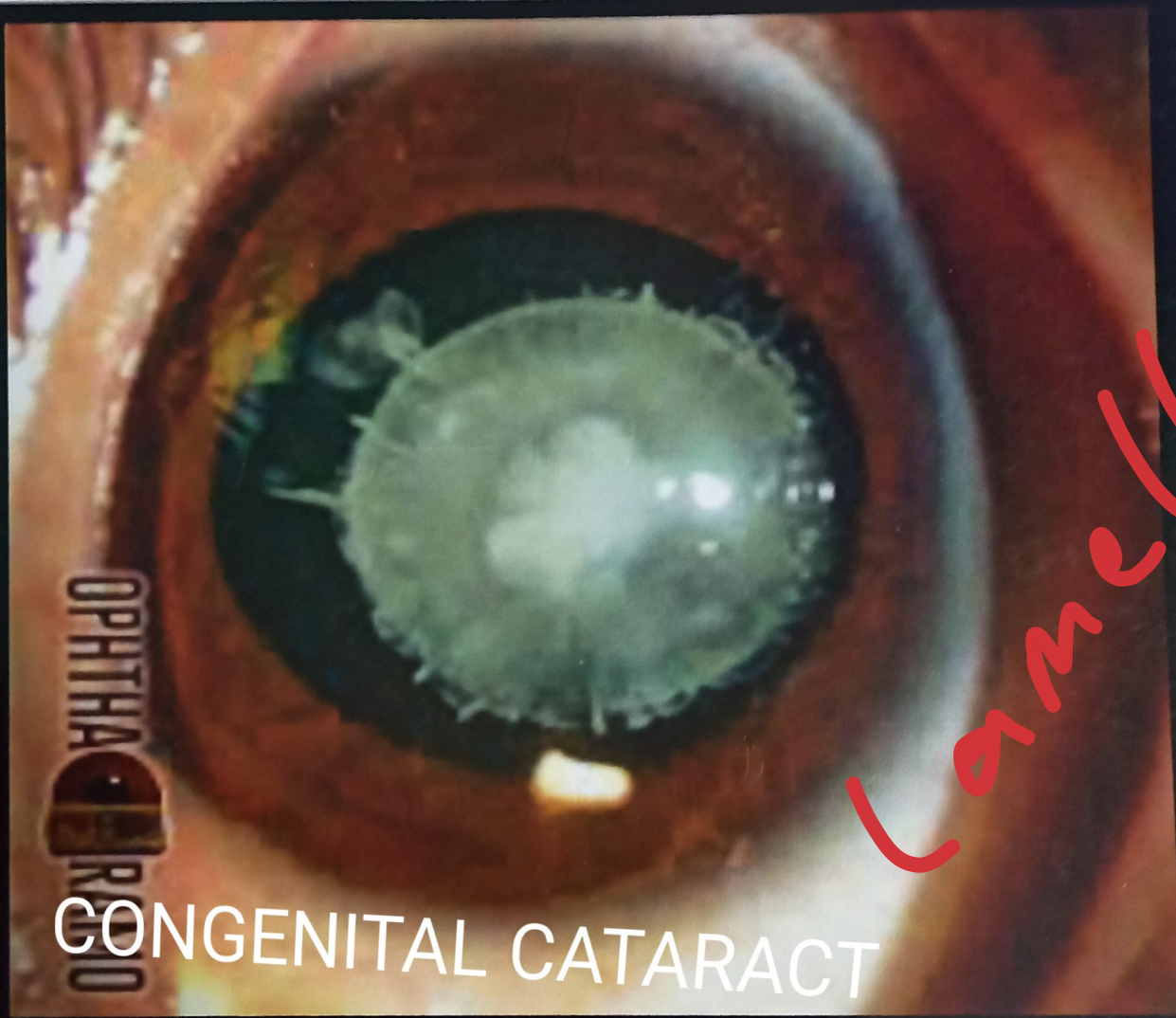

OPHTHA
•
RADIO

CONGENITAL CATARACT

15/12/2016

Blunt +

PERIORBITAL ECHYMOSIS

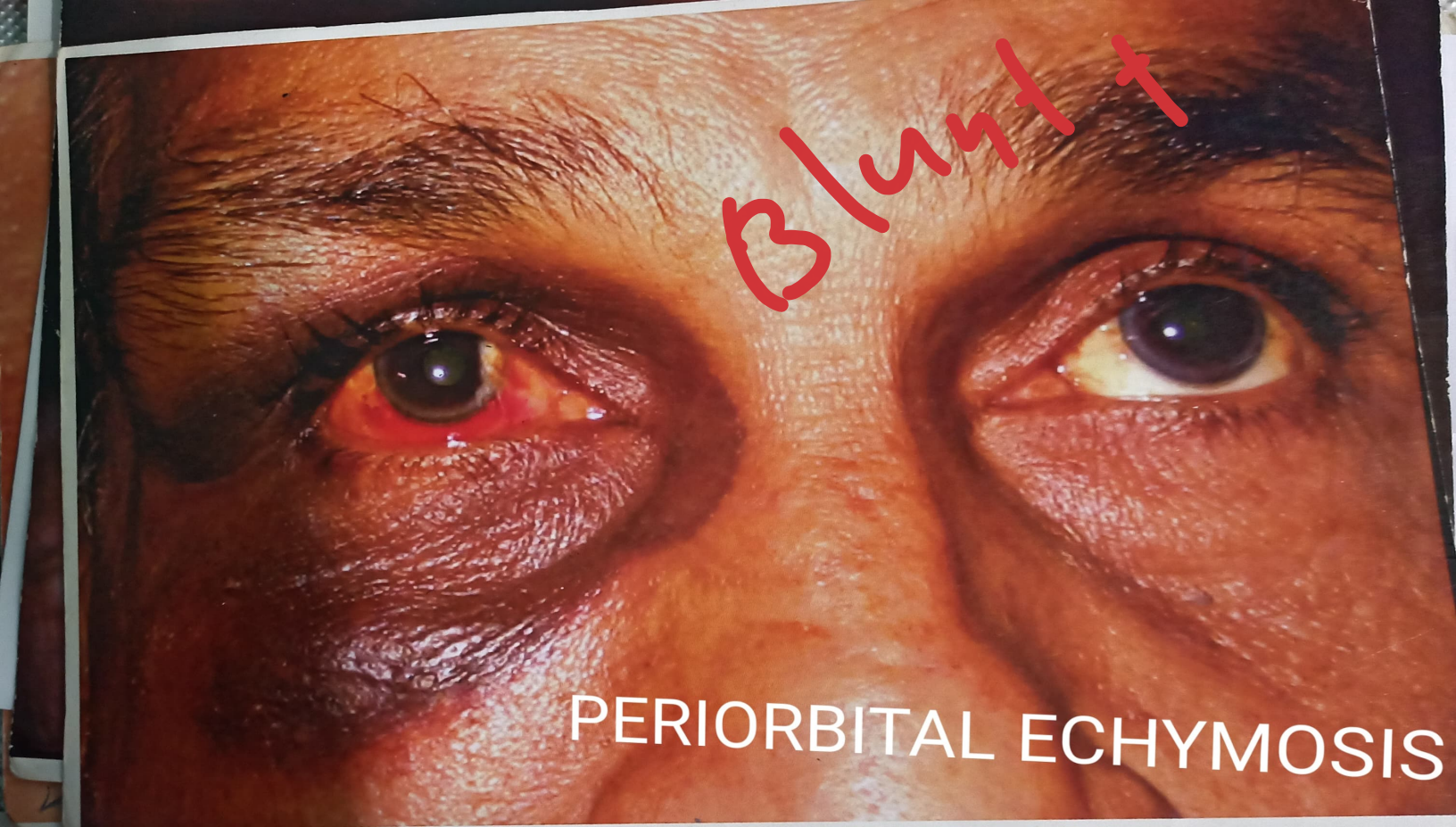

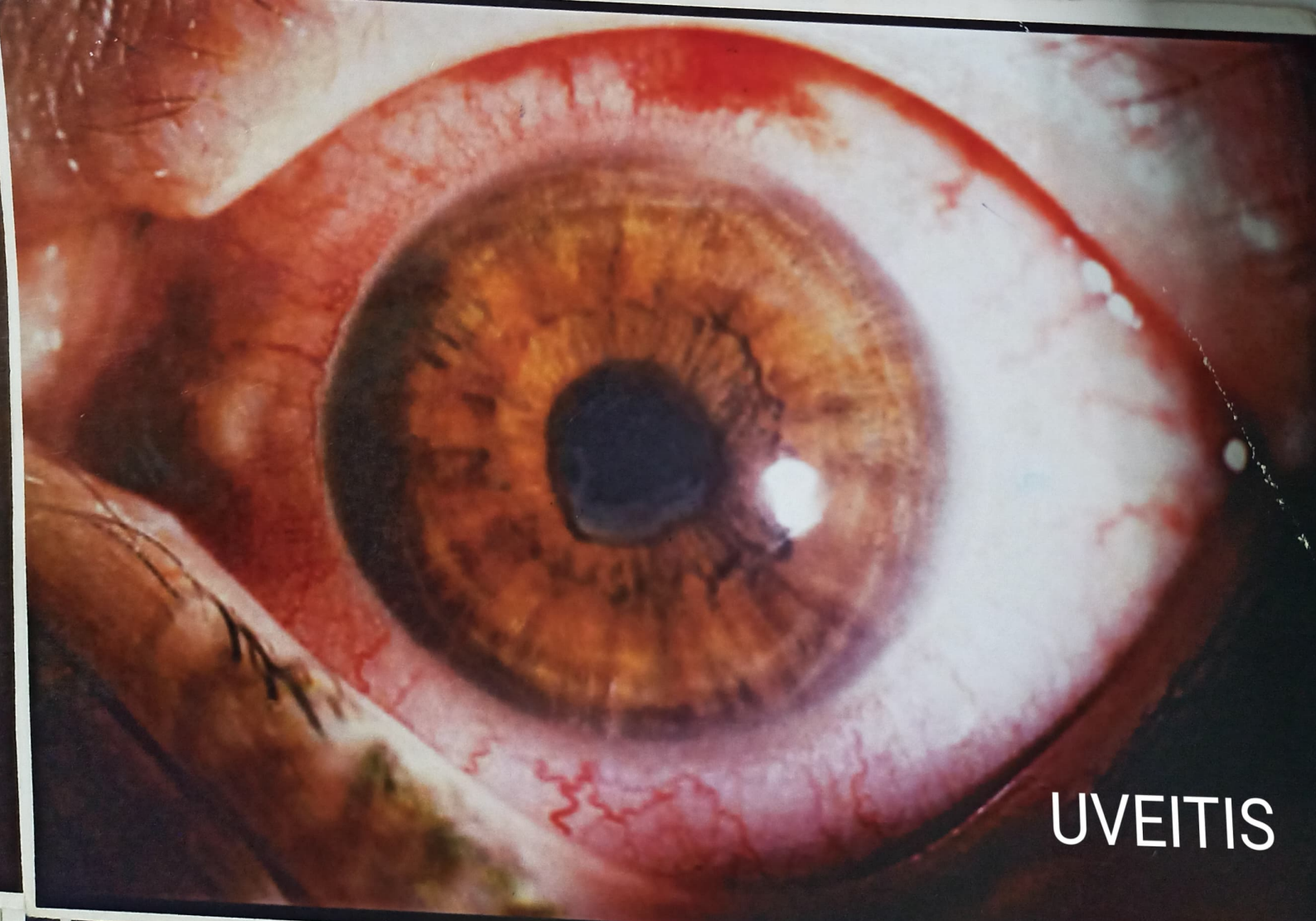

UVEITIS



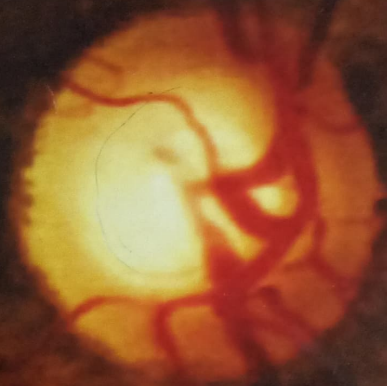

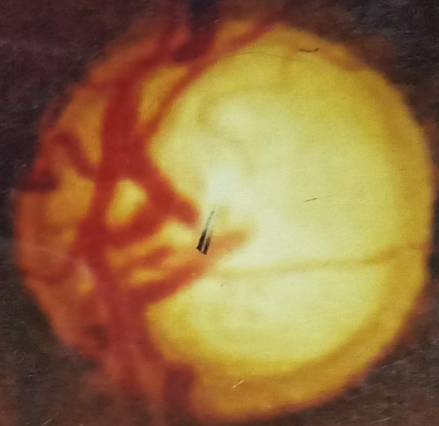

GLAUCOMA



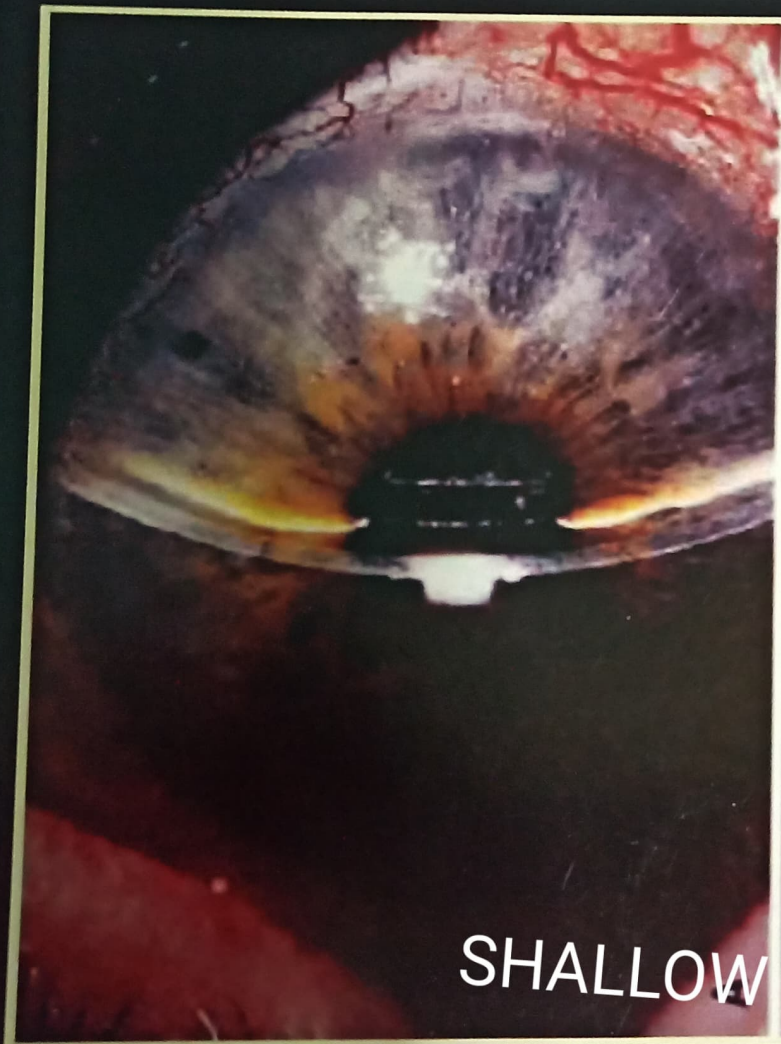

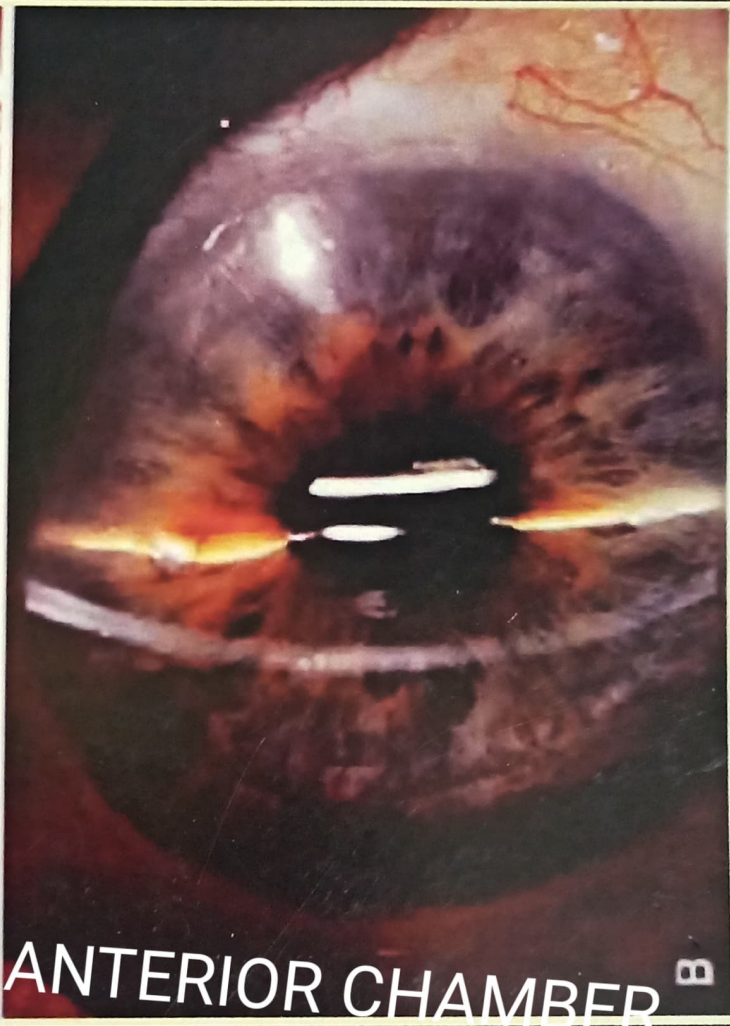

SHALLOW ANTERIOR CHAMBER ^B



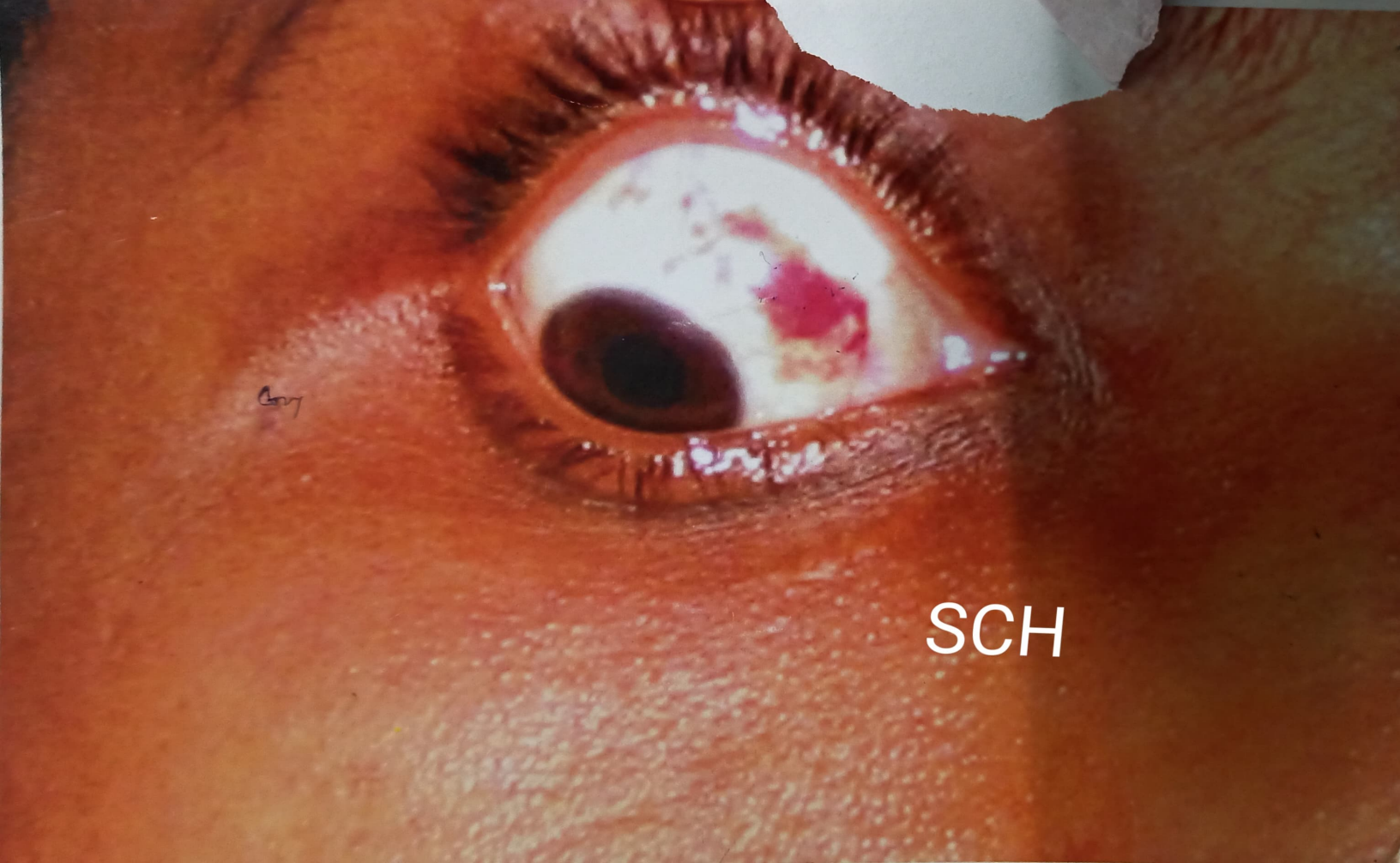

SCH

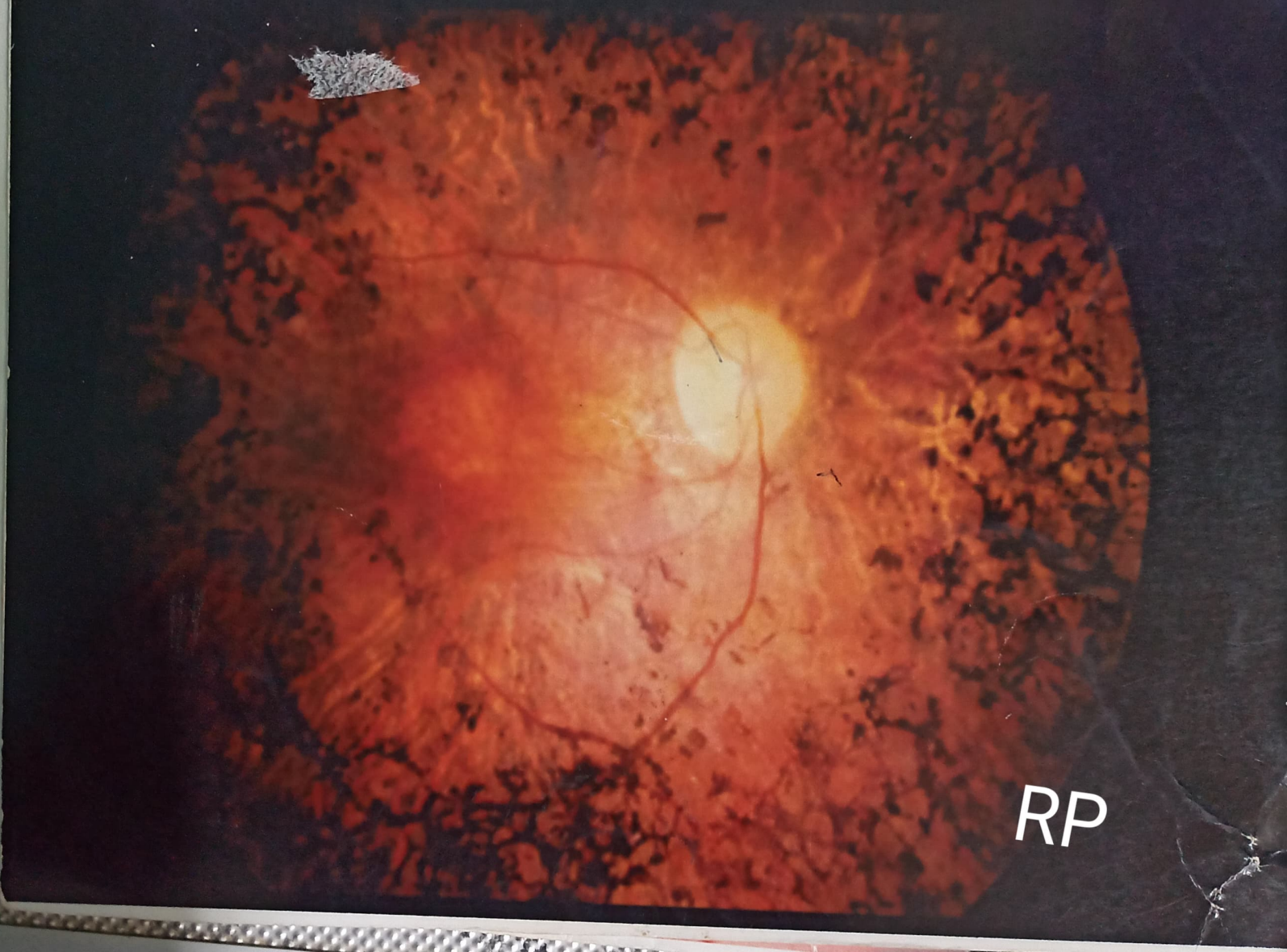

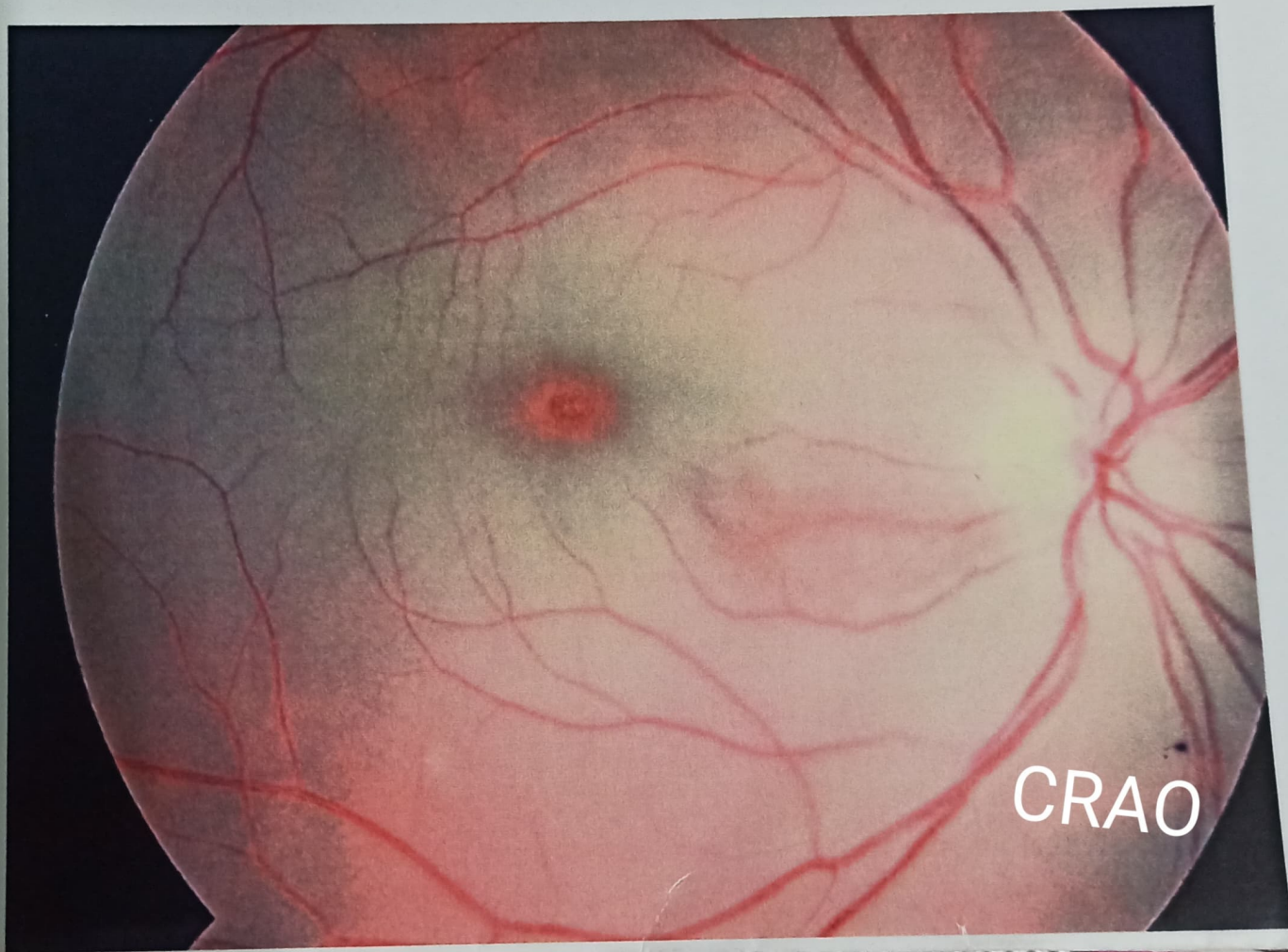

CRAO

L/K/C

GAINT PAPILLAE





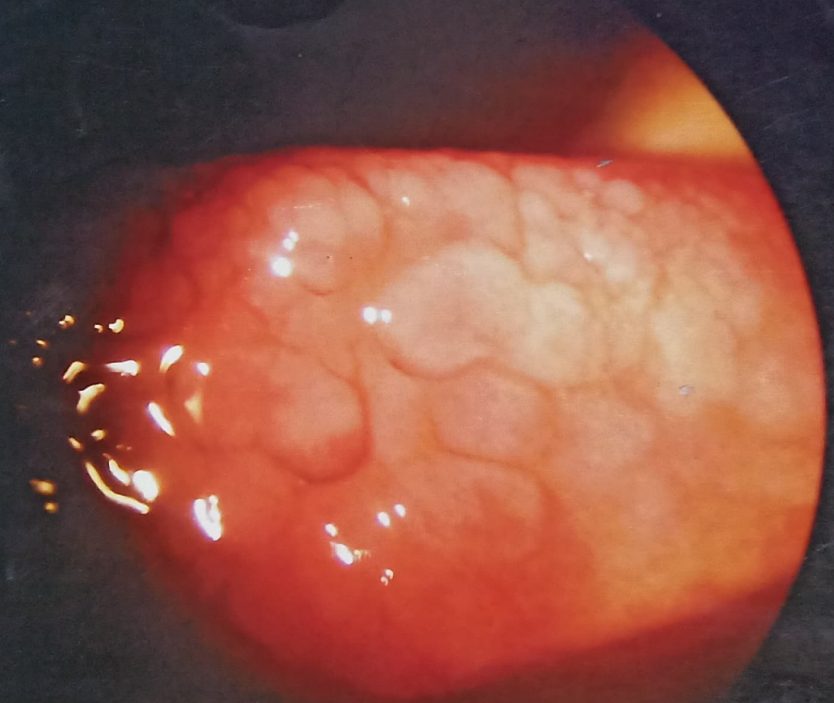

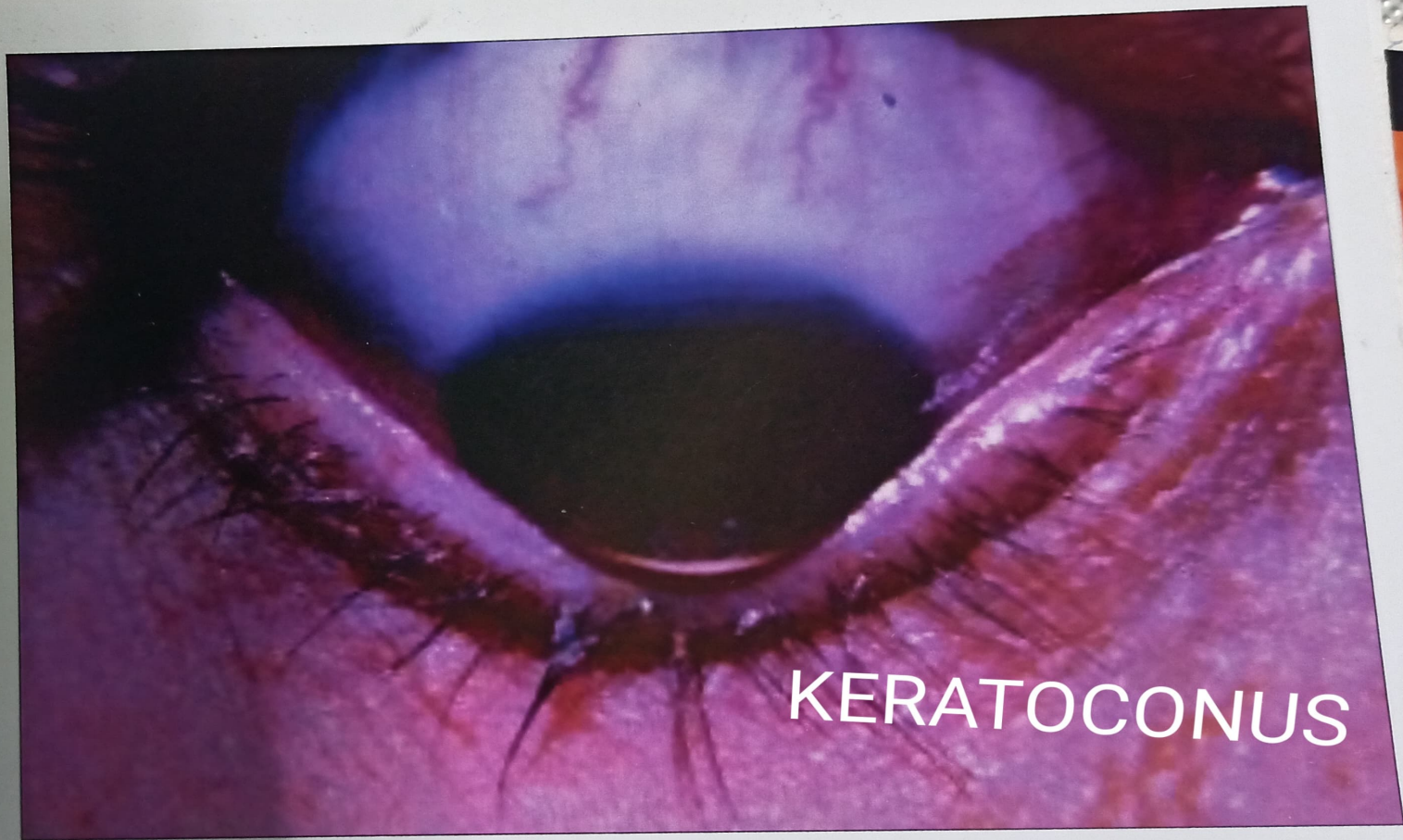

KERATOCONUS

Anterior uveitis



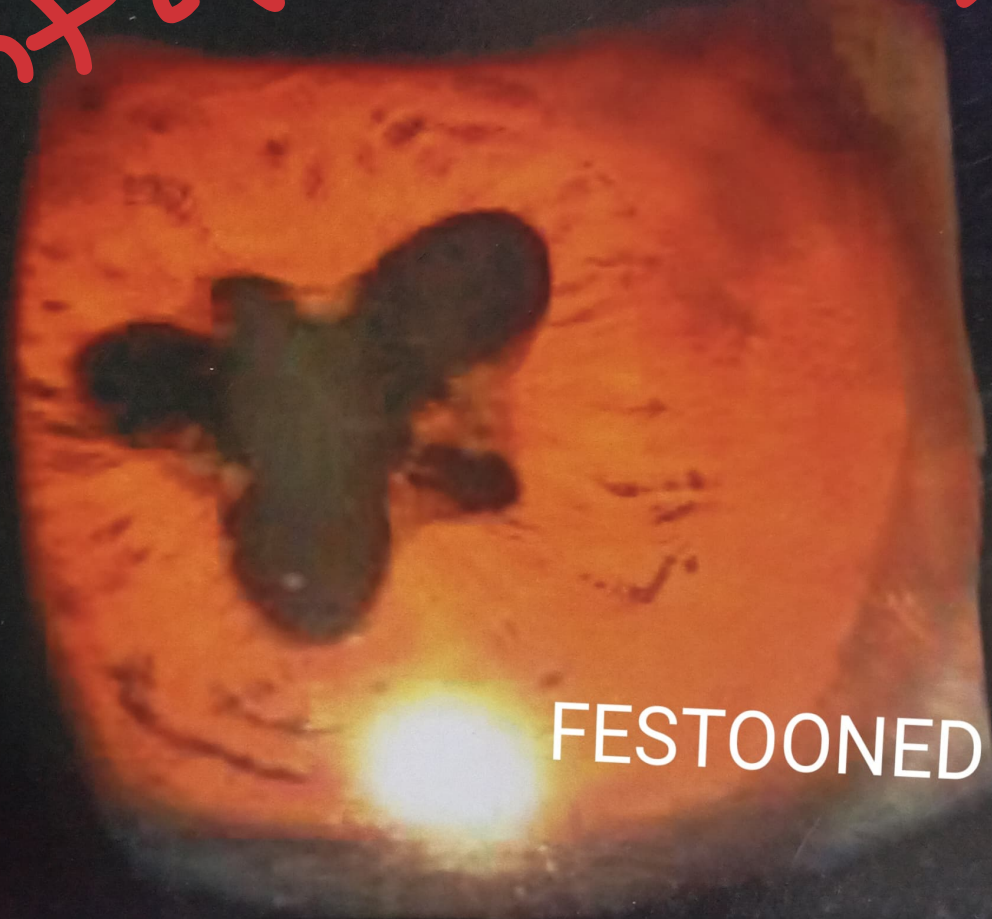

FESTOONED PUPIL

GOLDMANN APPLANATION TONOMETER





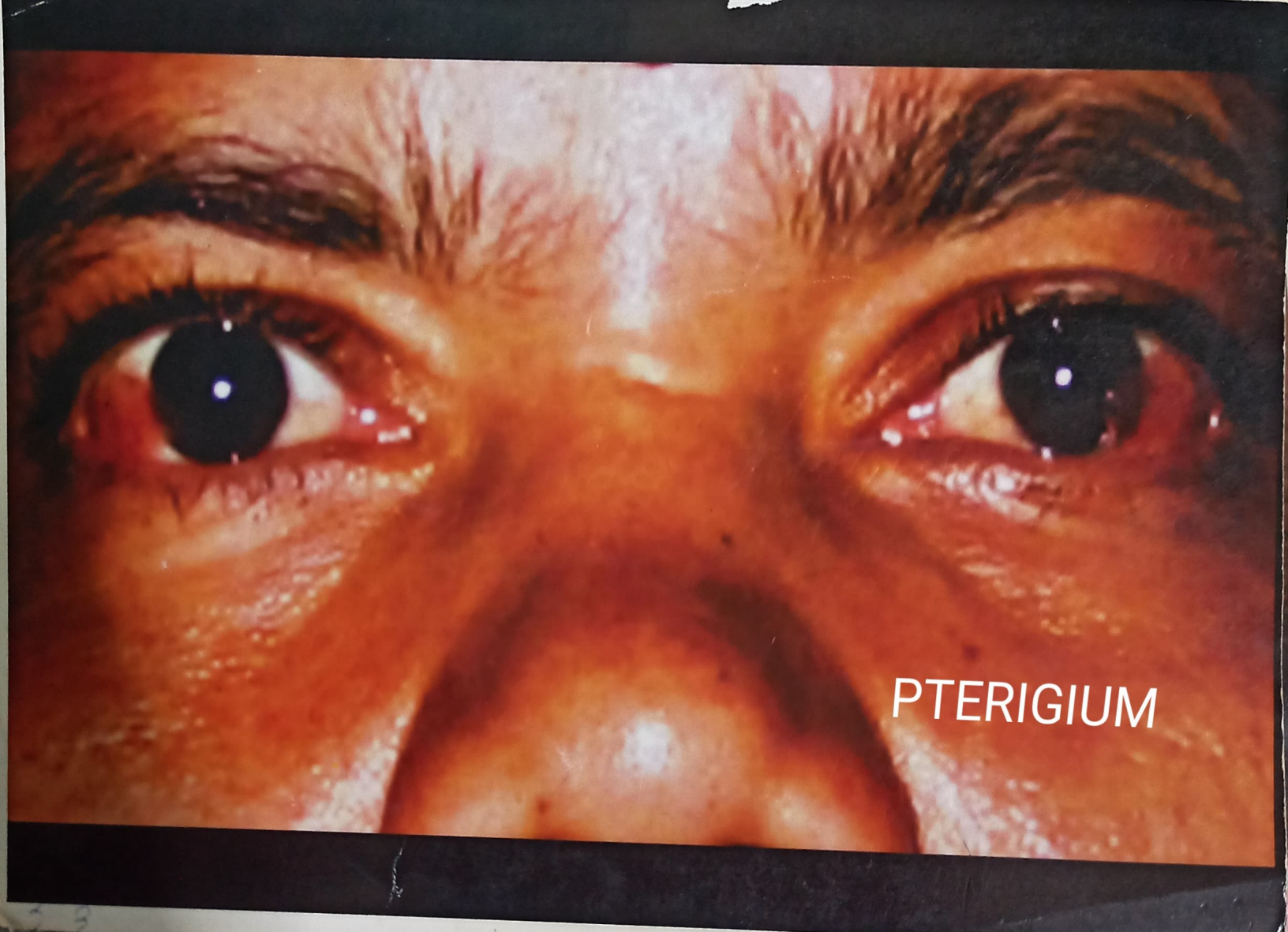

PTERIGIUM



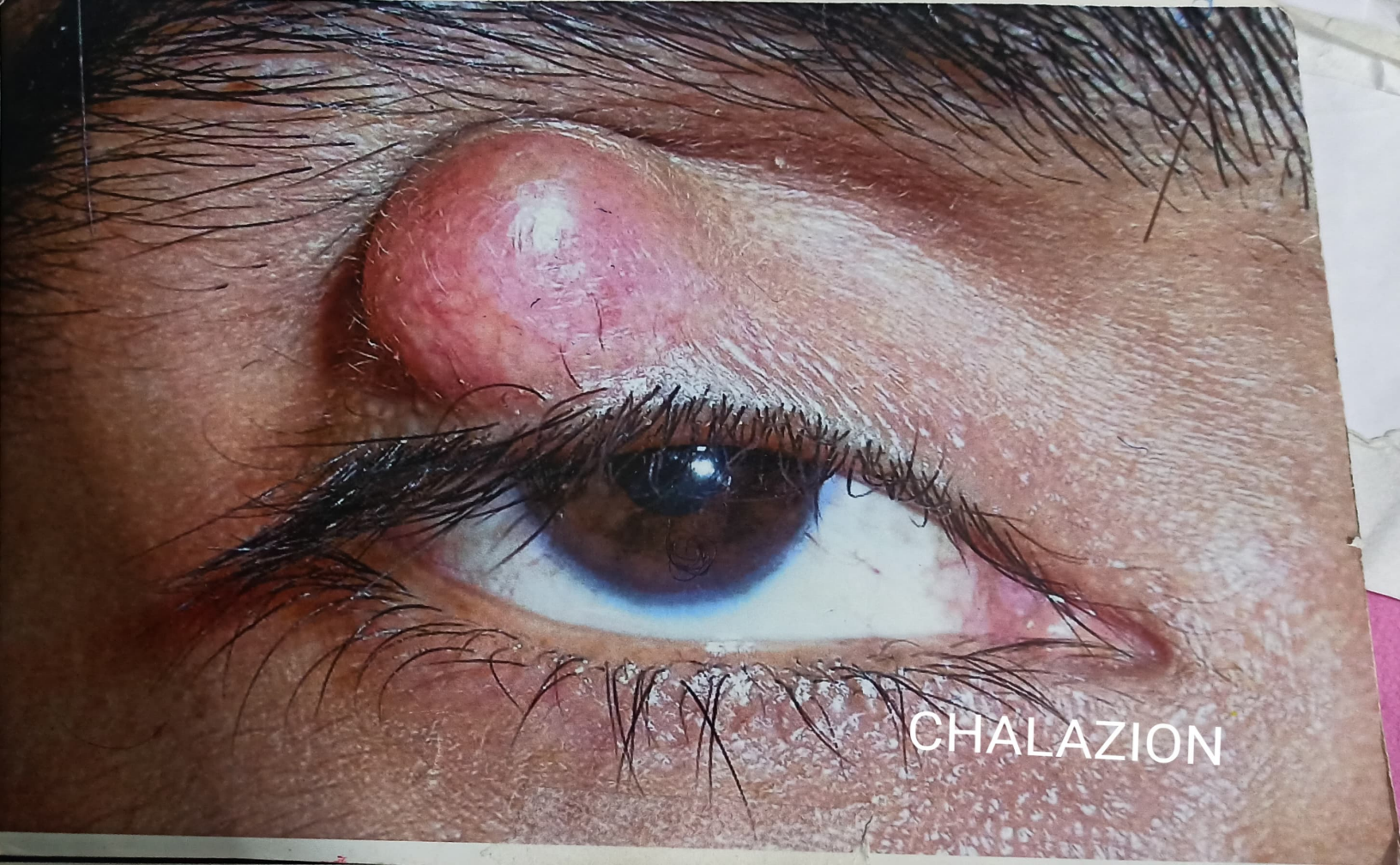

CHALAZION