

X-RAYS

(RADIOLOGY)

Plane Radiographs

A. UPPER LIMB

SHOULDER: AP VIEW



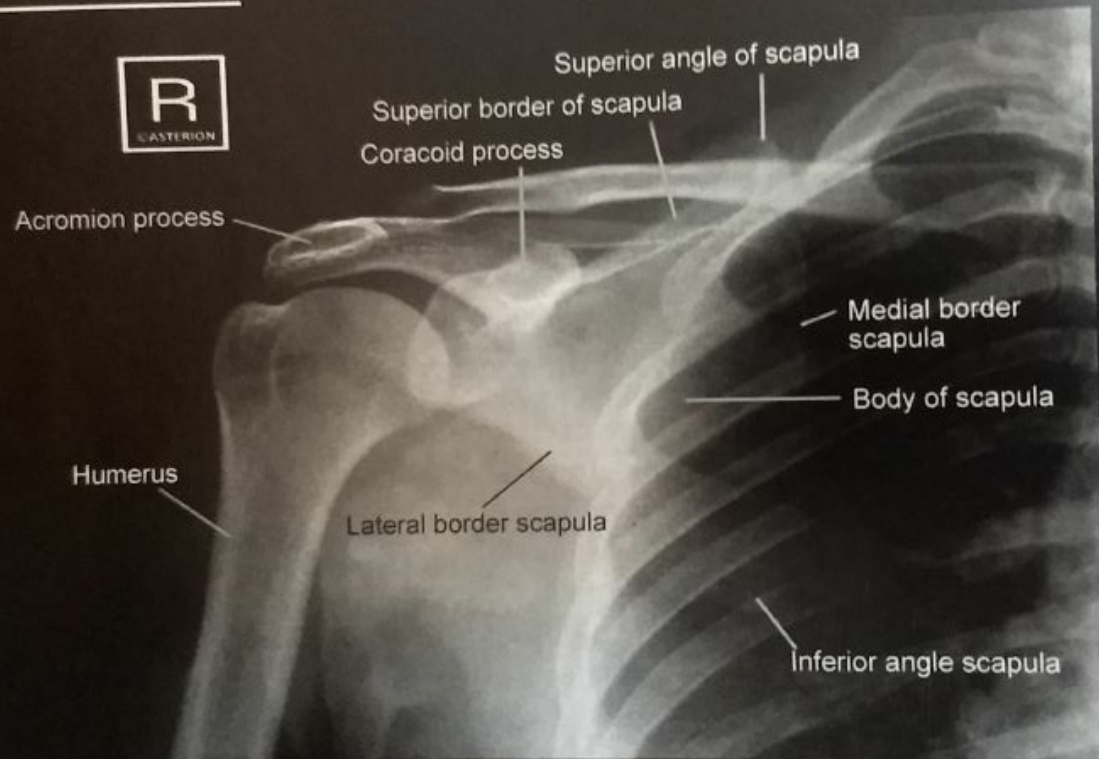

ARM: AP VIEW

ELBOW

WRIST AND HAND : AP VIEW



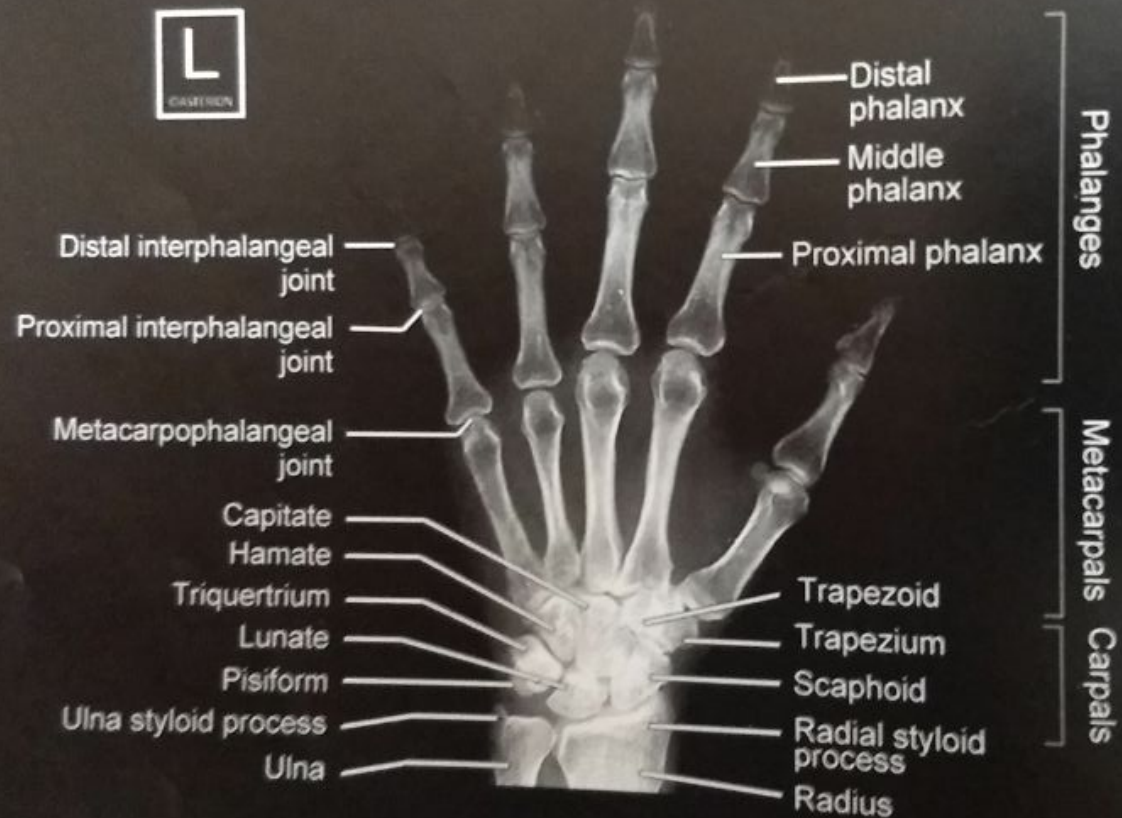

ANKLE : AP VIEW



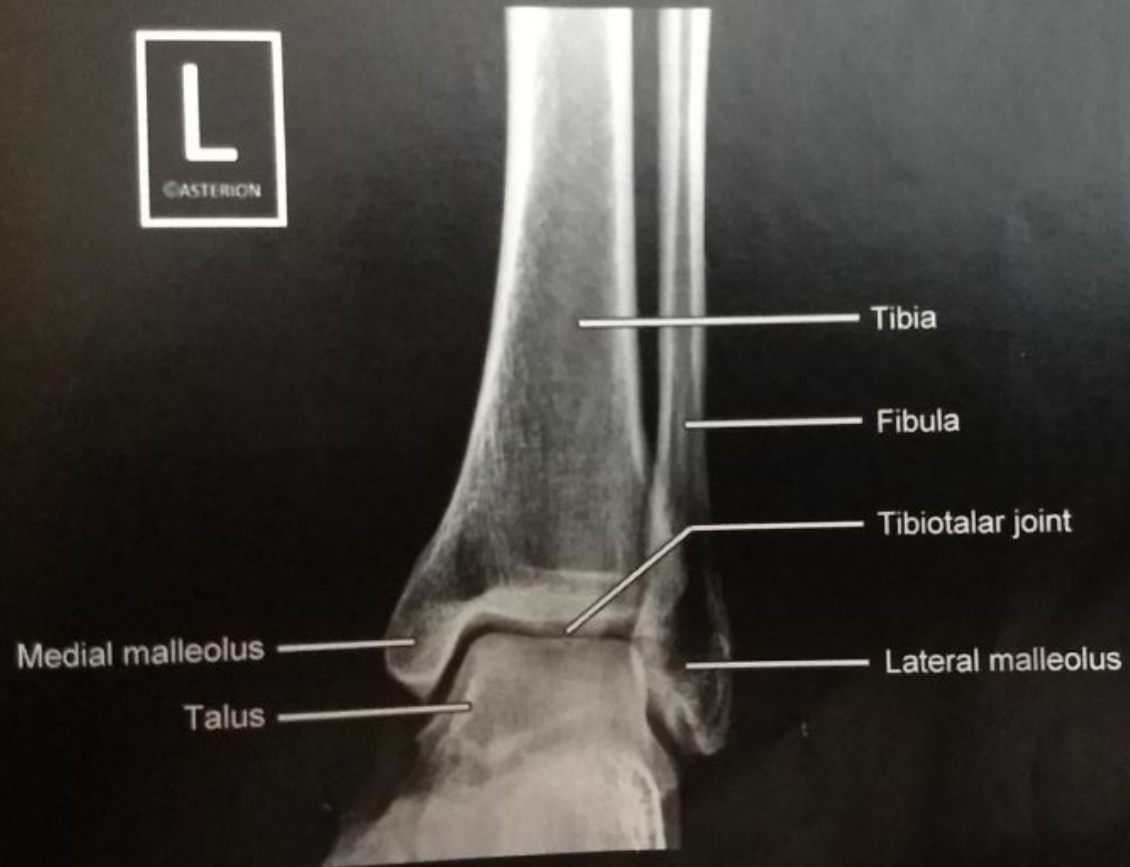

FOREARM : AP VIEW

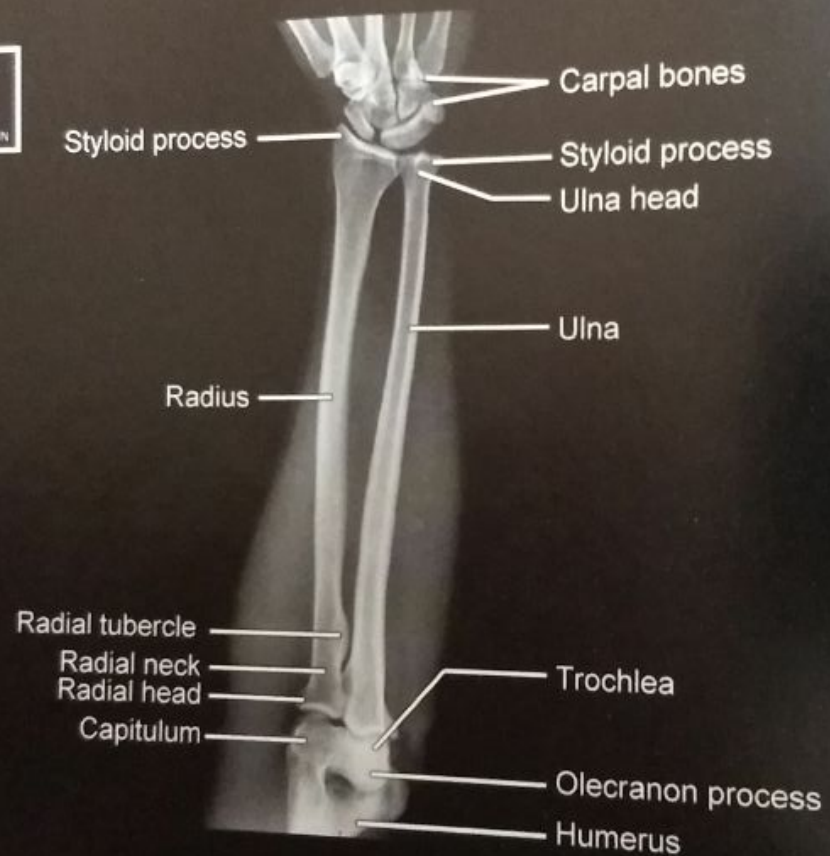

WRIST AND HAND : AP VIEW

CHEST

he

KNEE : LATERAL VIEW



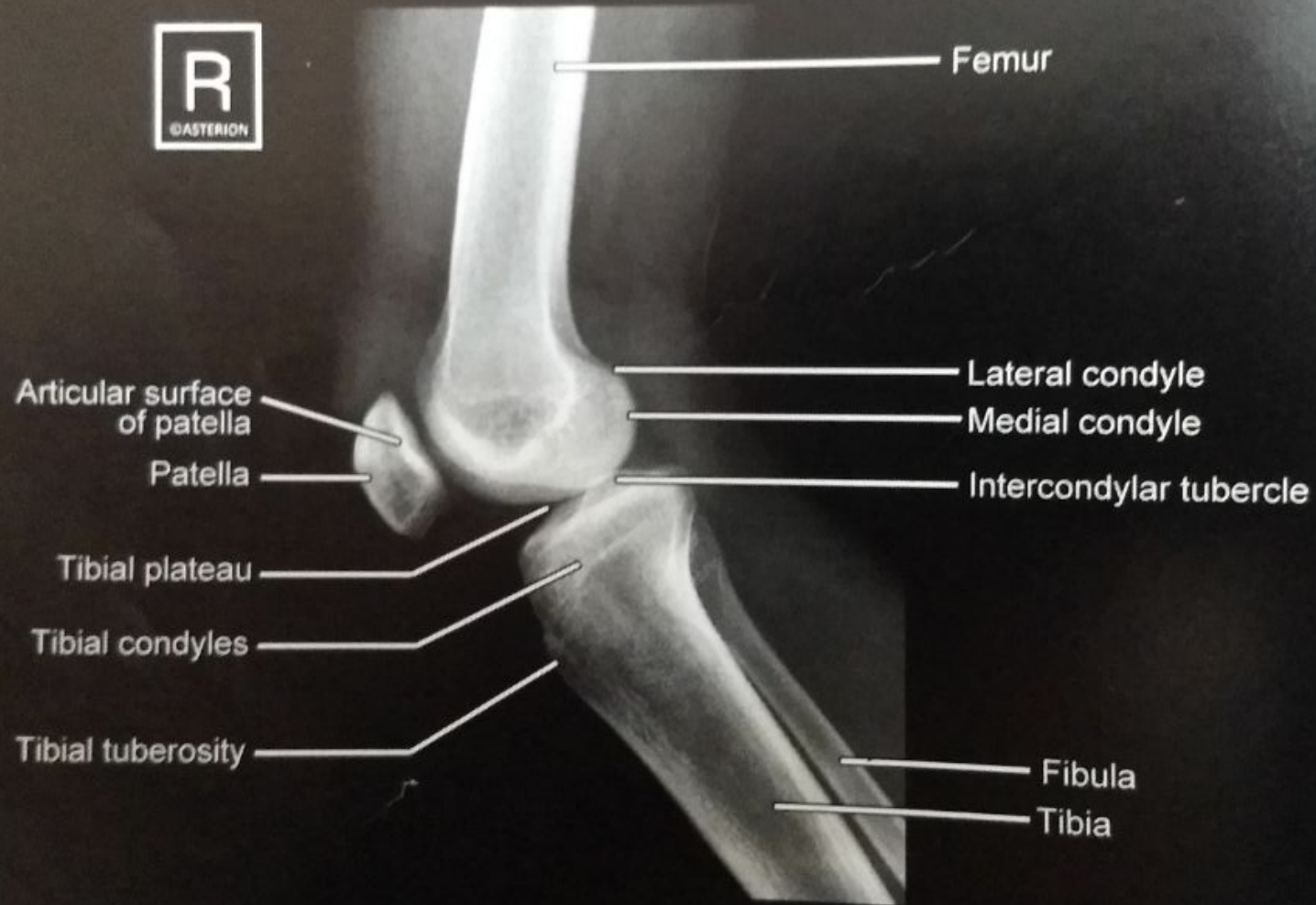

THIGH : AP VIEW



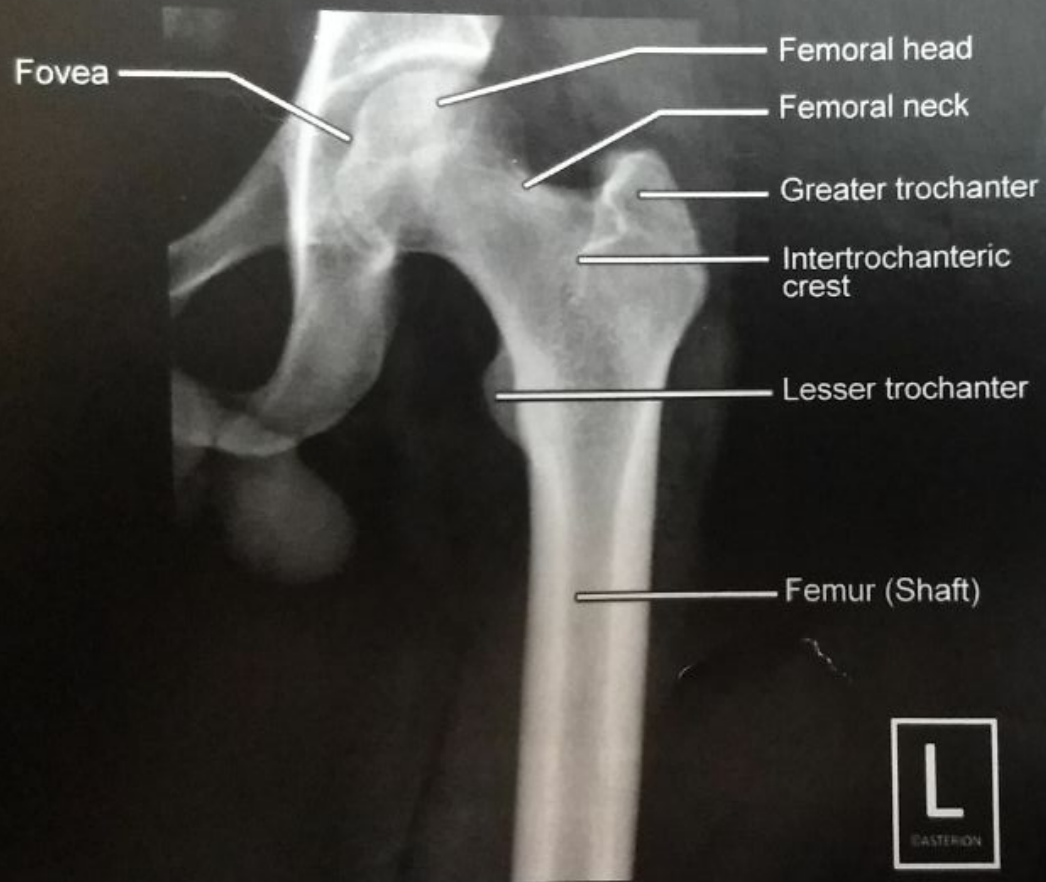

KNEE : AP VIEW



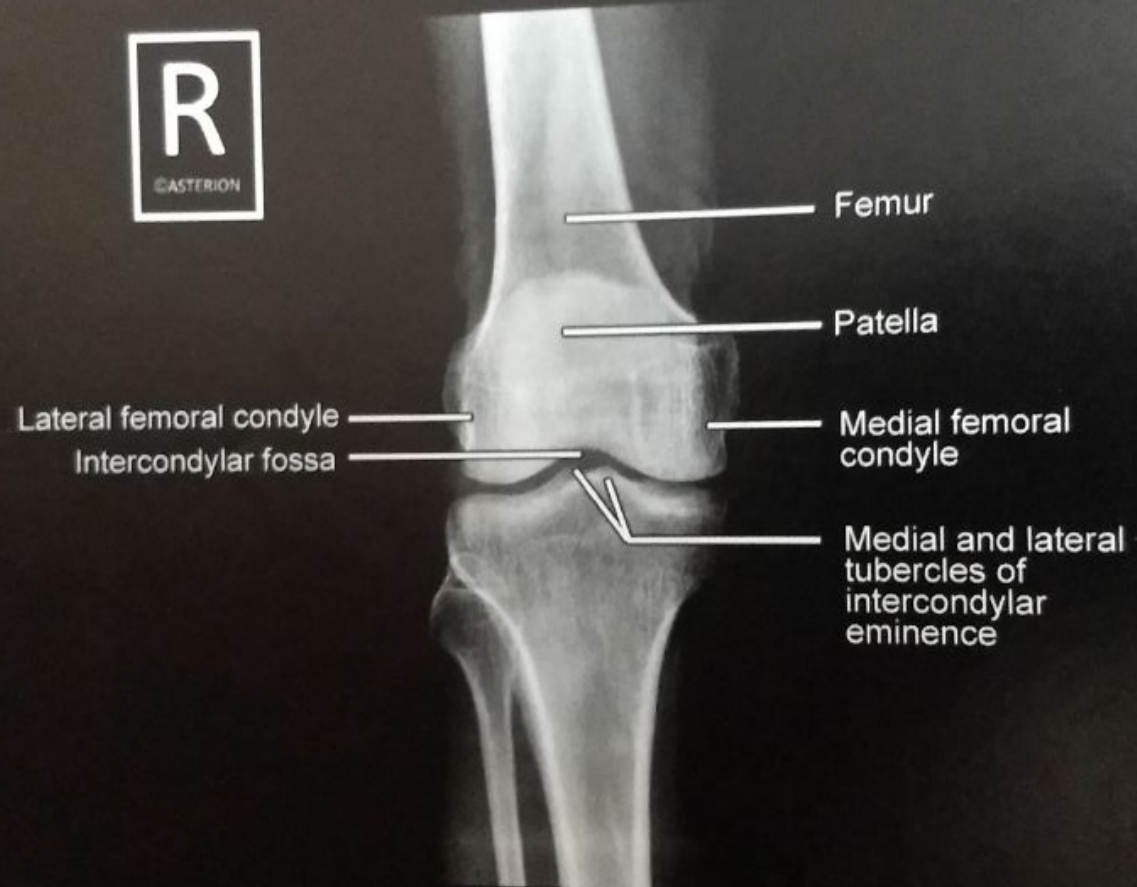

KNEE : LATERAL VIEW

FOOT : LATERAL VIEW

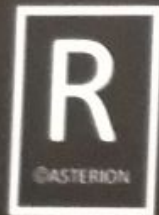

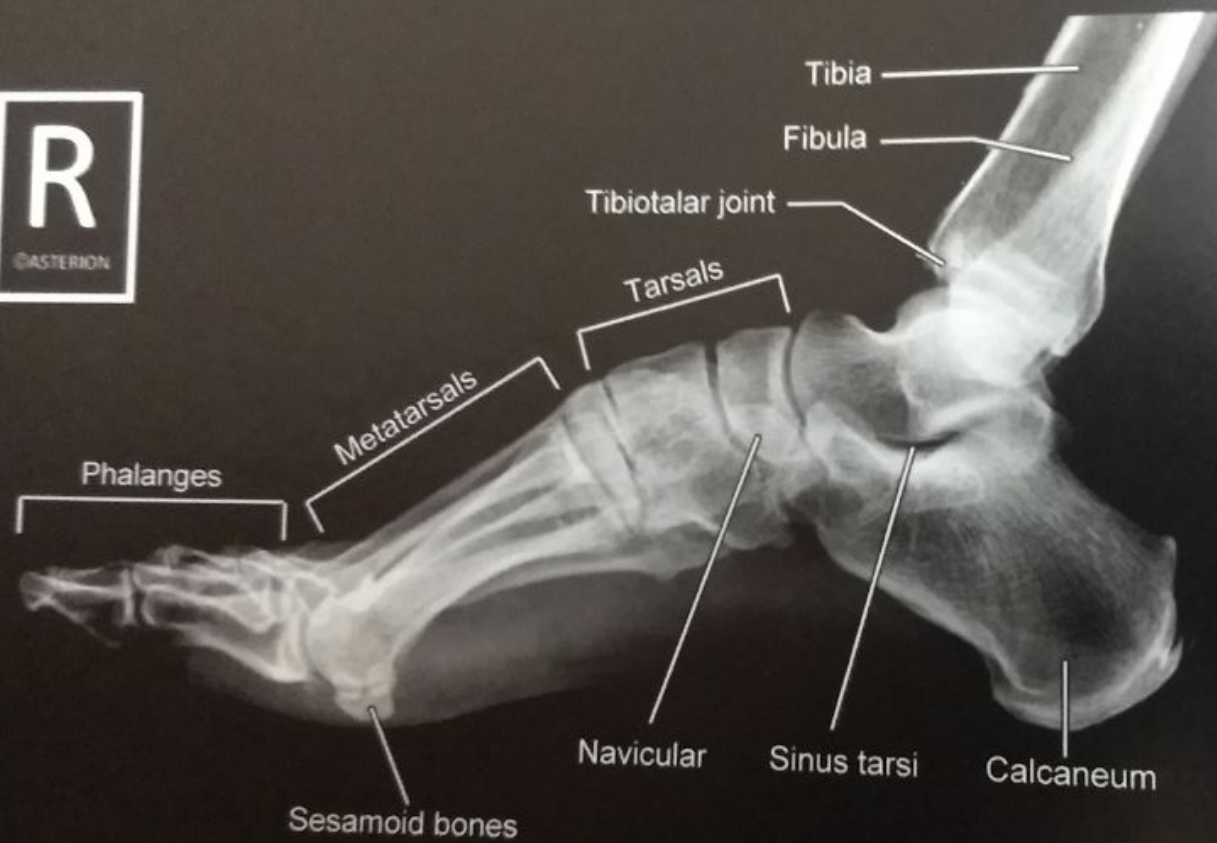

SKULL

FOOT : OBLIQUE VIEW

B. THORAX AND ABDOMEN

CHEST : PA VIEW



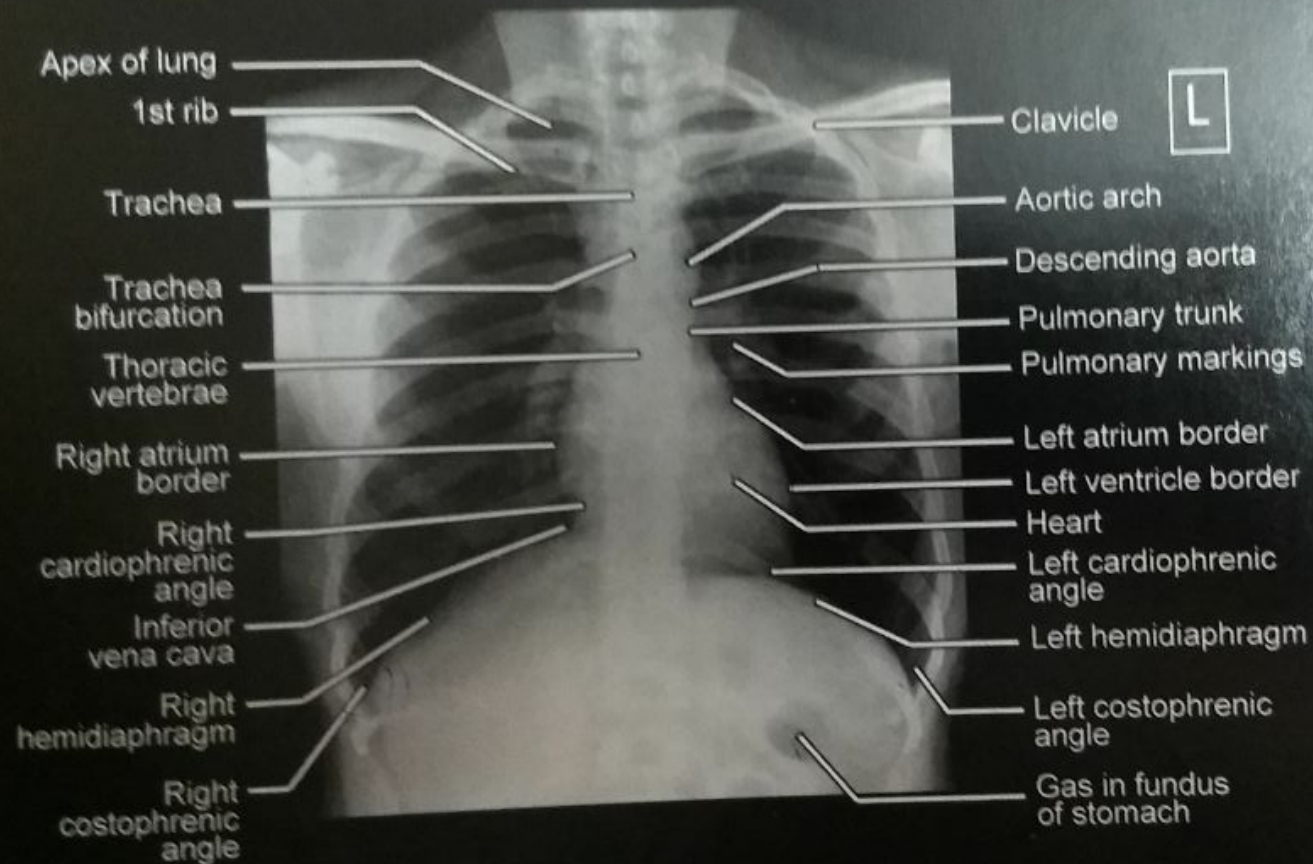

ARM: AP VIEW

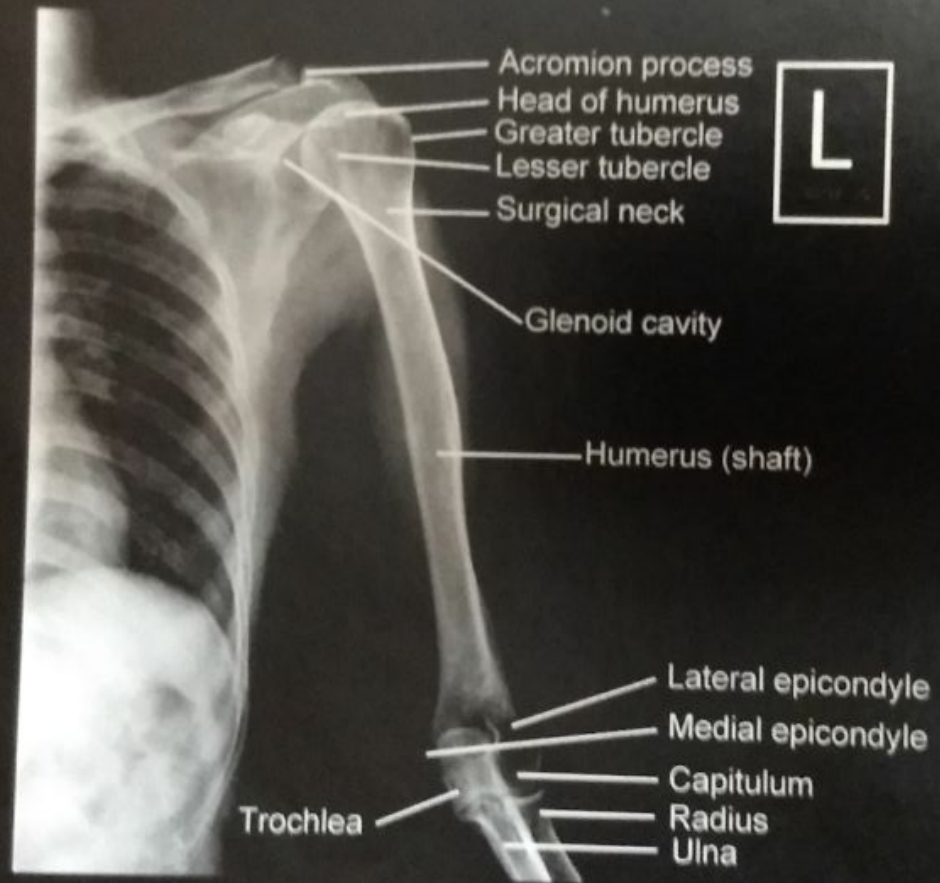

ELBOW: AP VIEW



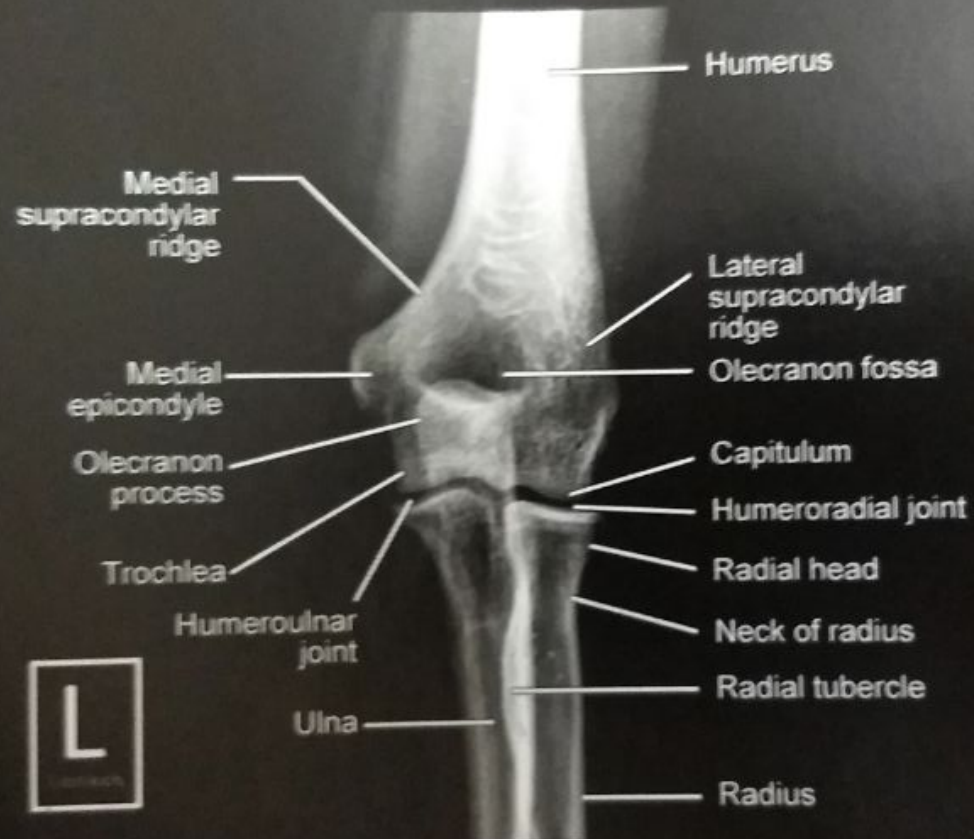

ELBOW: LATERAL VIEW

ELBOW: LATERAL VIEW





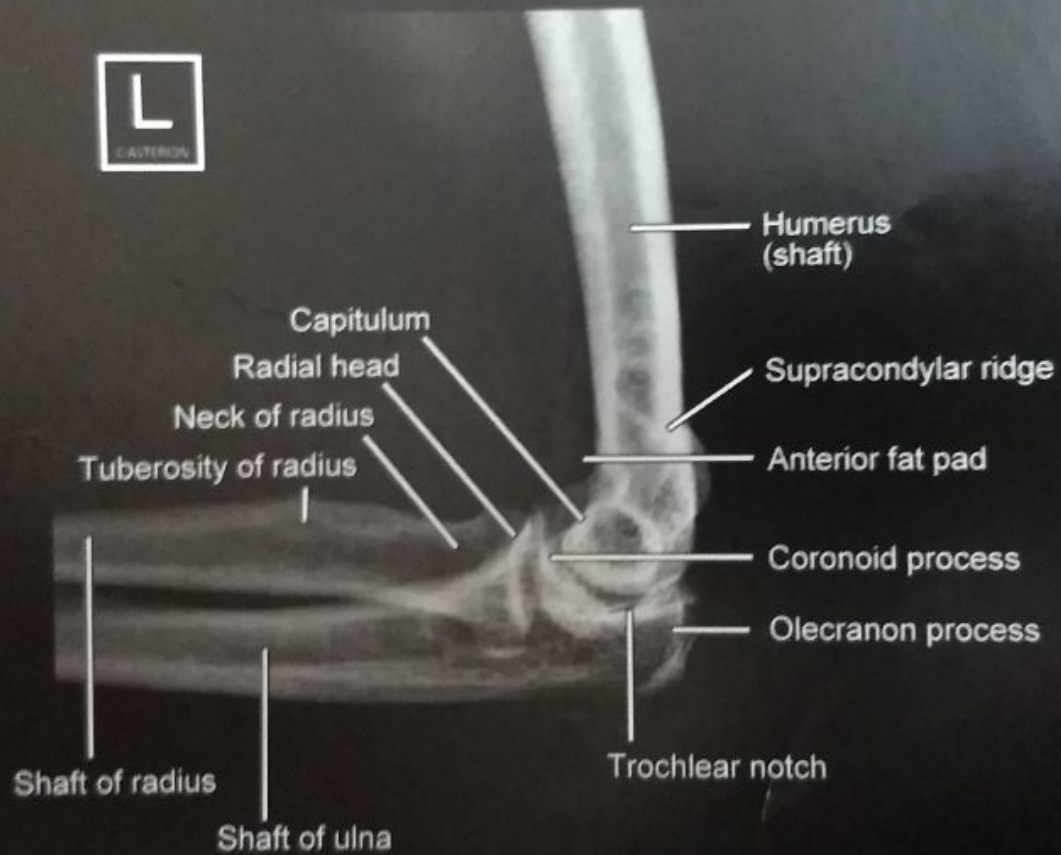

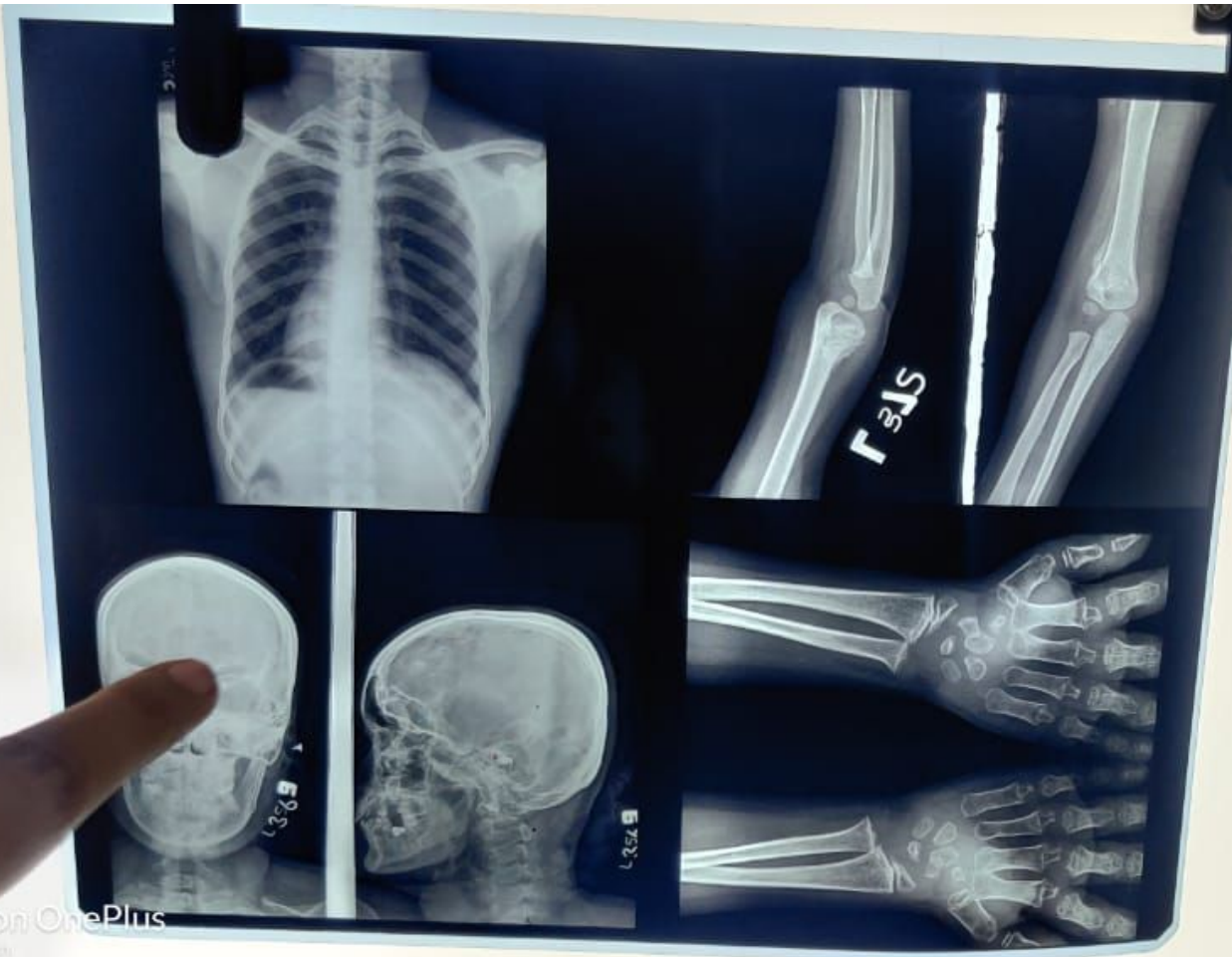

Shot on OnePlus
By Madhujoshi



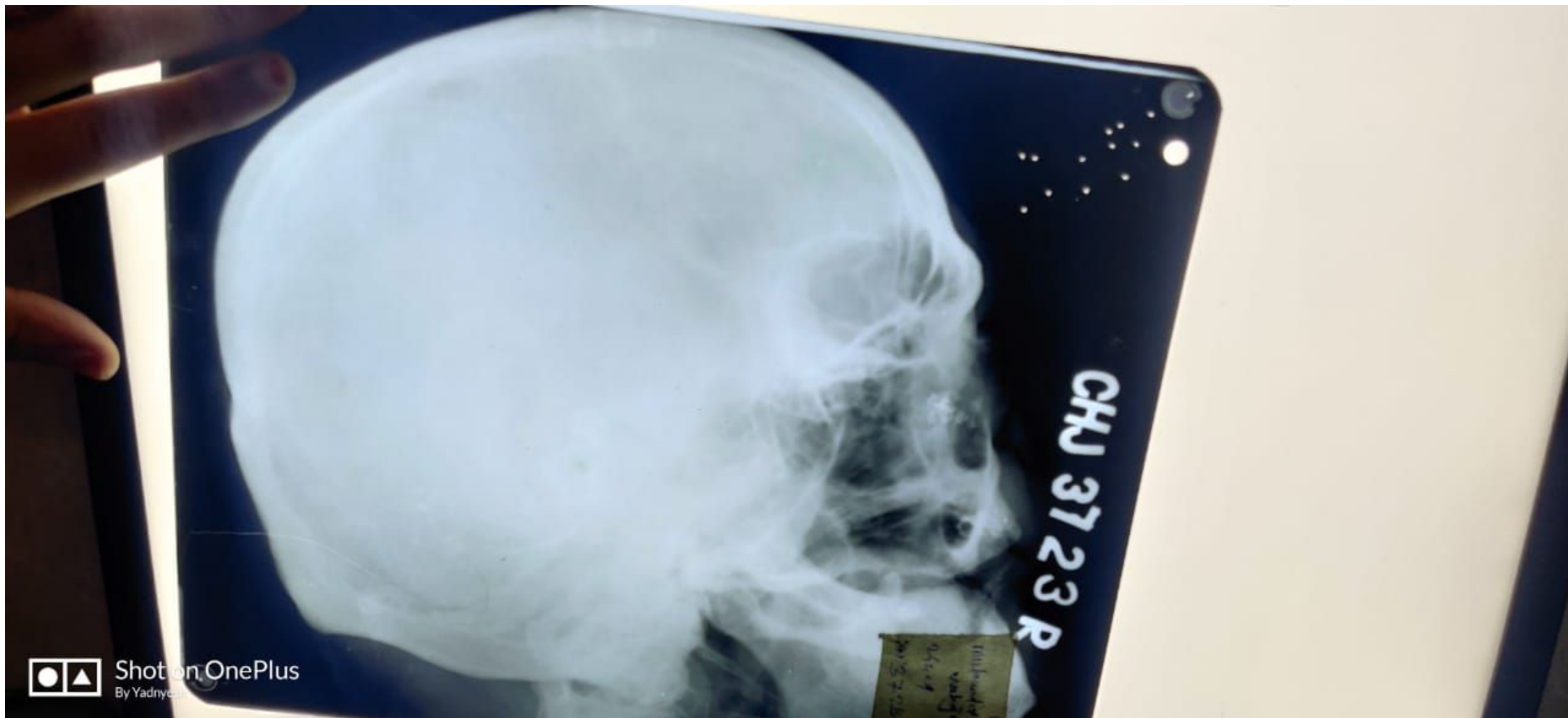

Shot on OnePlus
By Yadrin



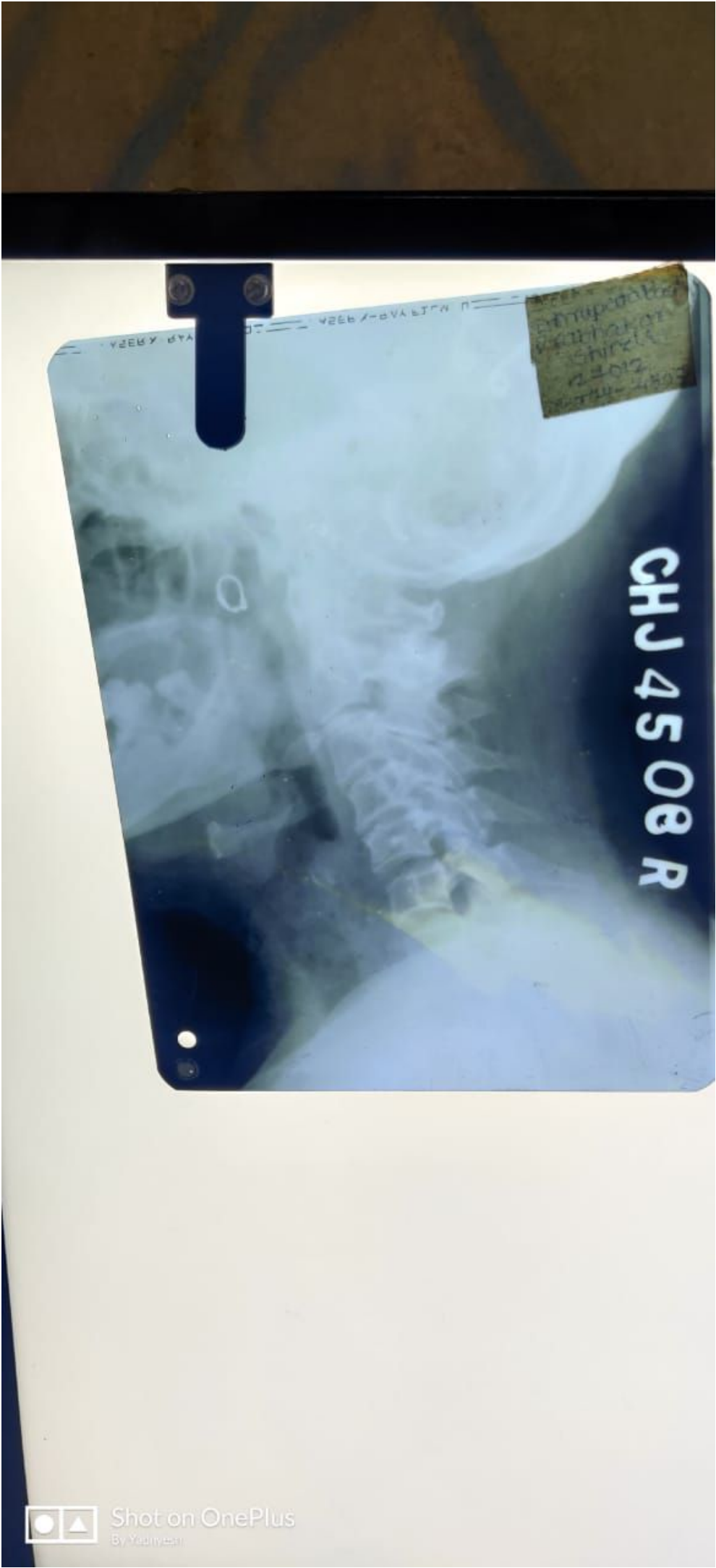

Shot on OnePlus
By Yedhyesri