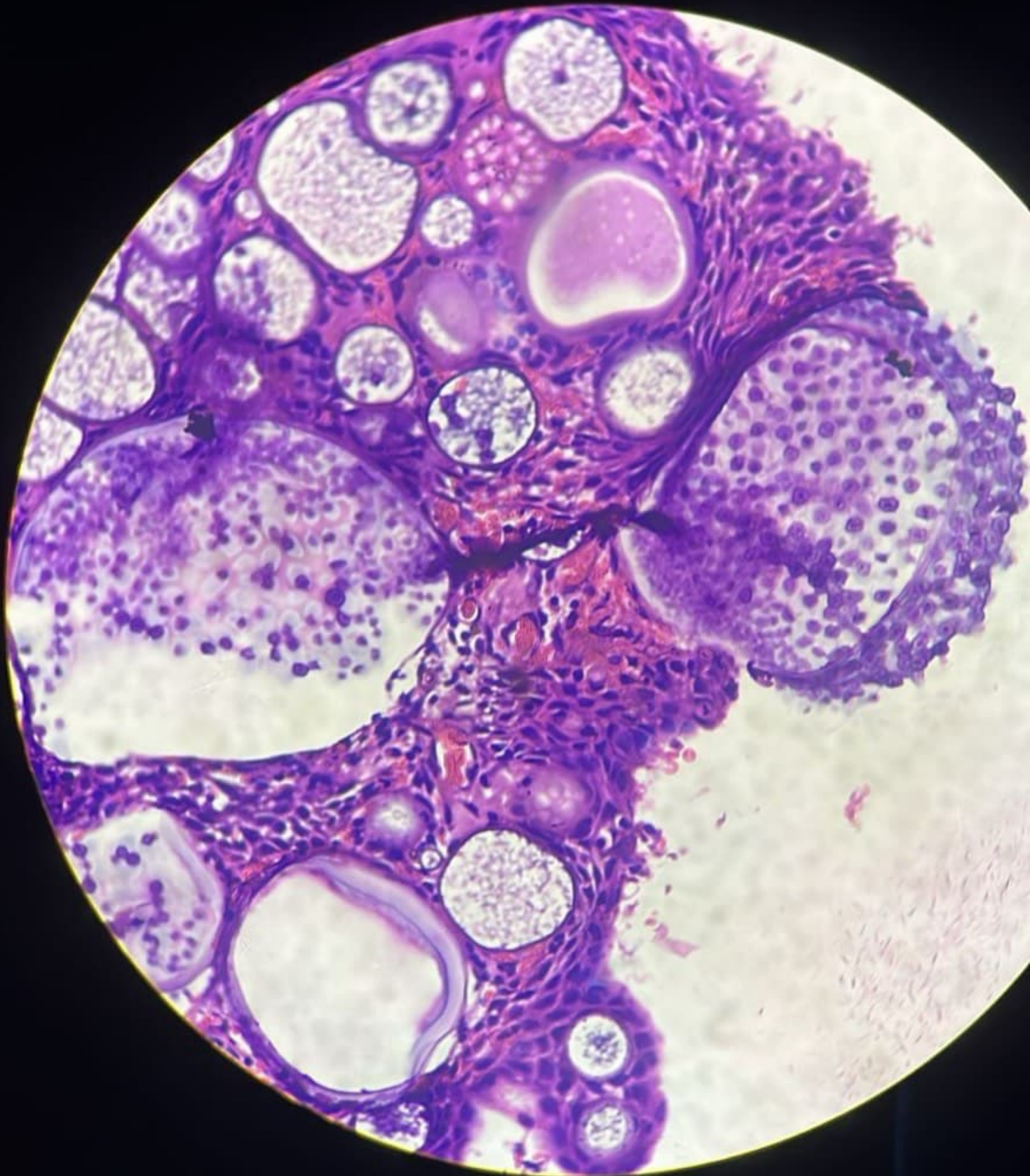
Rhinosporidiosis

SL.NO	FOR EXAMINATION	2
1	Fatty Liver	
2	Calcinosis cutis	
3	Coagulative necrosis	
4	Acute Appendicitis	
5	CVC Lung	
6	TB Lymph Node	
7	Lepromatous leprosy	
8	Atherosclerosis	
9	Pleomorphic Adenoma	
10	Rhinosporidiosis	
11	Lipoma	
12	Hodgkin lymphoma	
13	Renal Cell Carcinoma	
14	Leiomyoma	
15	Adenocarcinoma colon	
16	Teratoma ovary	
17	Fibroadenoma	
18	Carcinoma Breast	



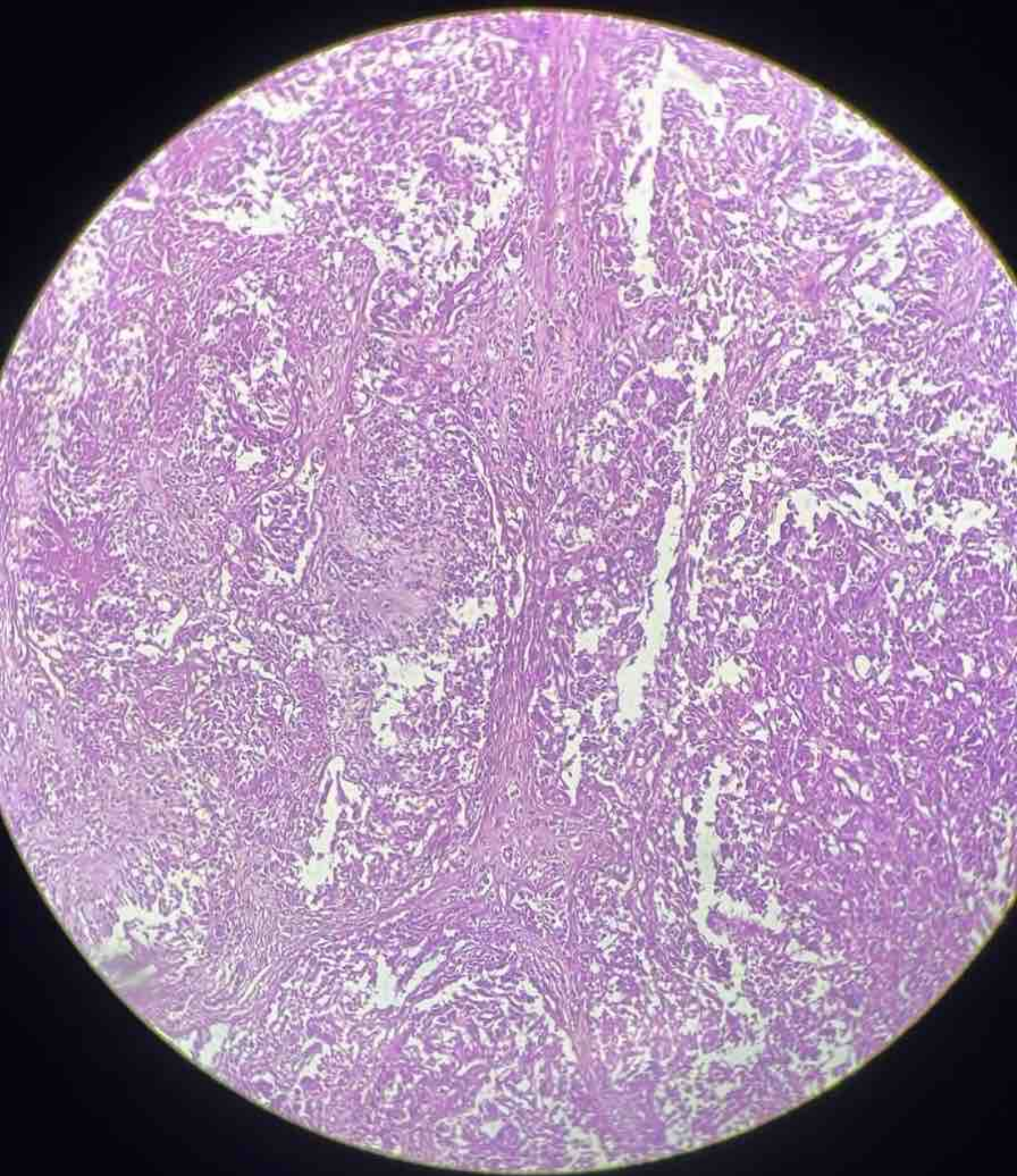

Pleomorphic adenoma



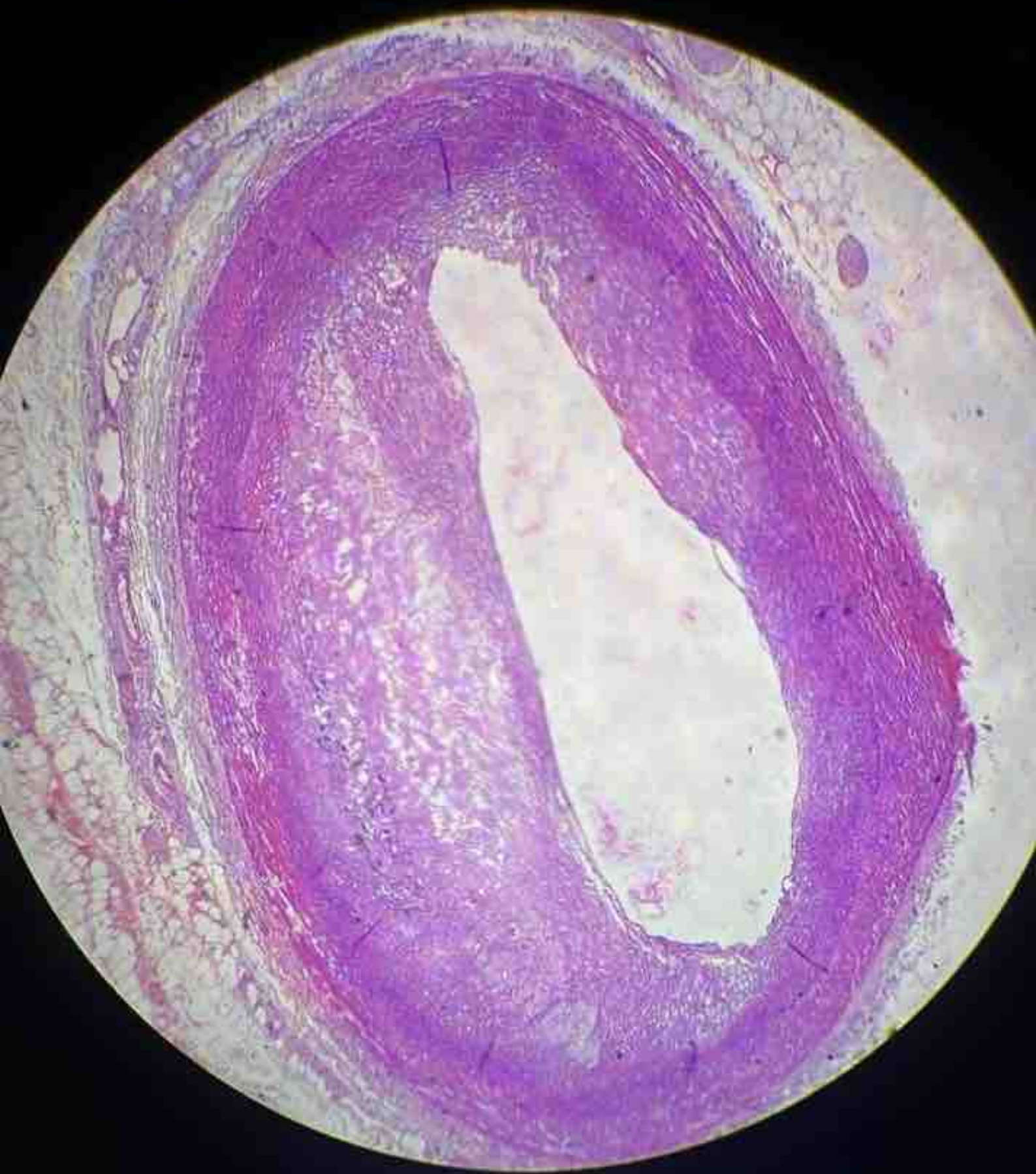

Atherosclerosis



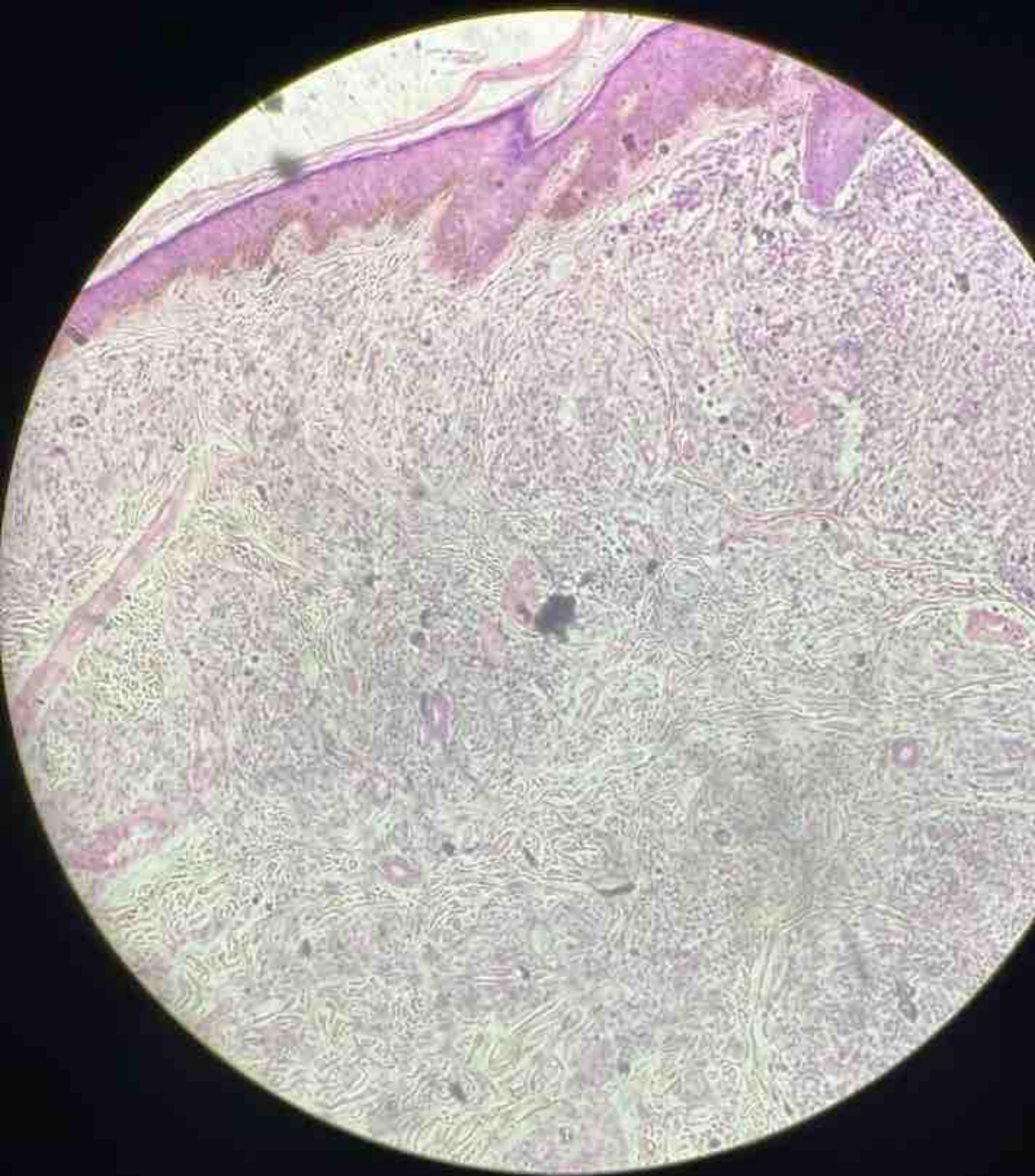

Lepromatous leprosy



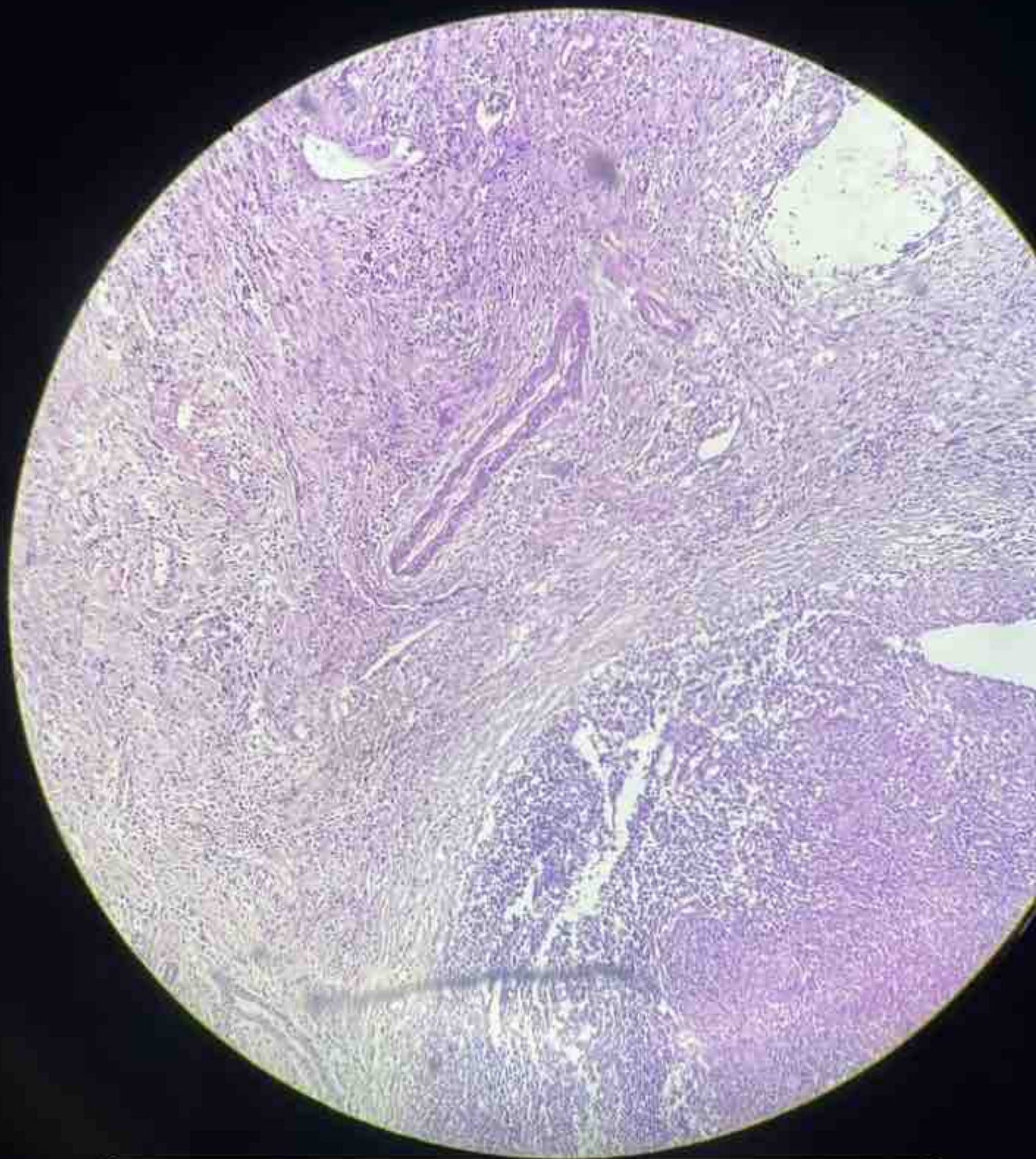

Granuloma lymph node



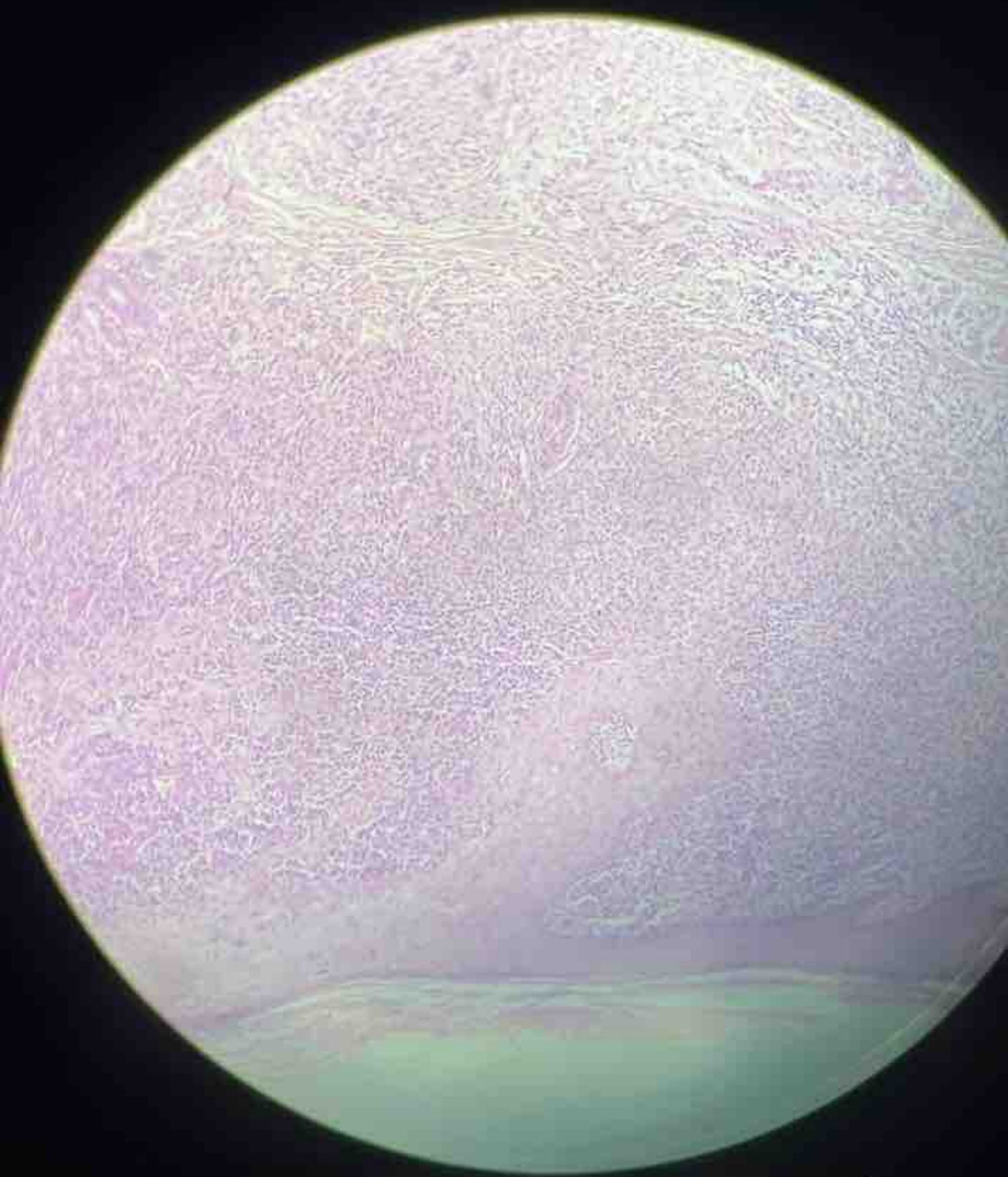

Lepromatous leprosy



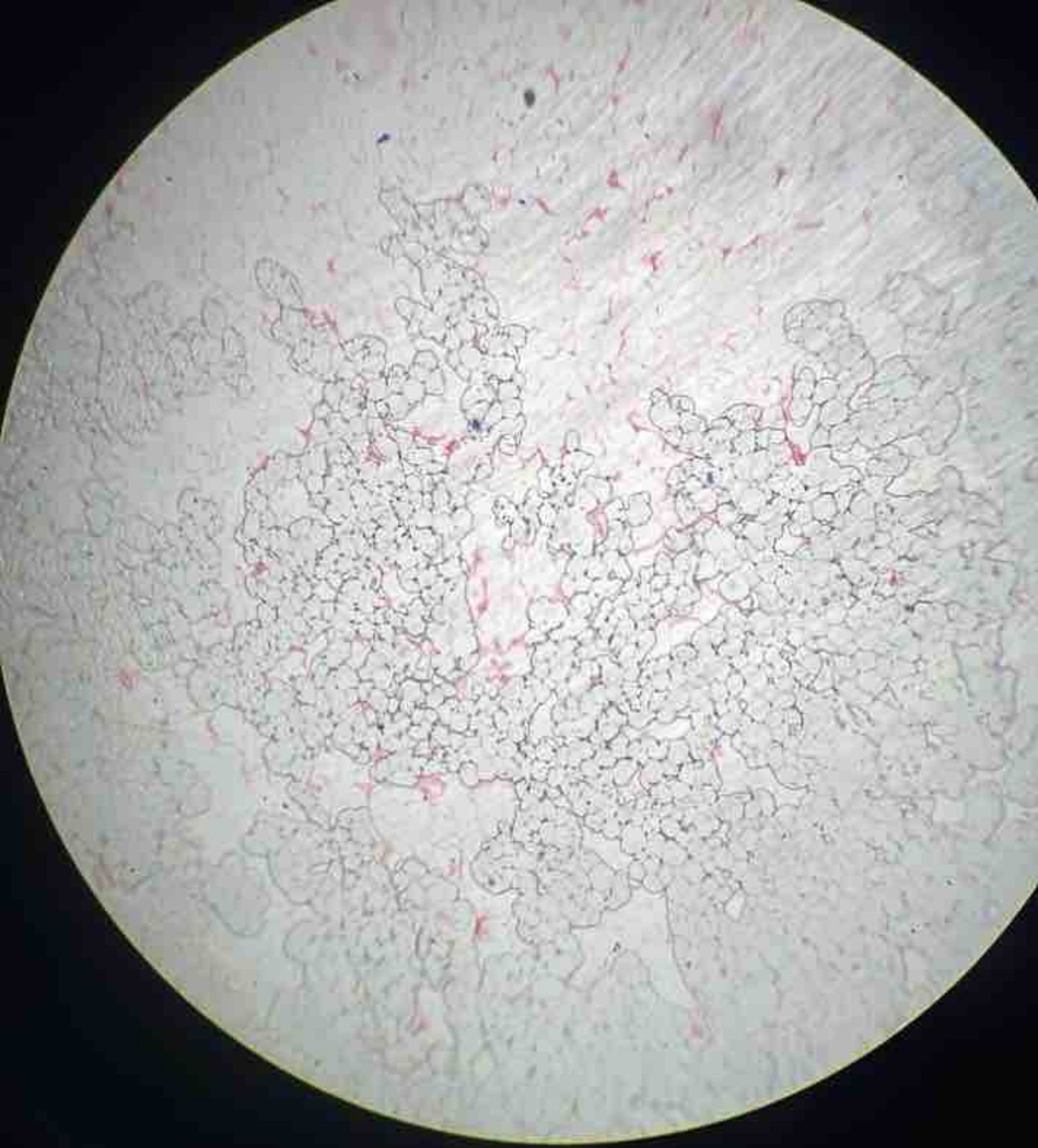

Lipoma



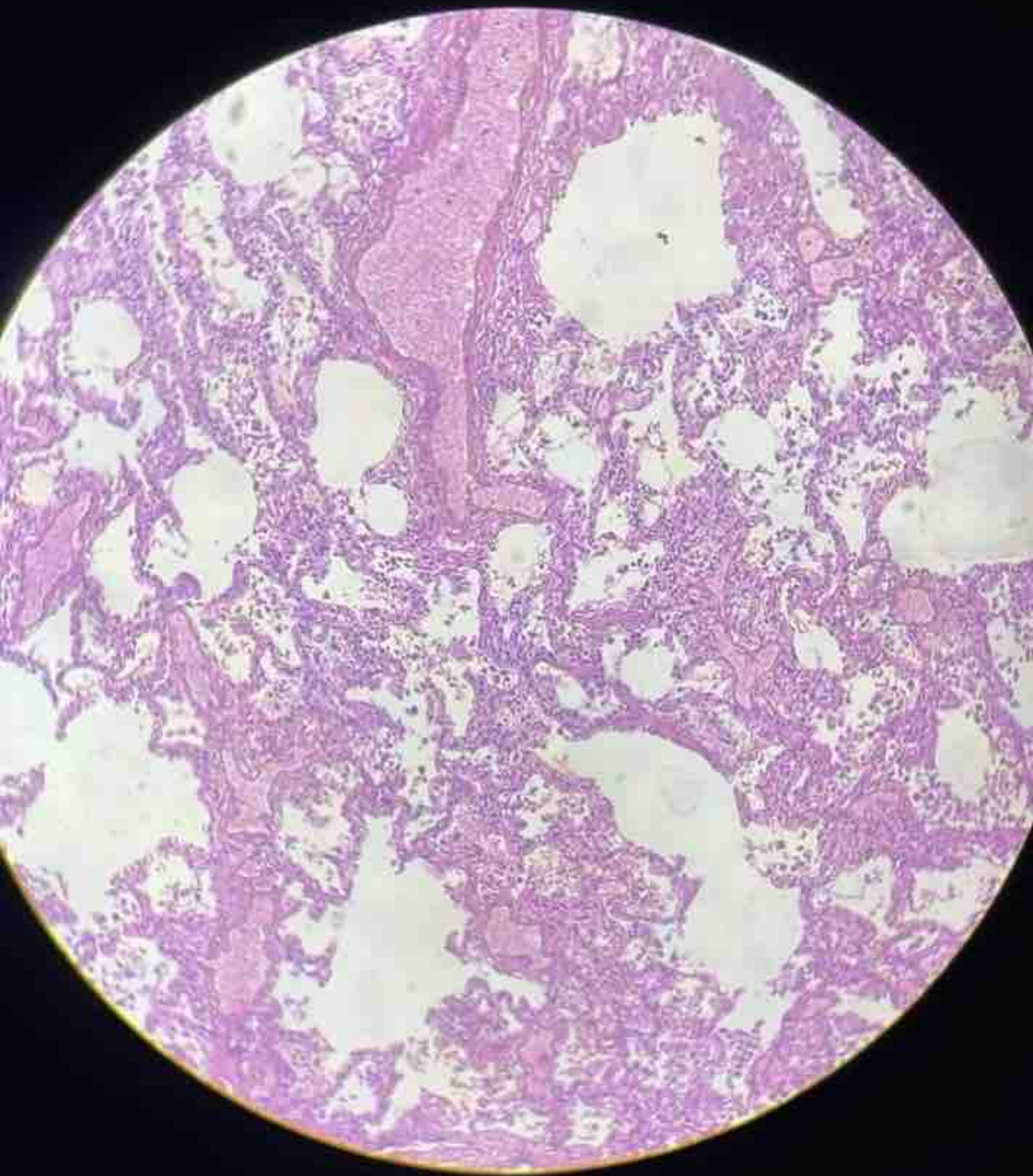

CVC lung



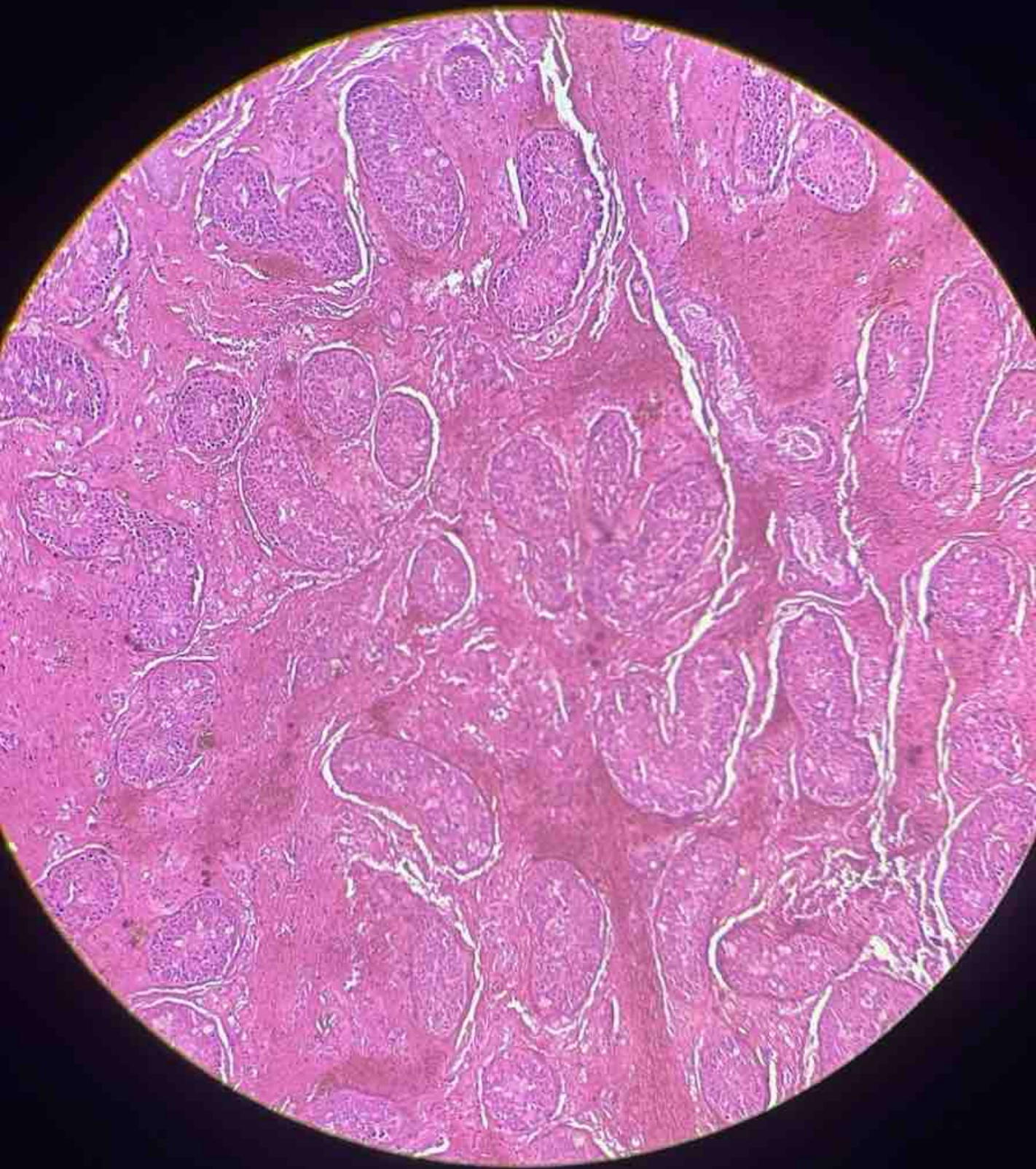

Coagulative necrosis



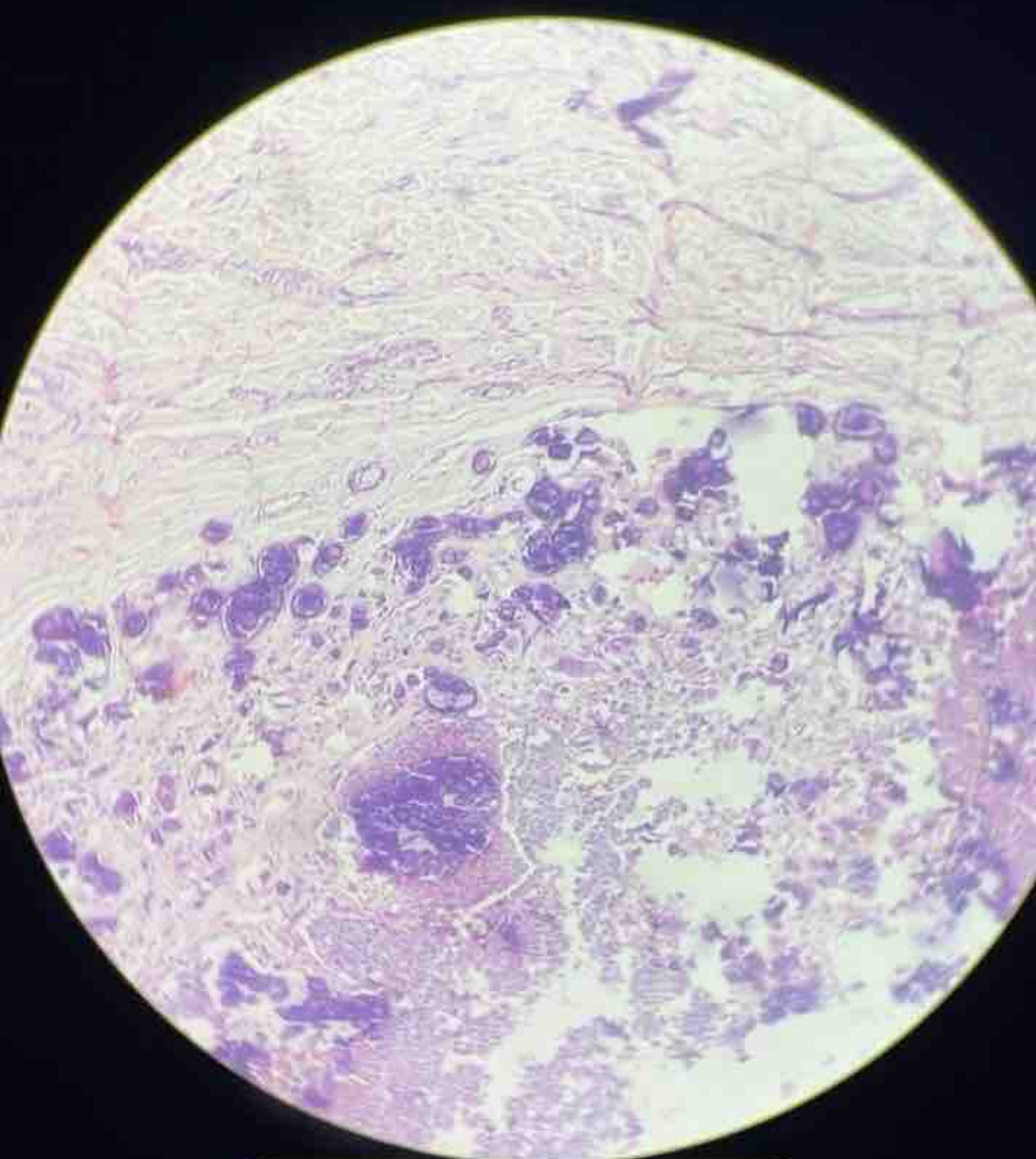

Calcinosis cutis



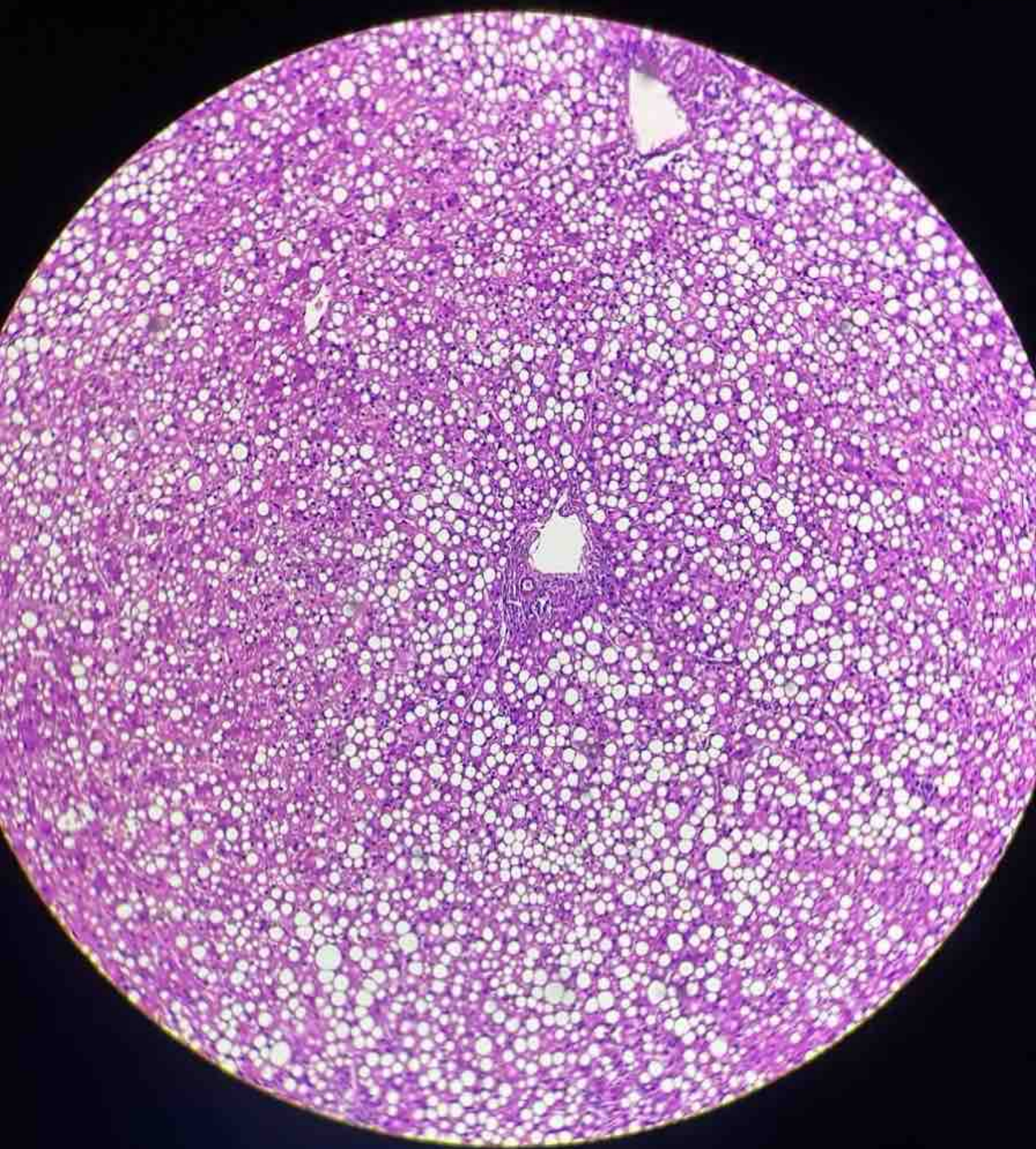

Fatty liver



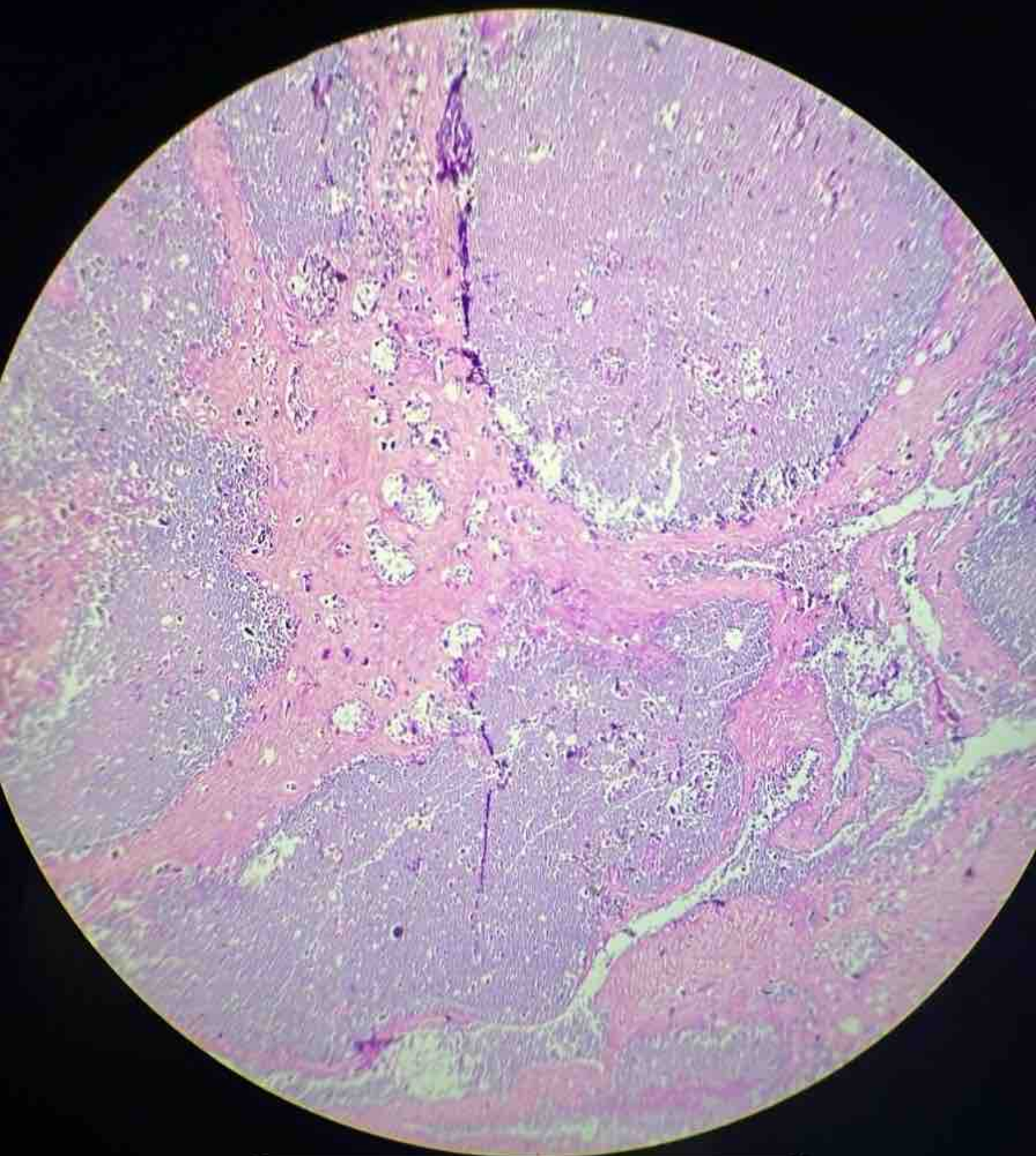

Calcinosis cutis



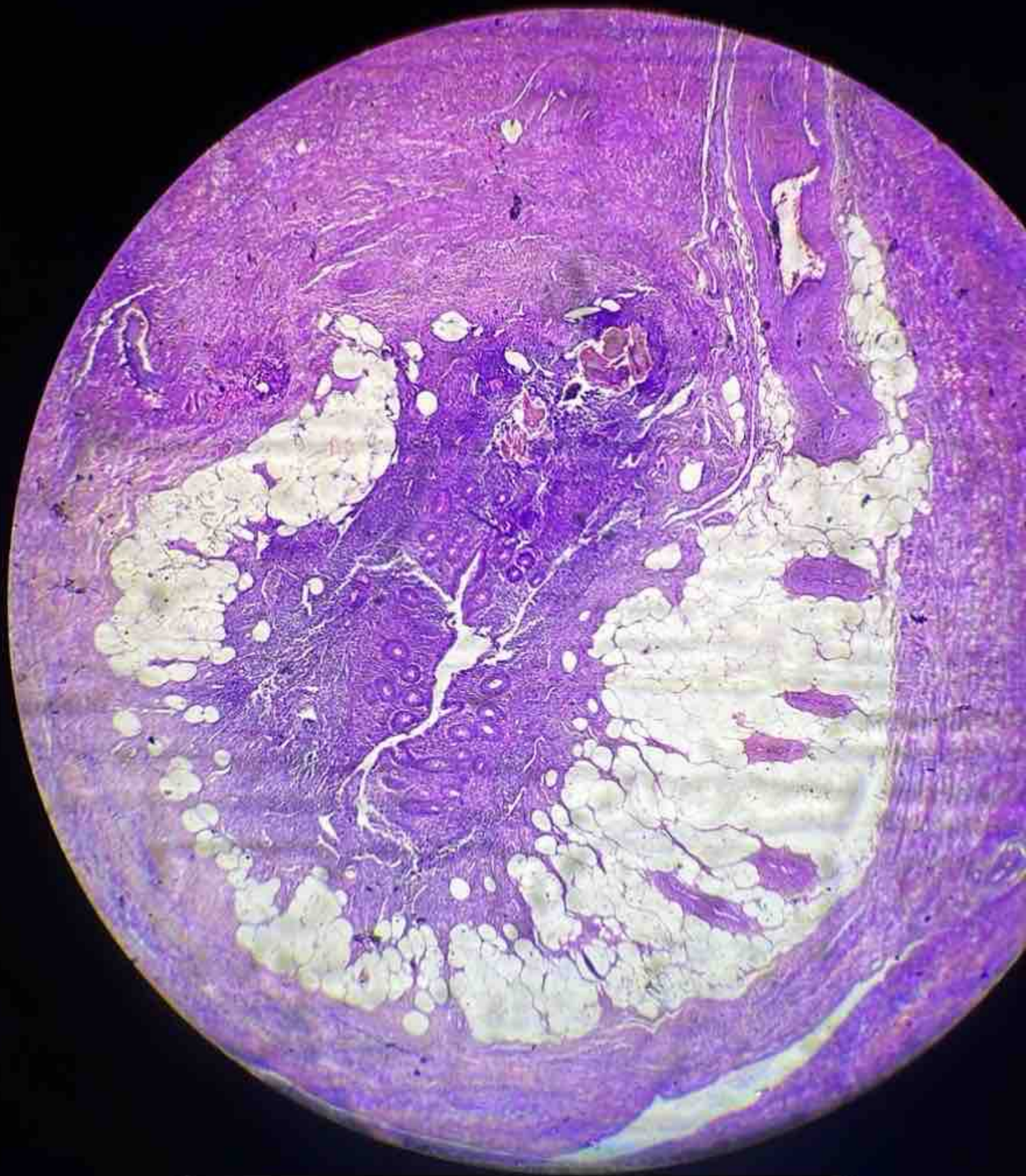

Acute appendicitis



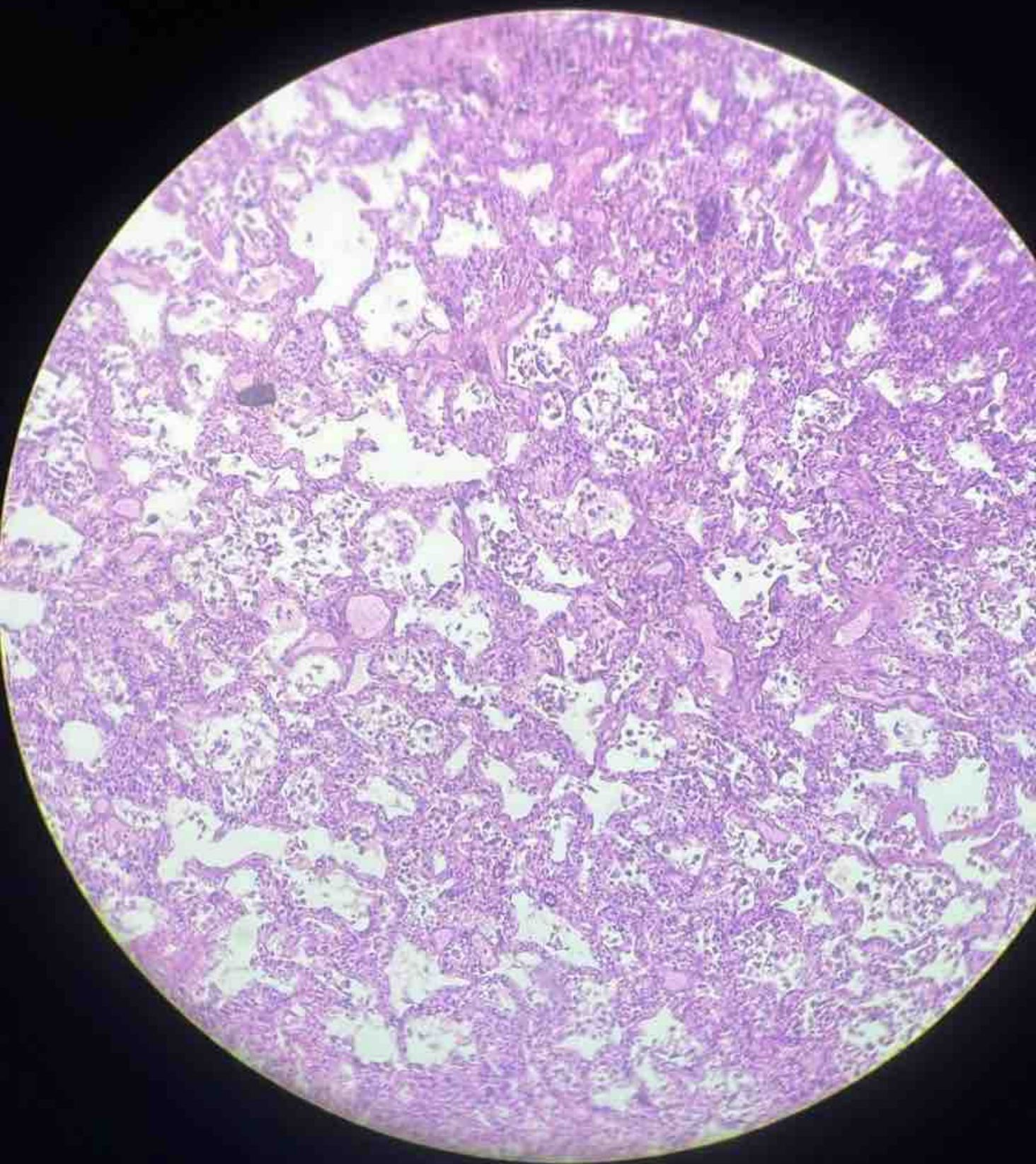

CVC lung



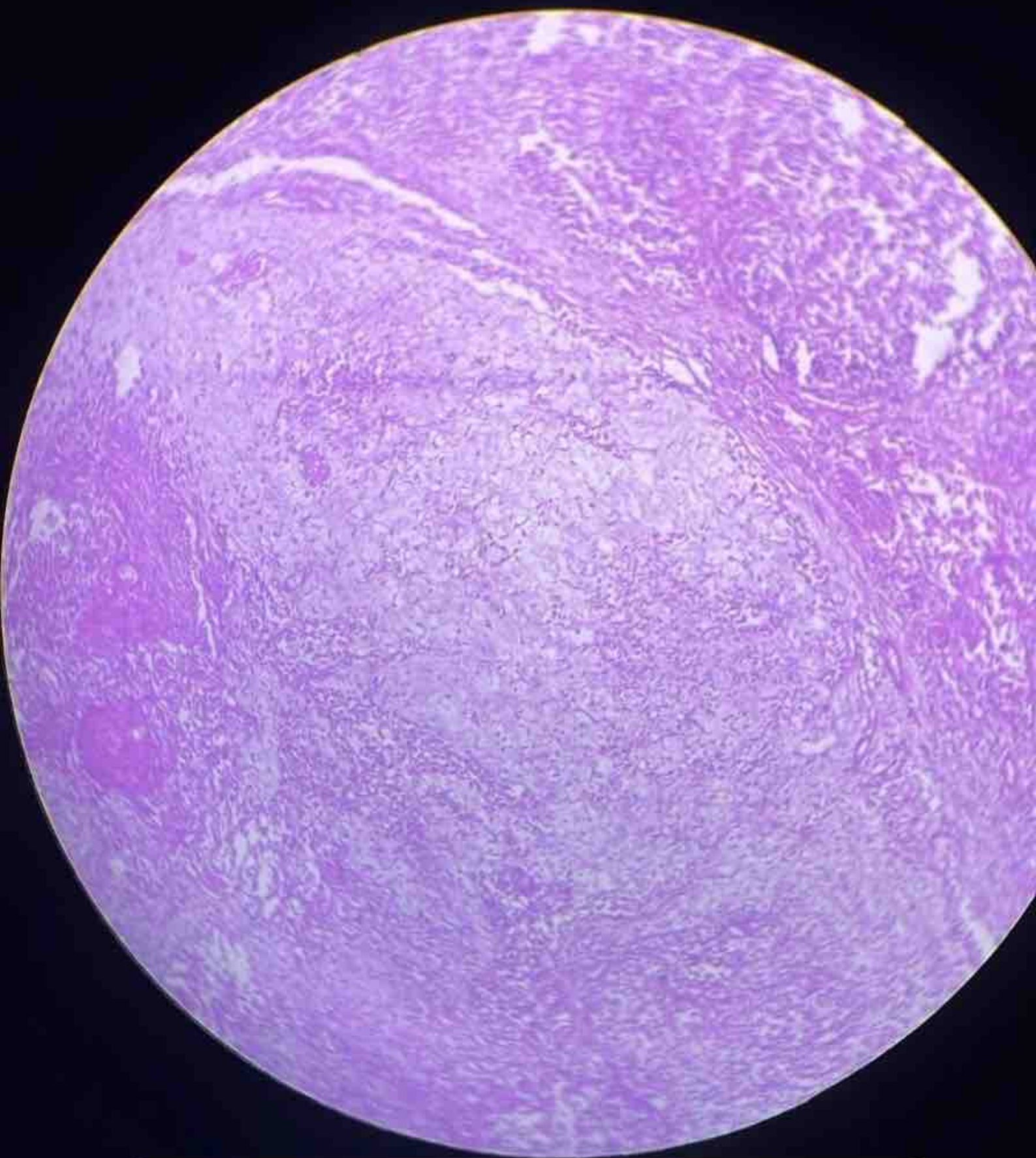

Pleomorphic adenoma



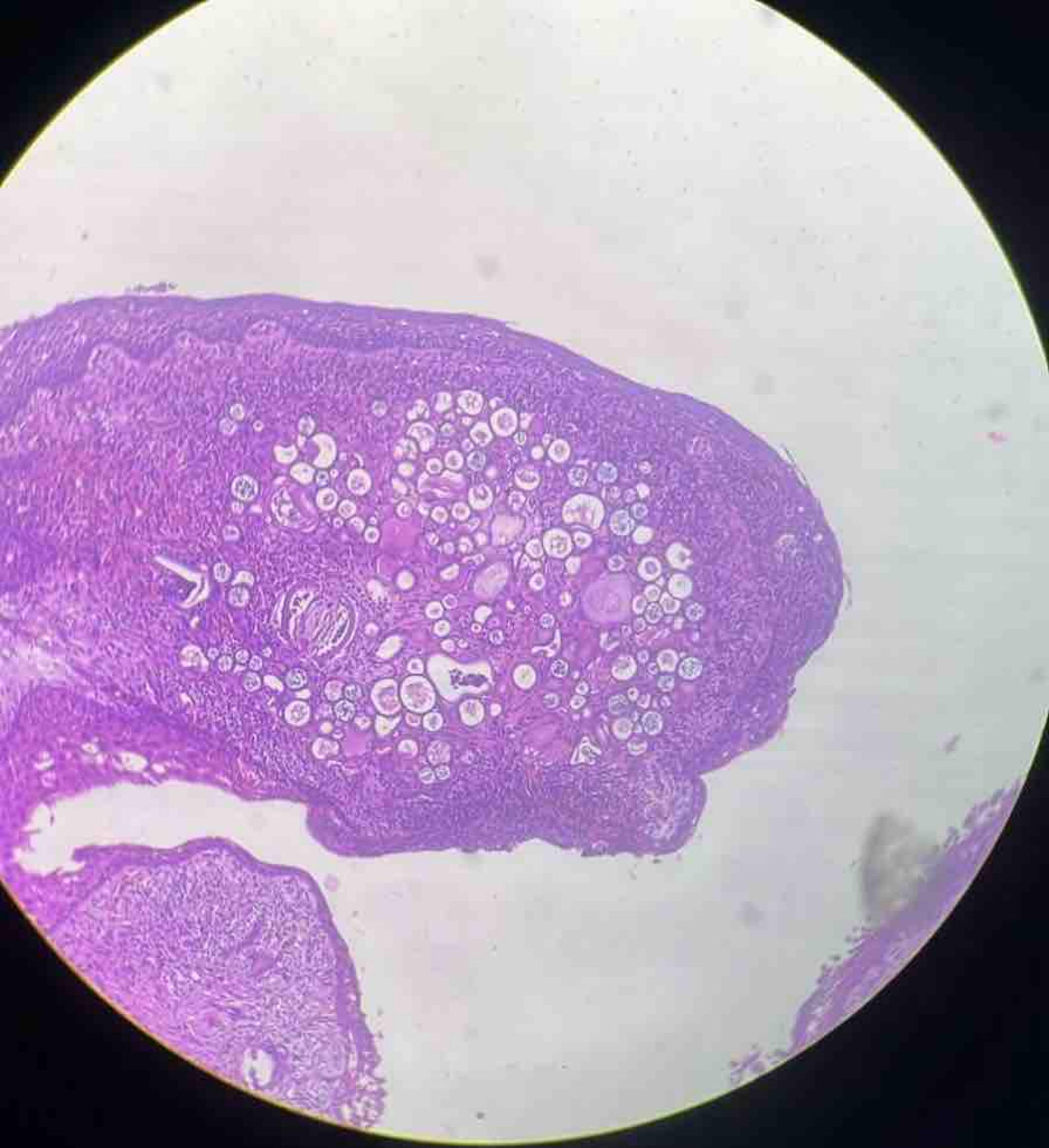

Rhinosporiodosis



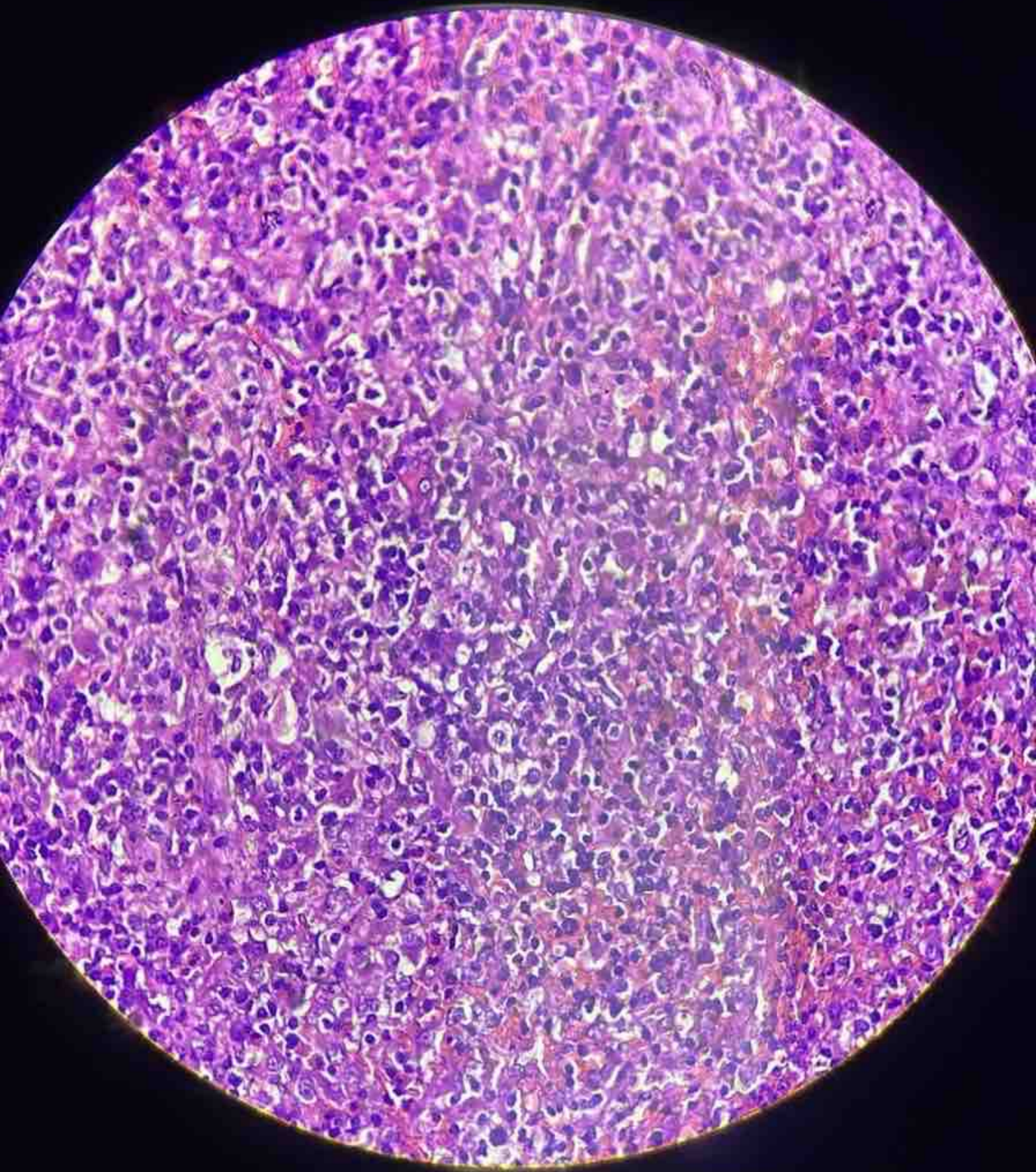

Hodgkin lymphoma



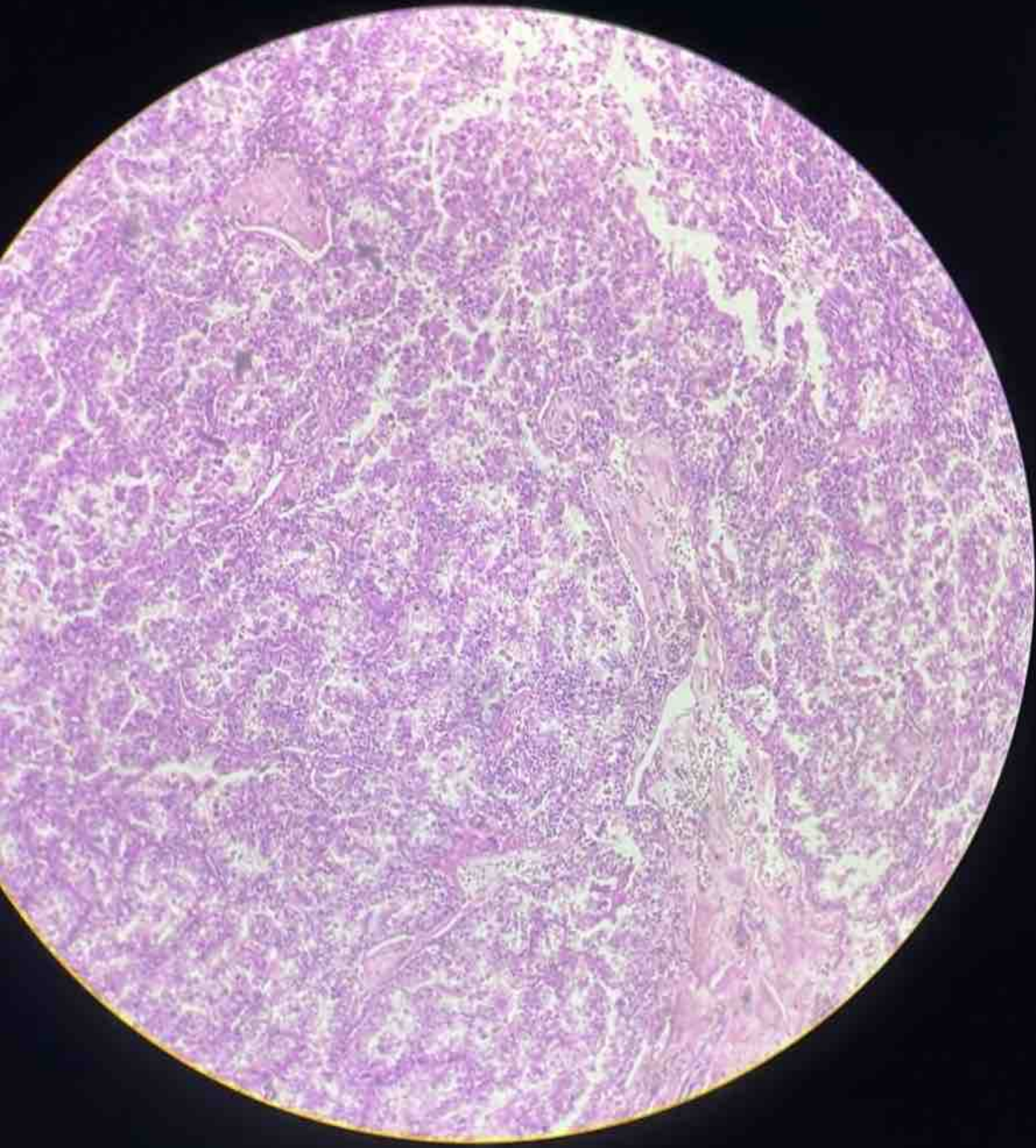

Renal cell carcinoma



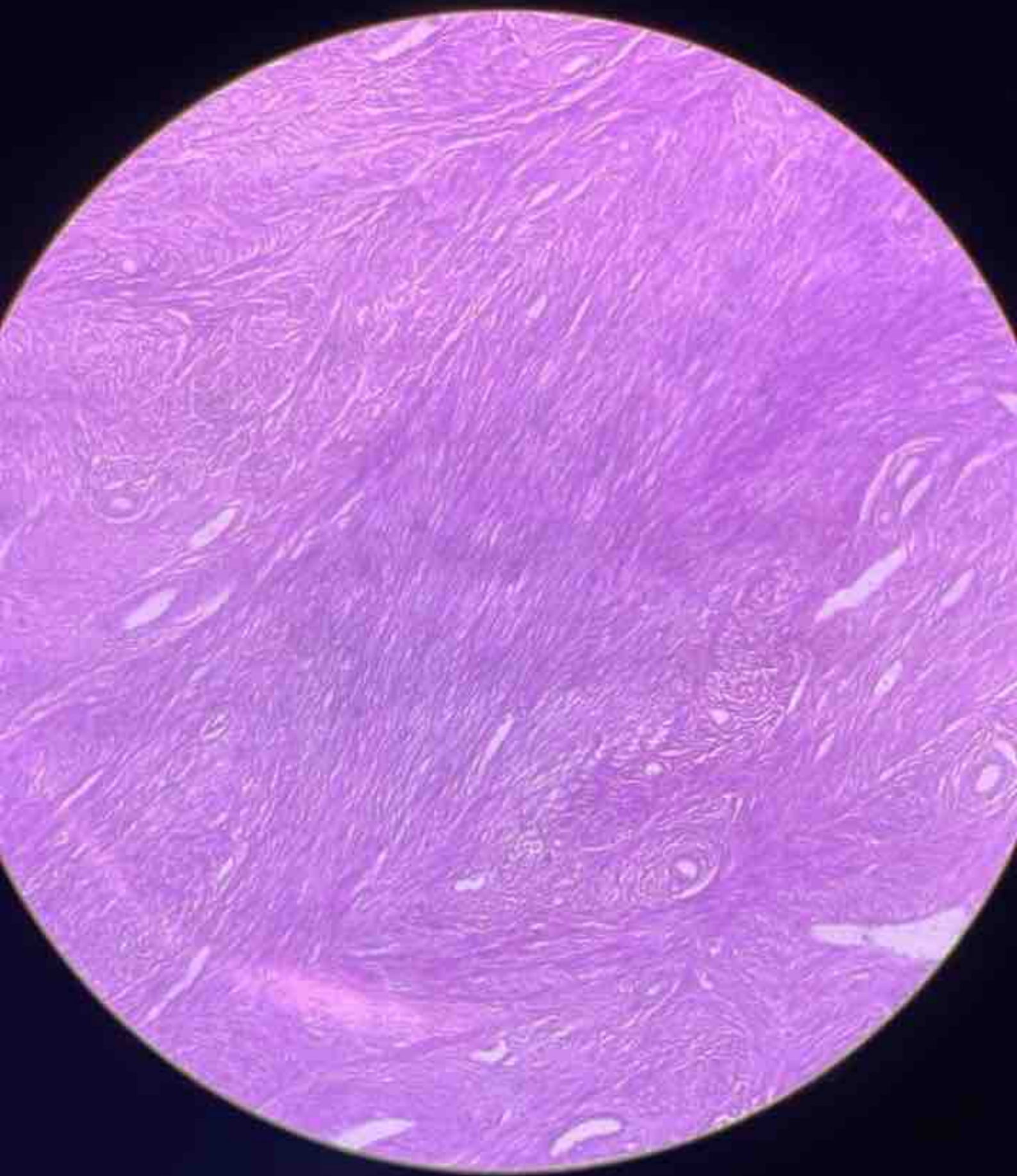

Leiomyoma



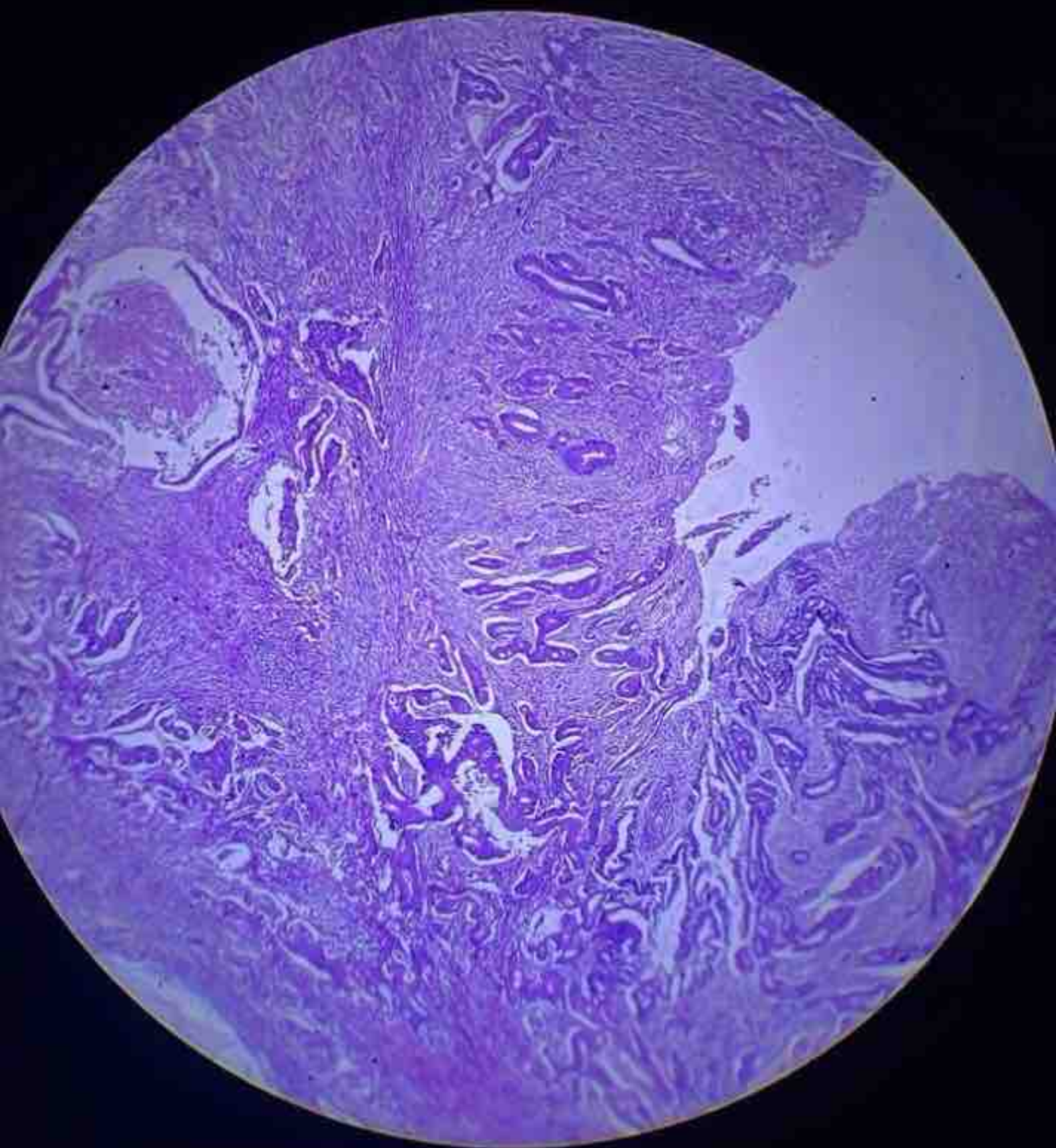

Adenocarcinoma colon



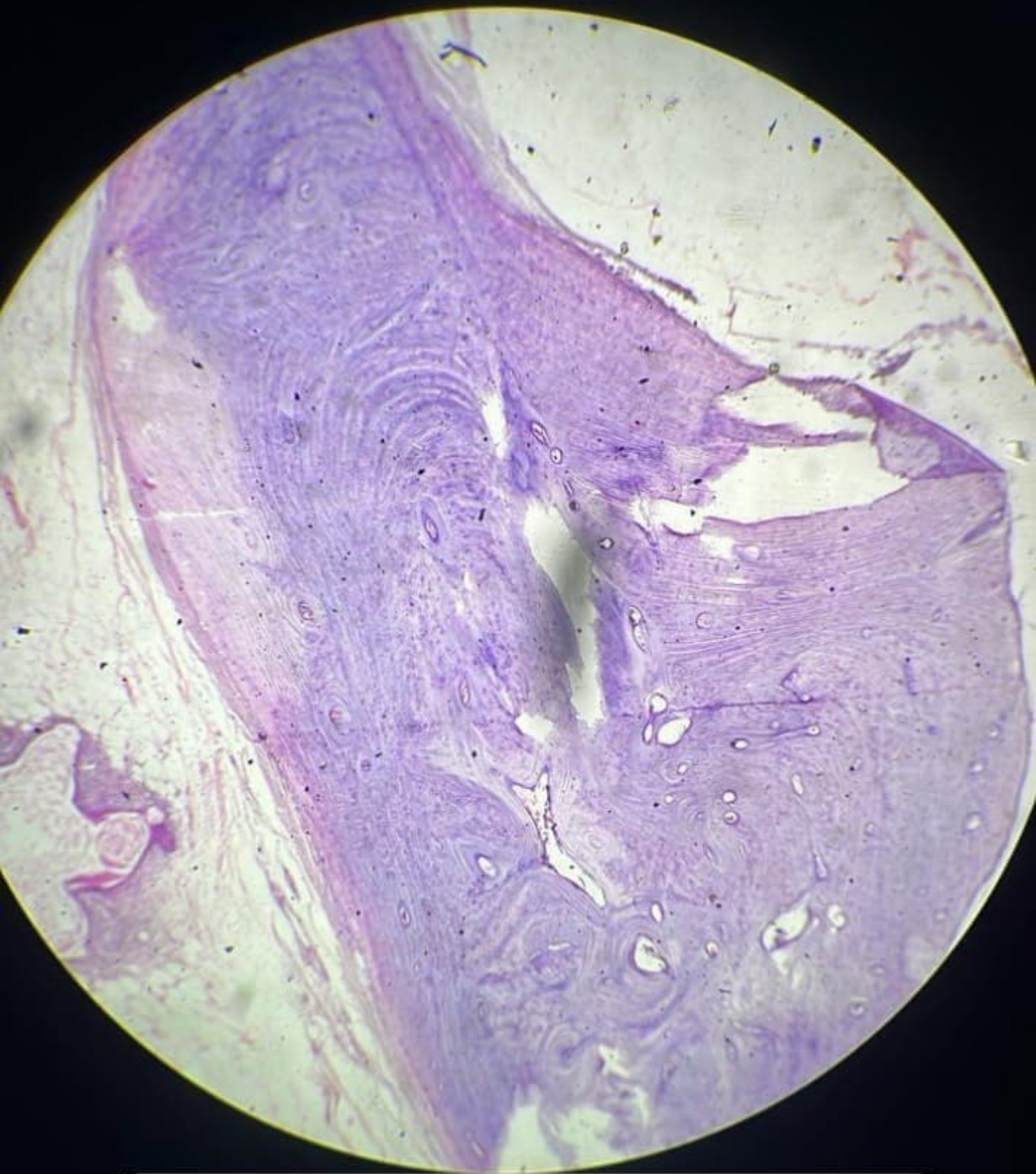

Mature cystic teratoma



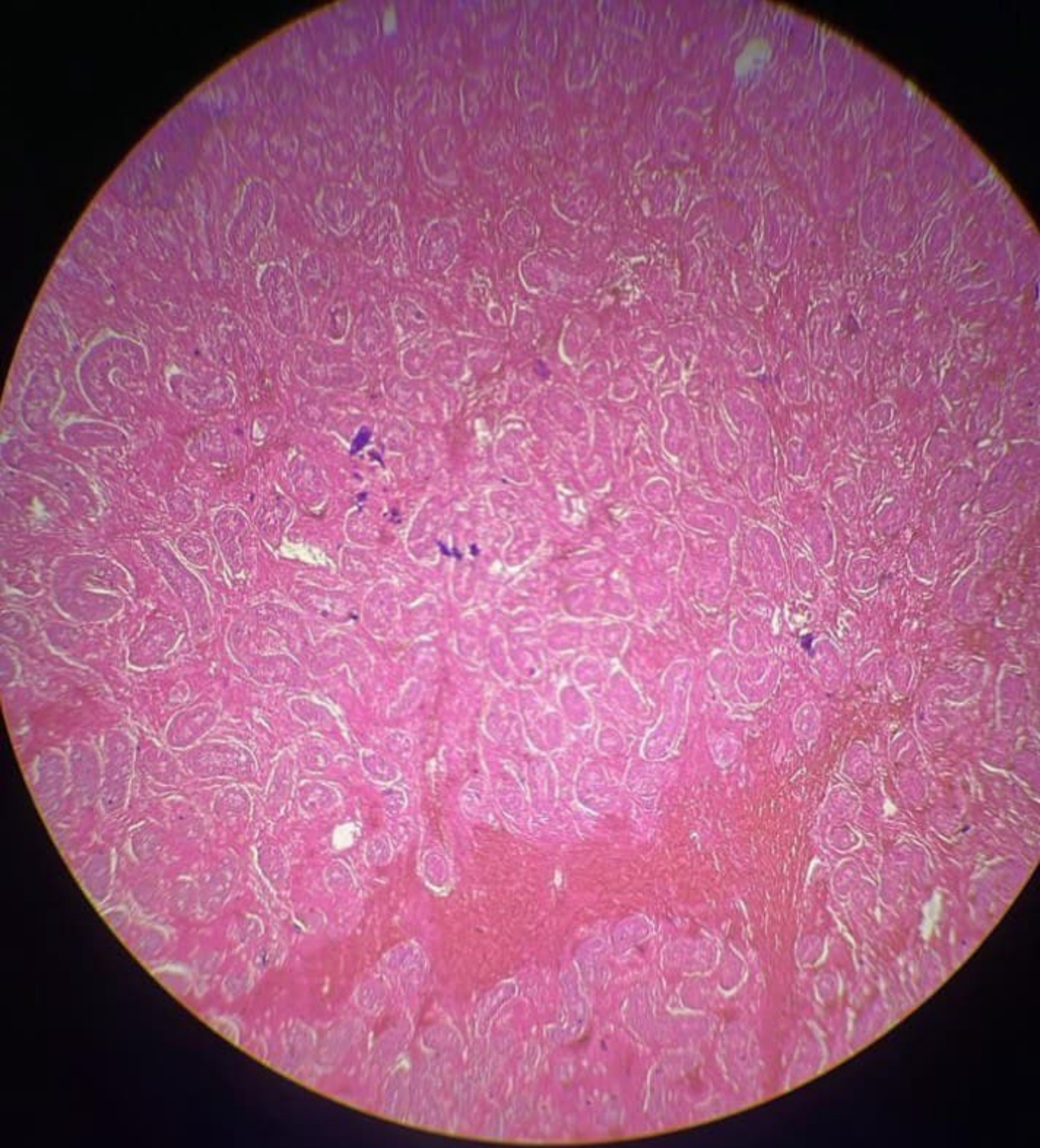

Coagulative necrosis



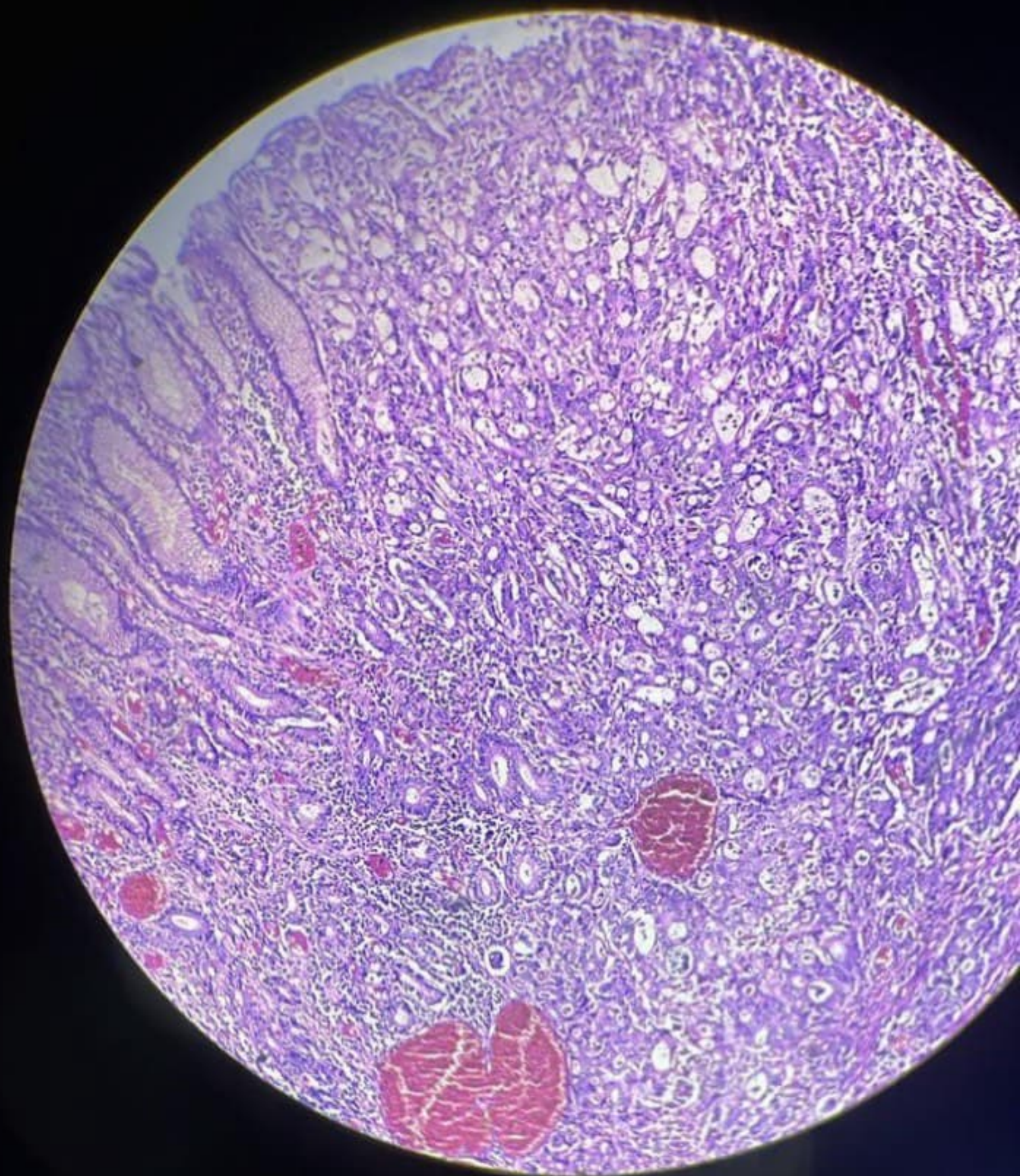

Adenocarcinoma



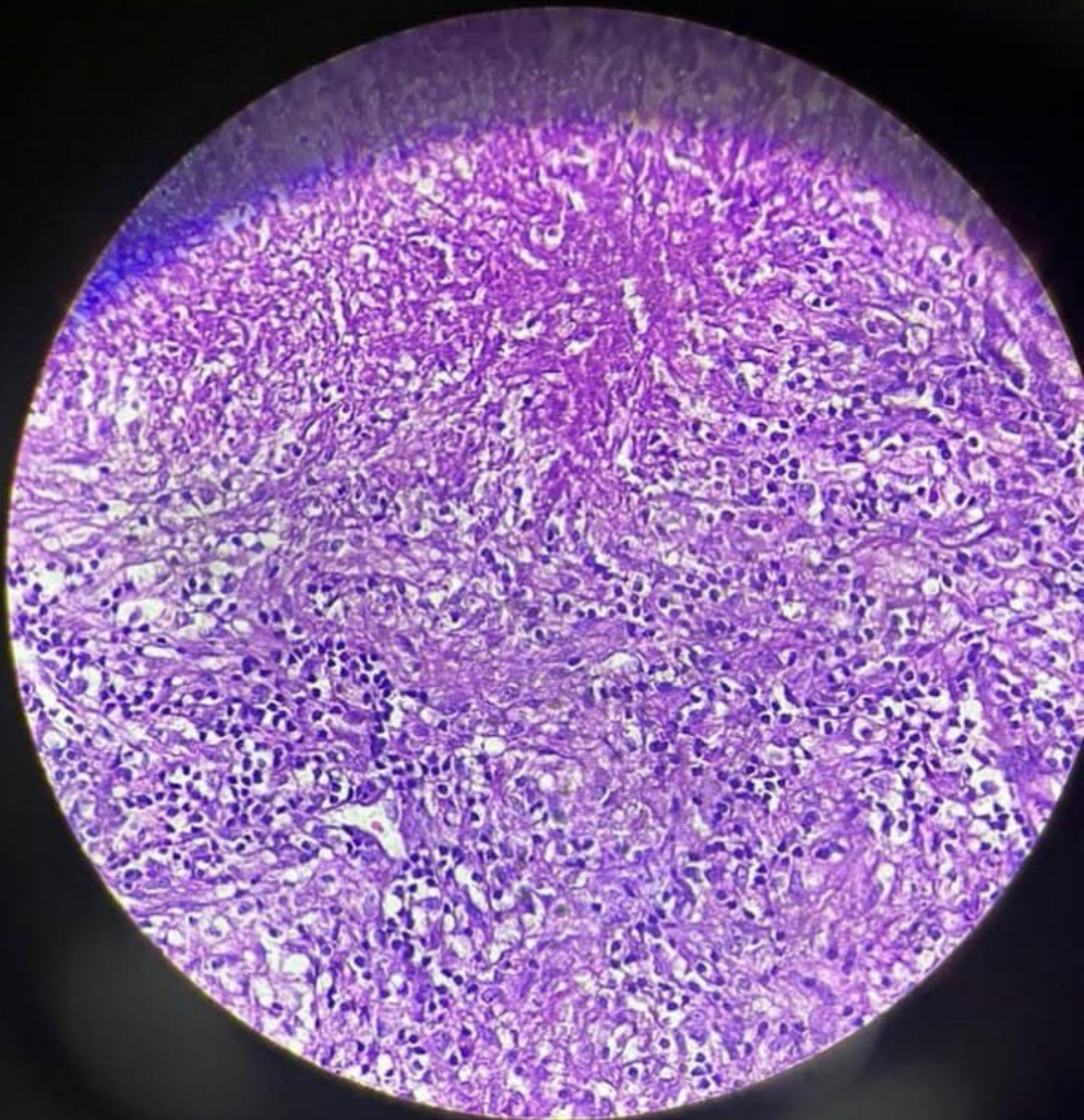

TB lymph node



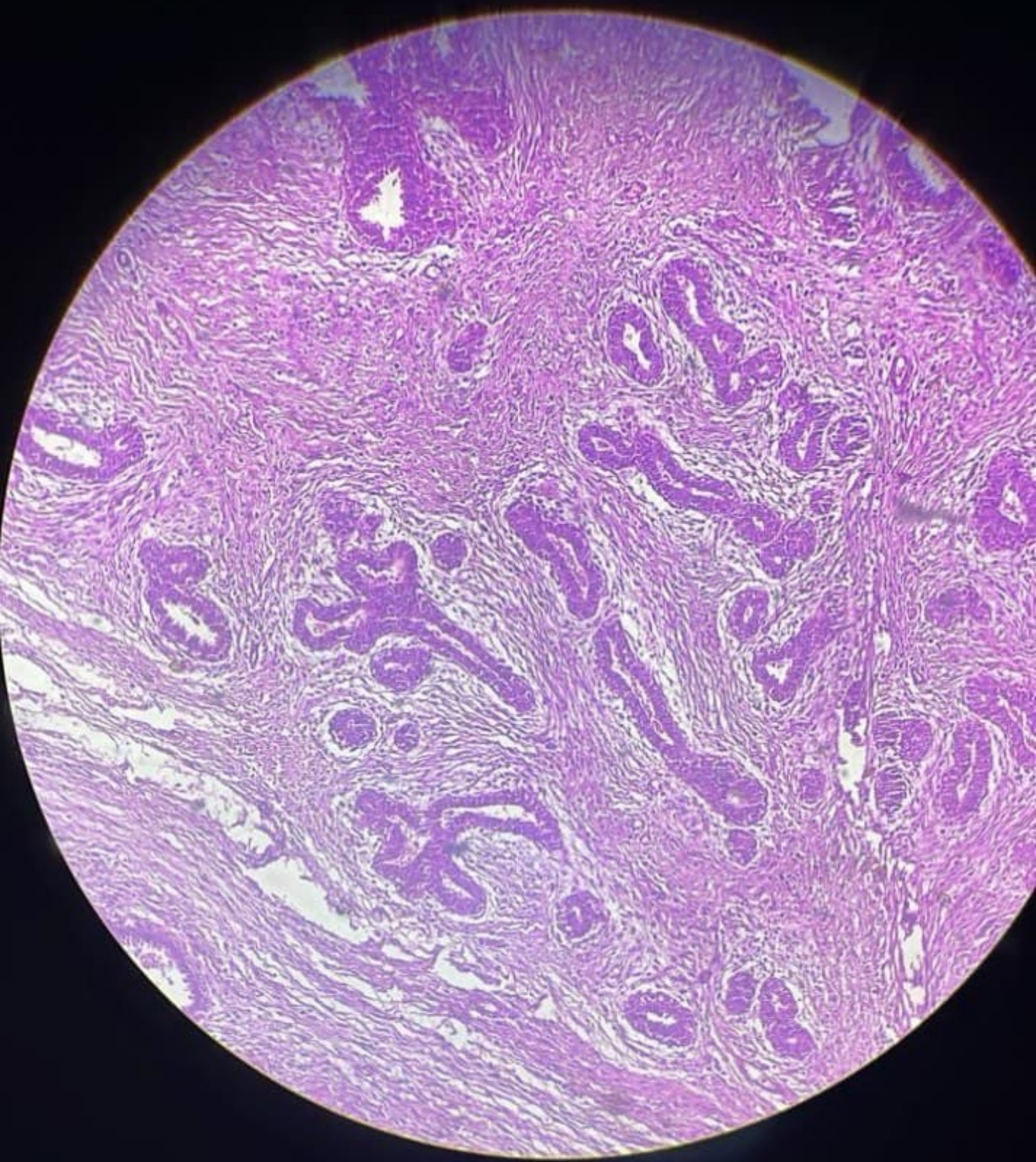

Fibroadenoma



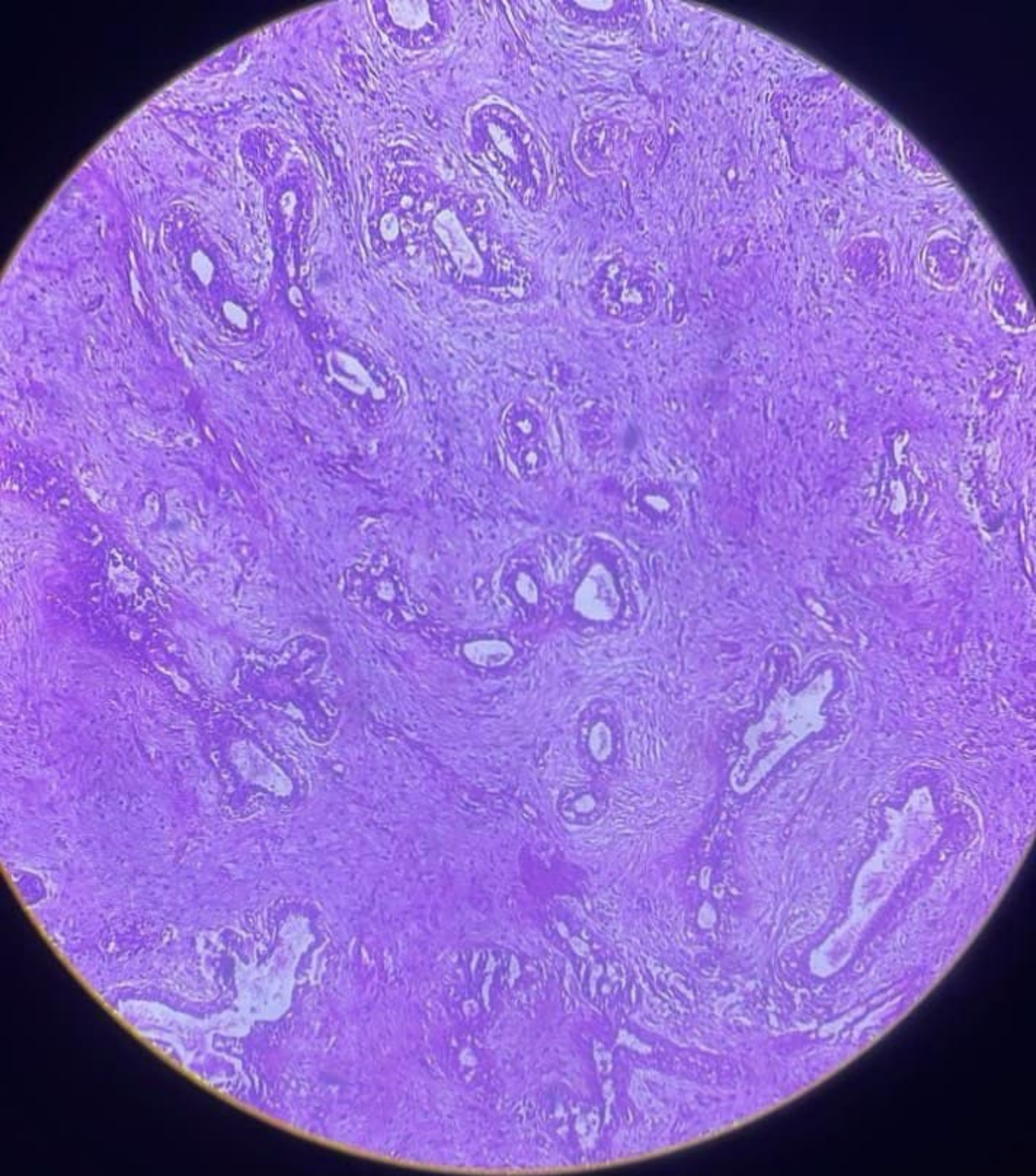

Fibroadenoma



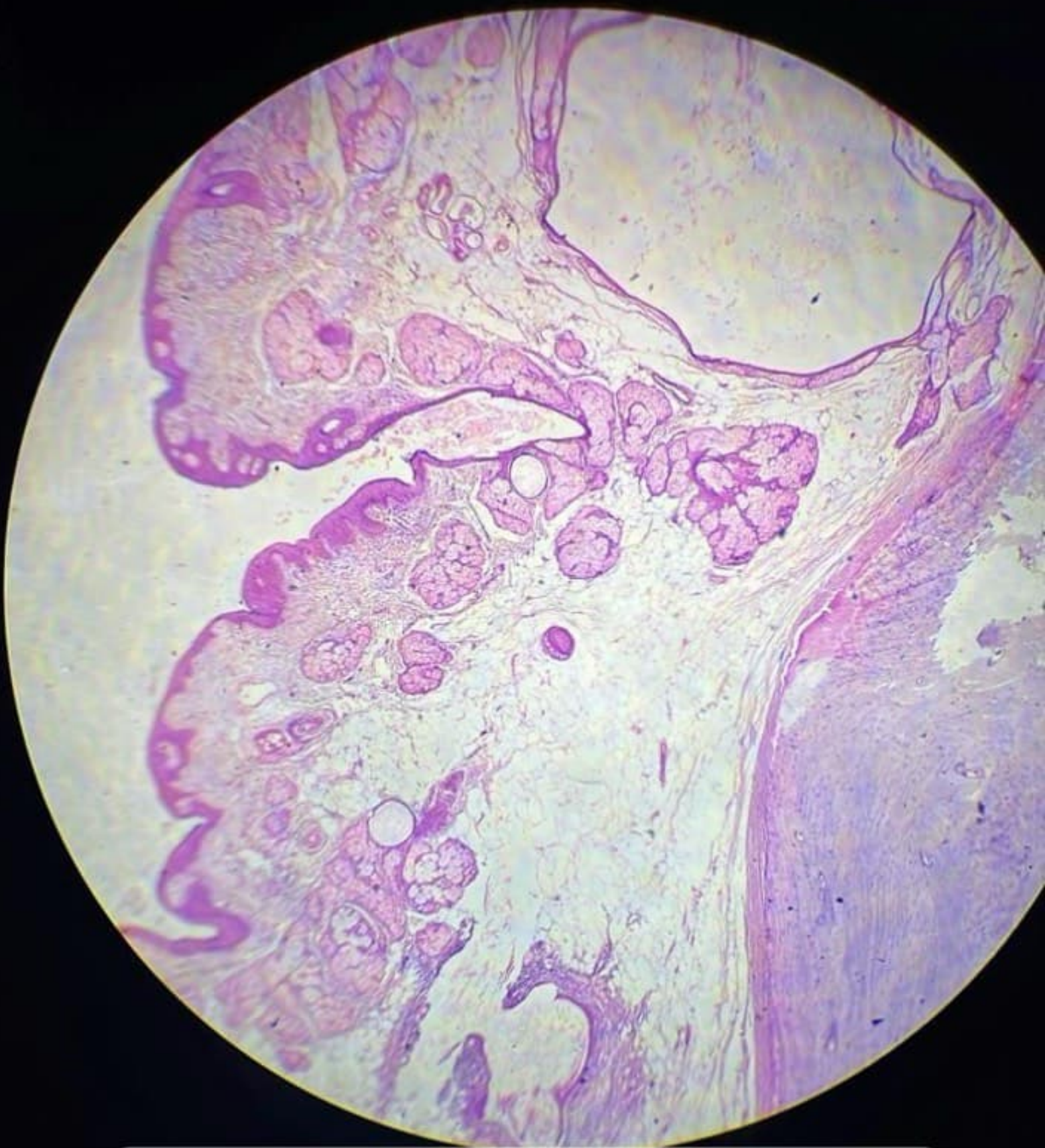

Mature cystic teratoma



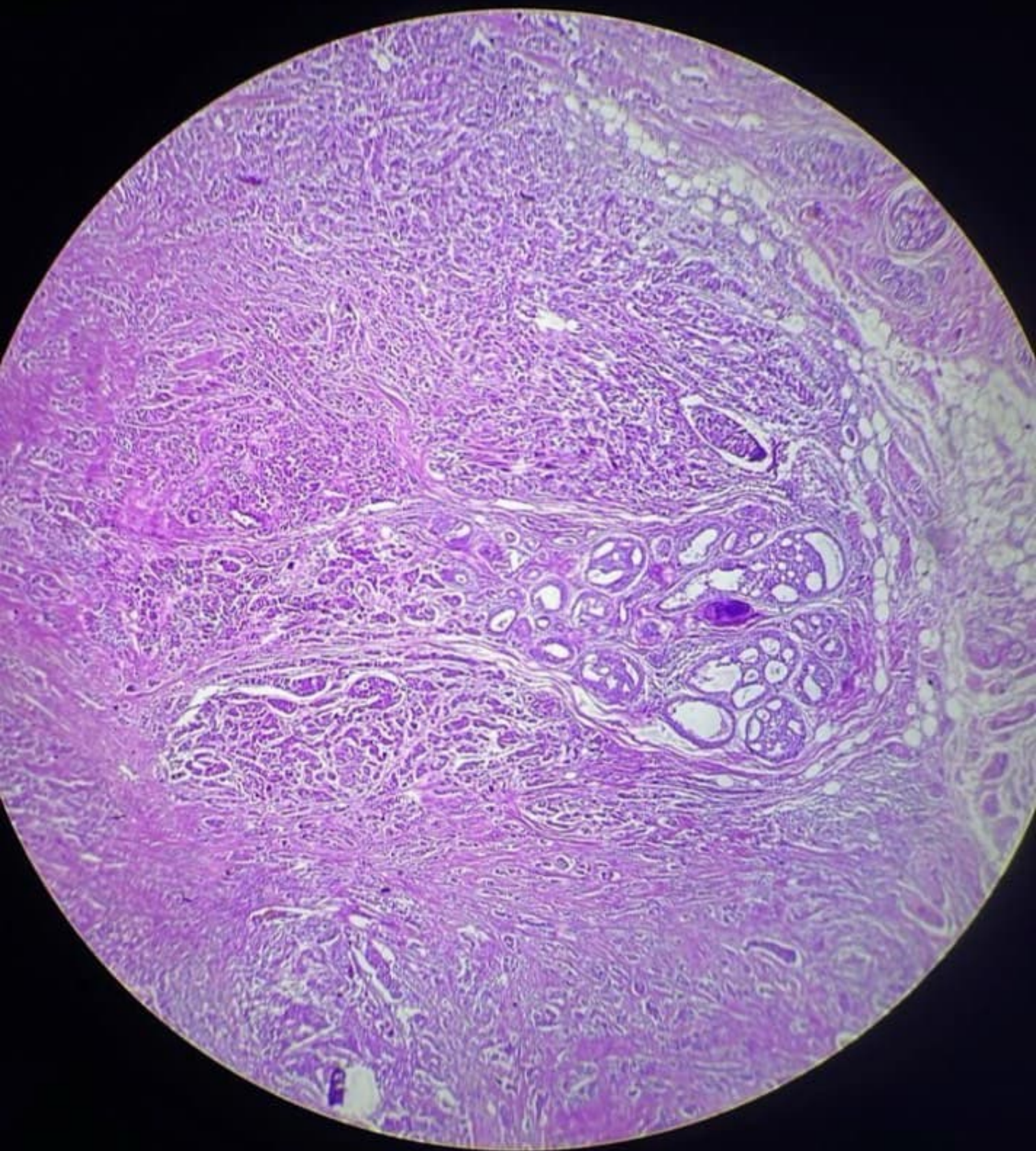

CA breast