FOREARM

Ant. Forearm



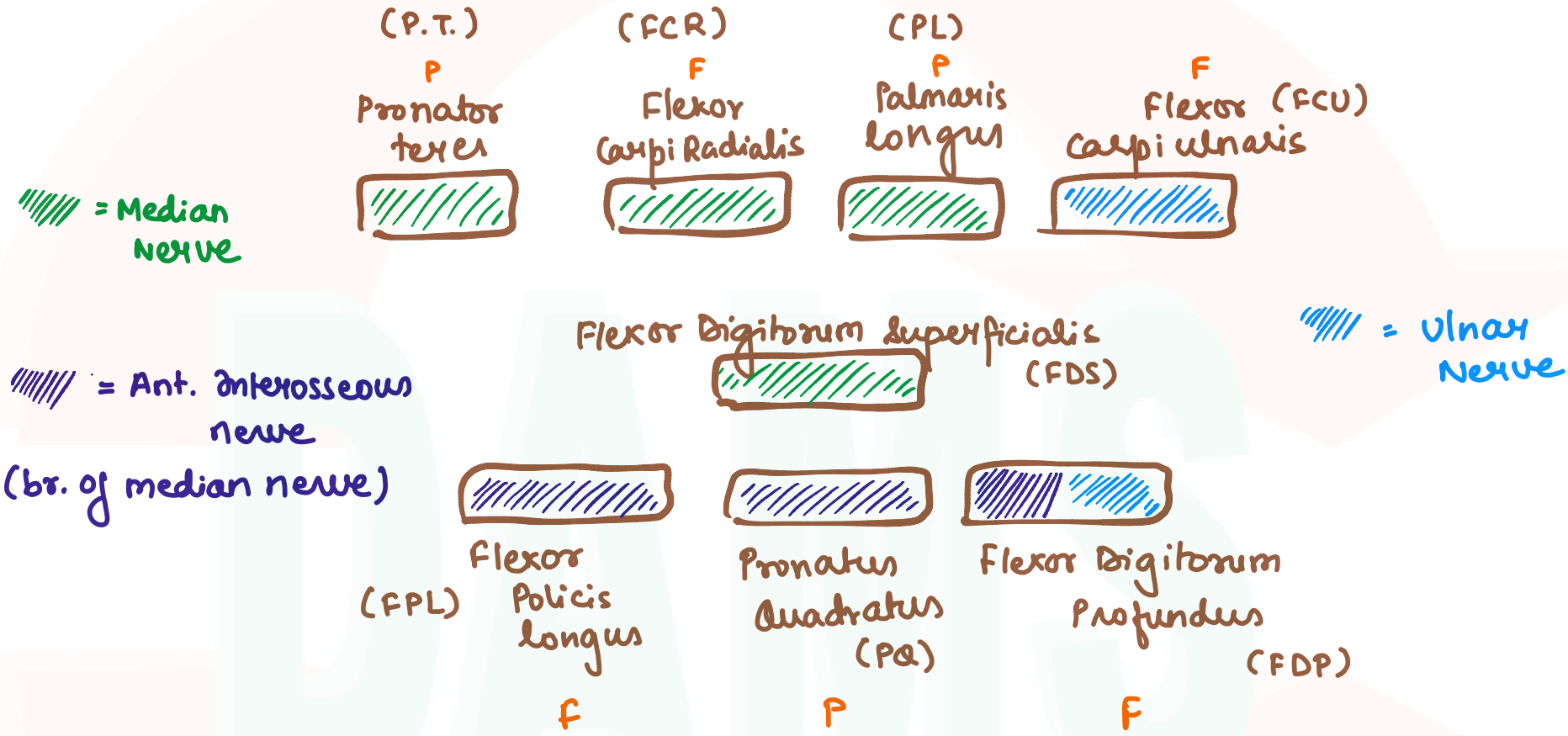

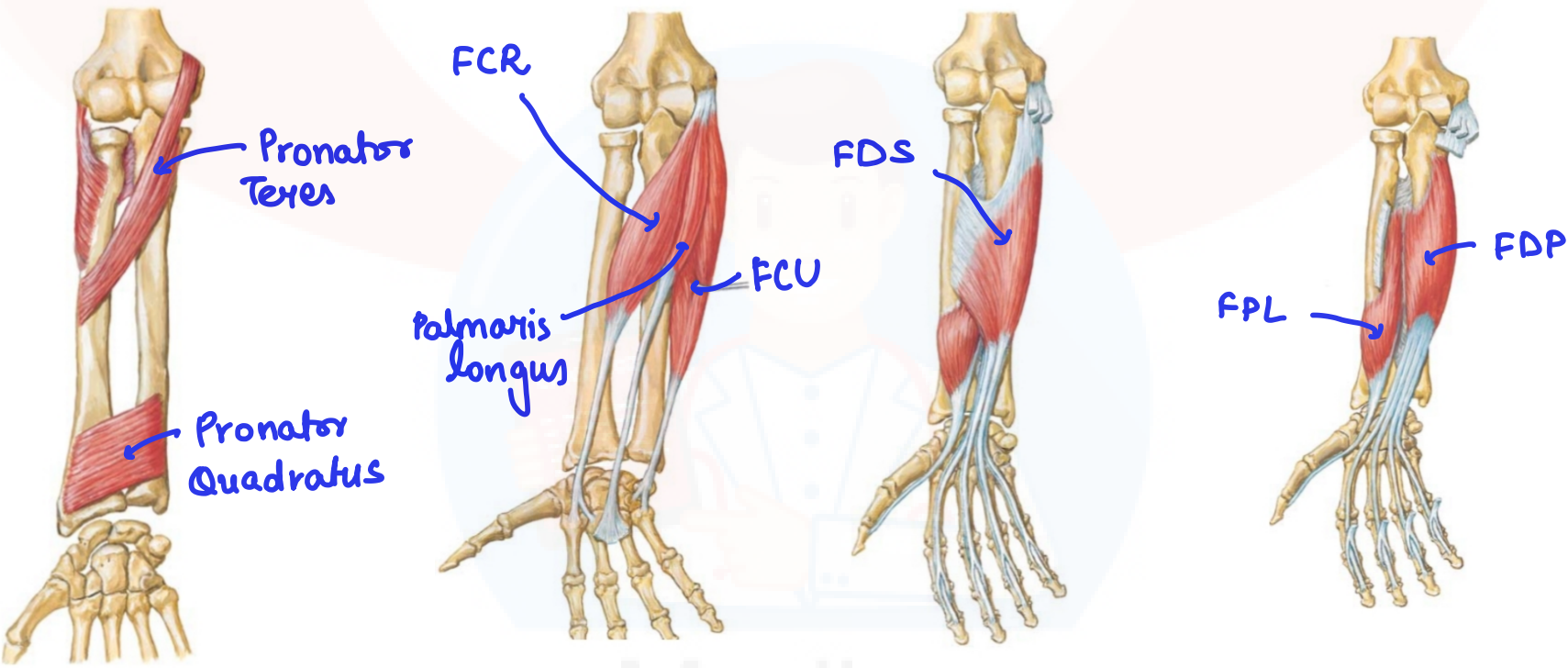

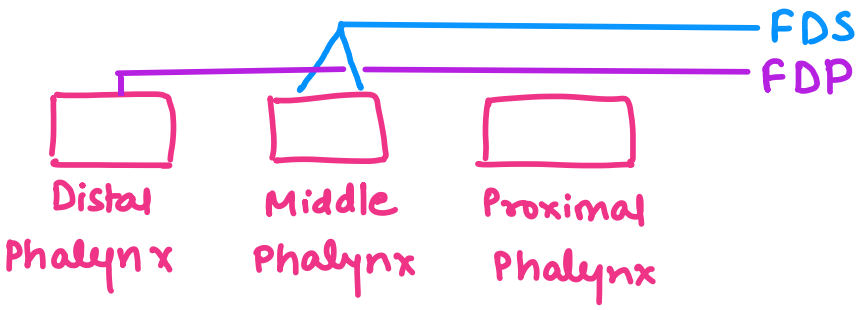

CARPAL TUNNEL



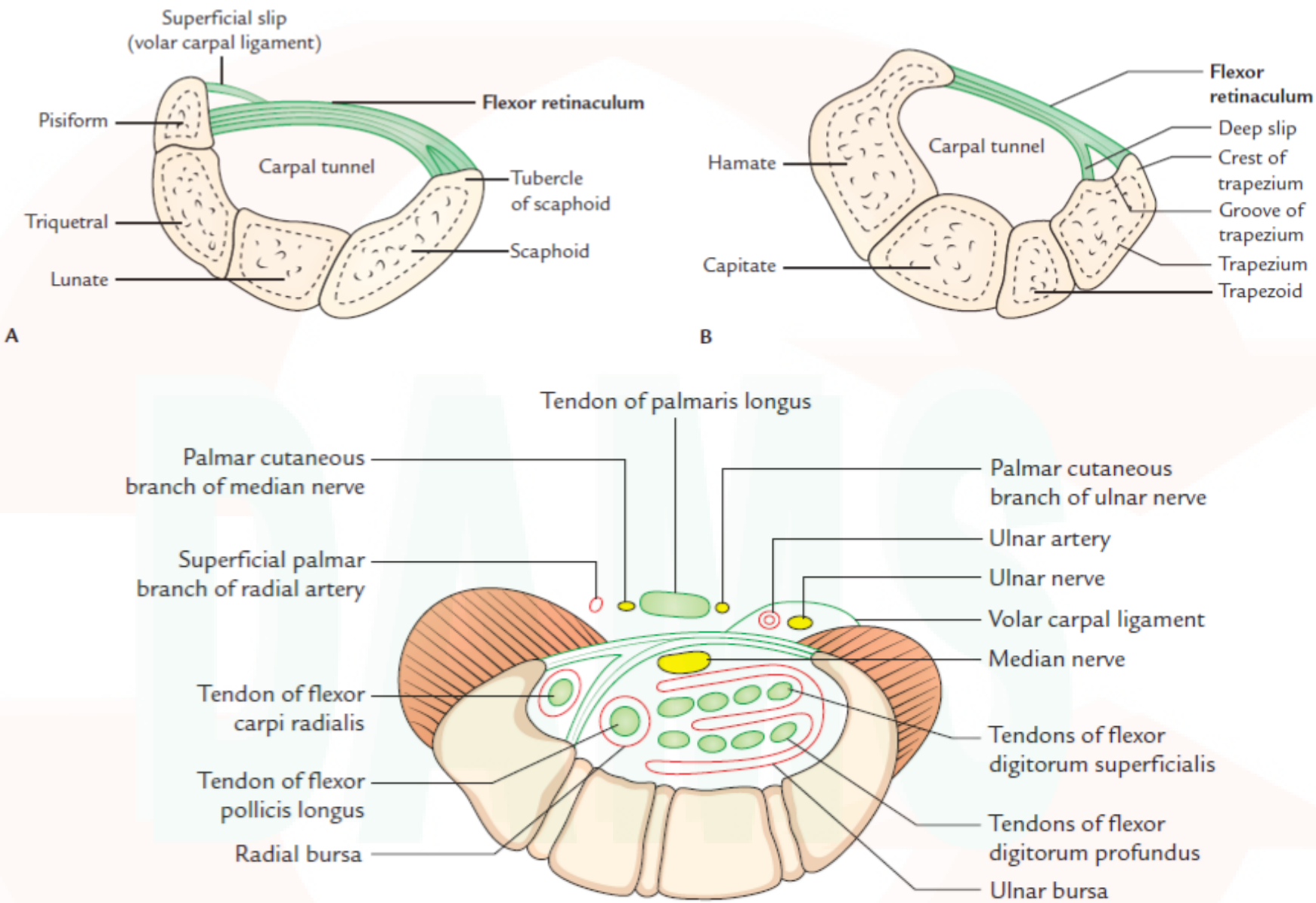

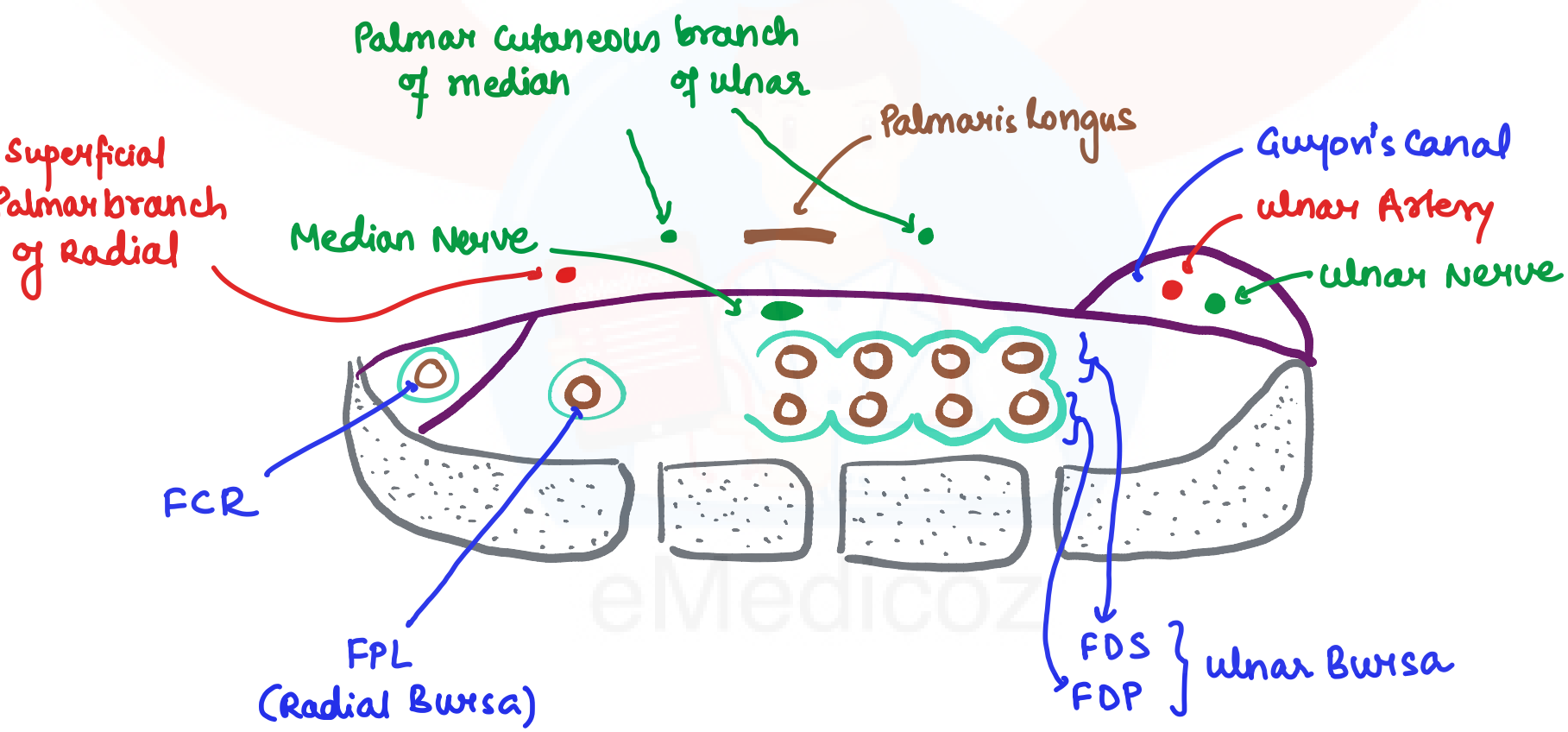

Carpal Tunnel Syndrome

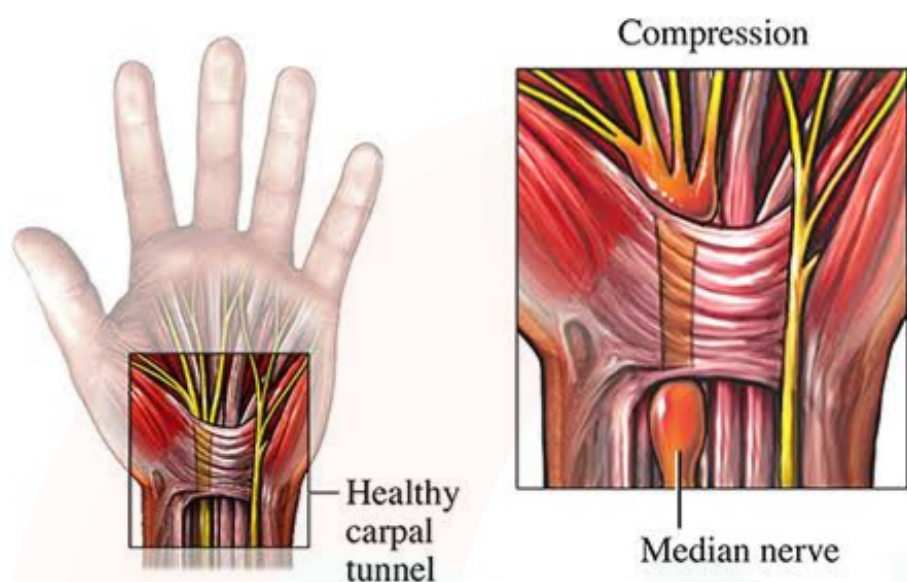

Symptoms of Carpal Tunnel Syndrome

- > Sensations of tingling
- > Aching
- > Burning
- > Numbness
- > Weakness in the hand



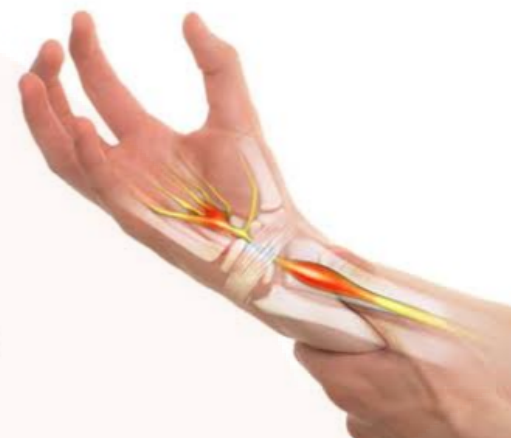

ANATOMICAL SNUFF BOX



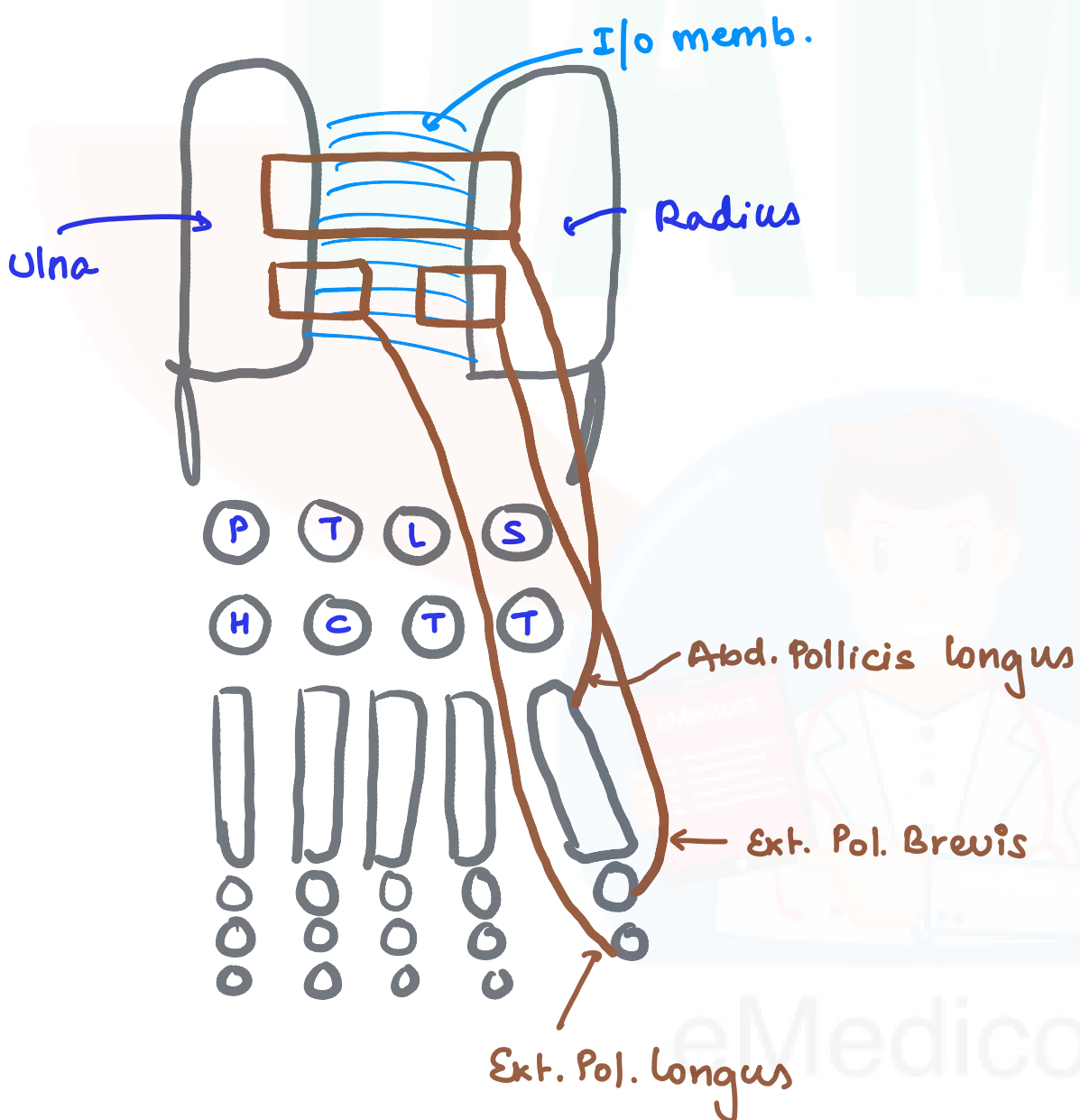

→ Ant./Lat = Ab PL
EPB

→ Post./Med = EPL

→ Floor = Radial styloid
Scaphoid
Trapezium
Base of 1st MC

→ Roof = cephalic vein
Sup. br. of Radial nerve

↓
4a cheiralgia

→ Content = Radial Artery

→ clinical Application :- H/o fall on outstretched hand. Tenderness @ Snuff box

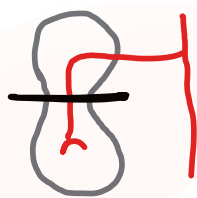

Scaphoid #

worried about Avascular necrosis
(C2 of blood supply in retrograde manner)



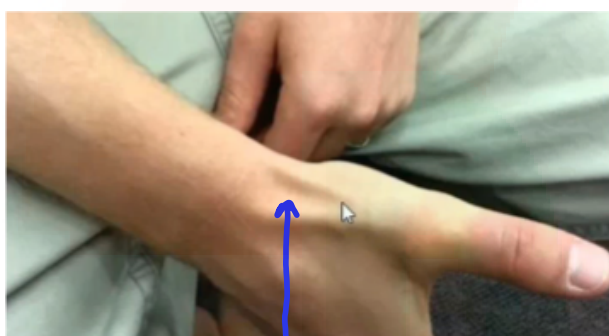

Snuff box



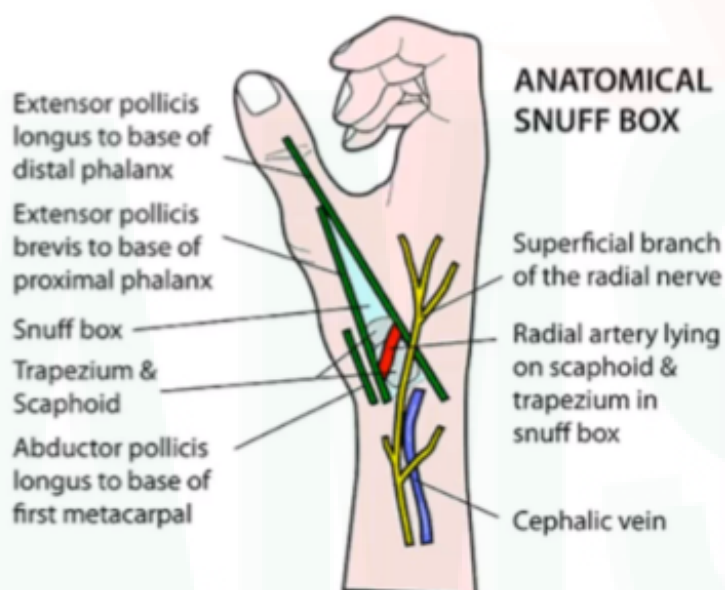

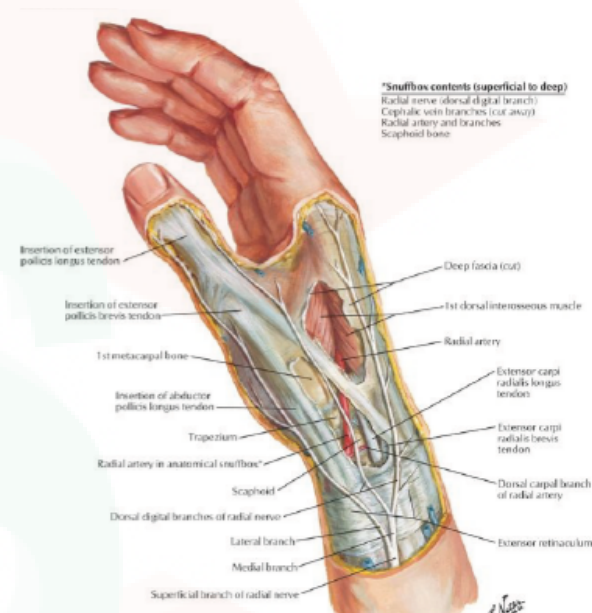

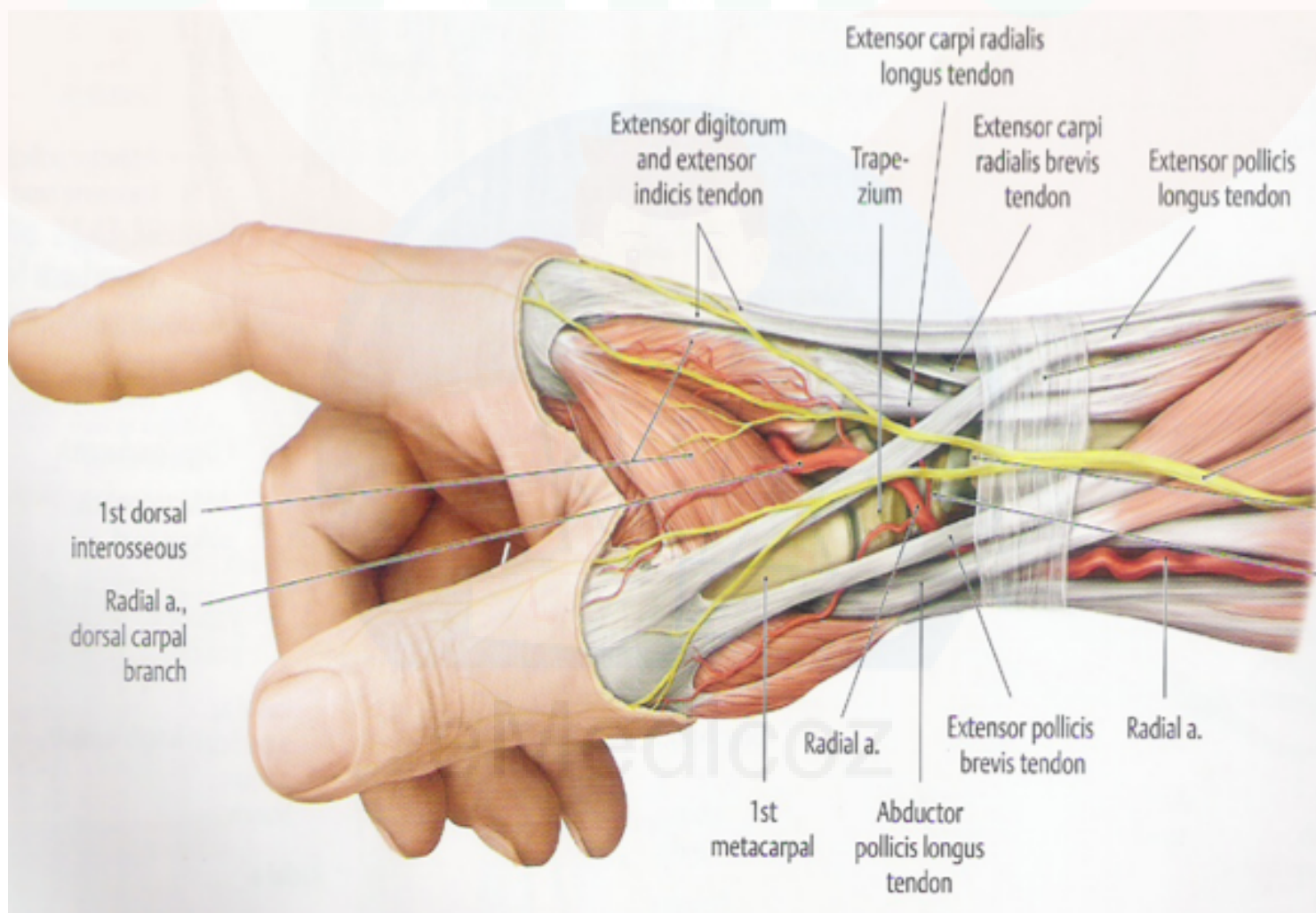

POSTERIOR FOREARM

Superficial (7)

Deep (5)

- Boil
- All
- Carp
- E

E

E

E

E

E

Brachioradialis
Anconeus
ECRL
ECRB
ECU
Ext. Digitorum
Ext Digiti minimi

- Suspend
- All
- Snuff box
- E

E

E

E

Supinator
Abd. PL
EPB
EPL
Ext. Indices

