

ARM

Ant. Arm → Musculocutaneous nerve

Arm

Forearm

Lat. Cutaneous
nervs of
forearm

B

B

C

Biceps

Brachialis

Coraco-
brachialis

↳ Peirced by
Musculocutaneous
nerve.

Radius

ulna

(musculocutaneous)

(musculocutaneous
+ Radial)





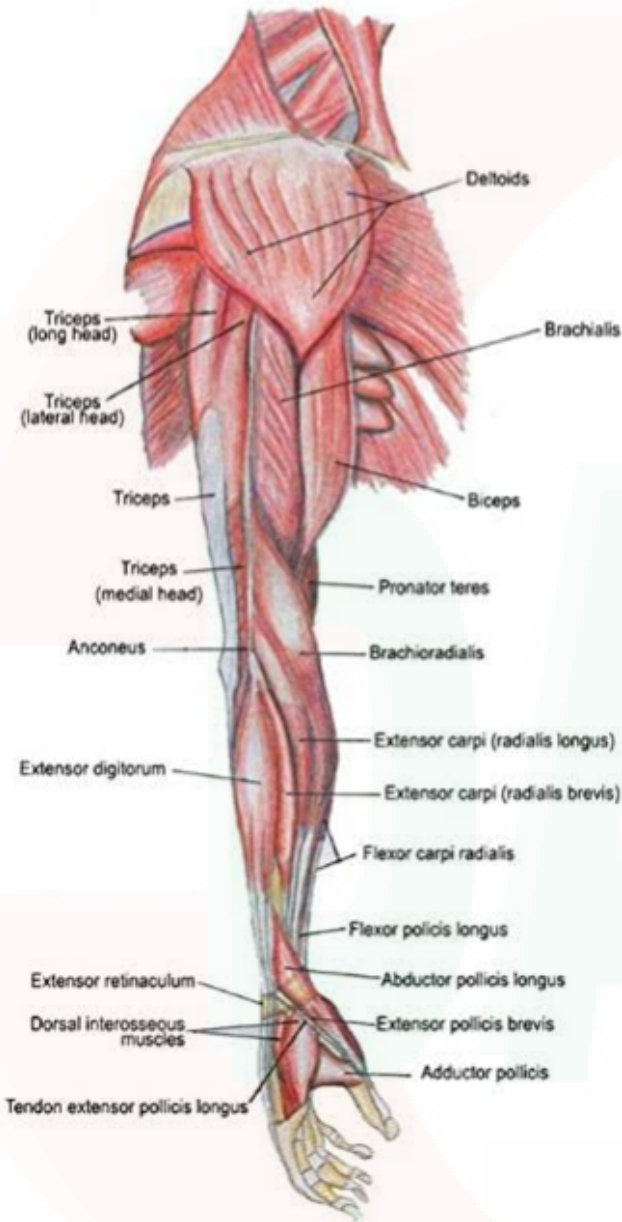

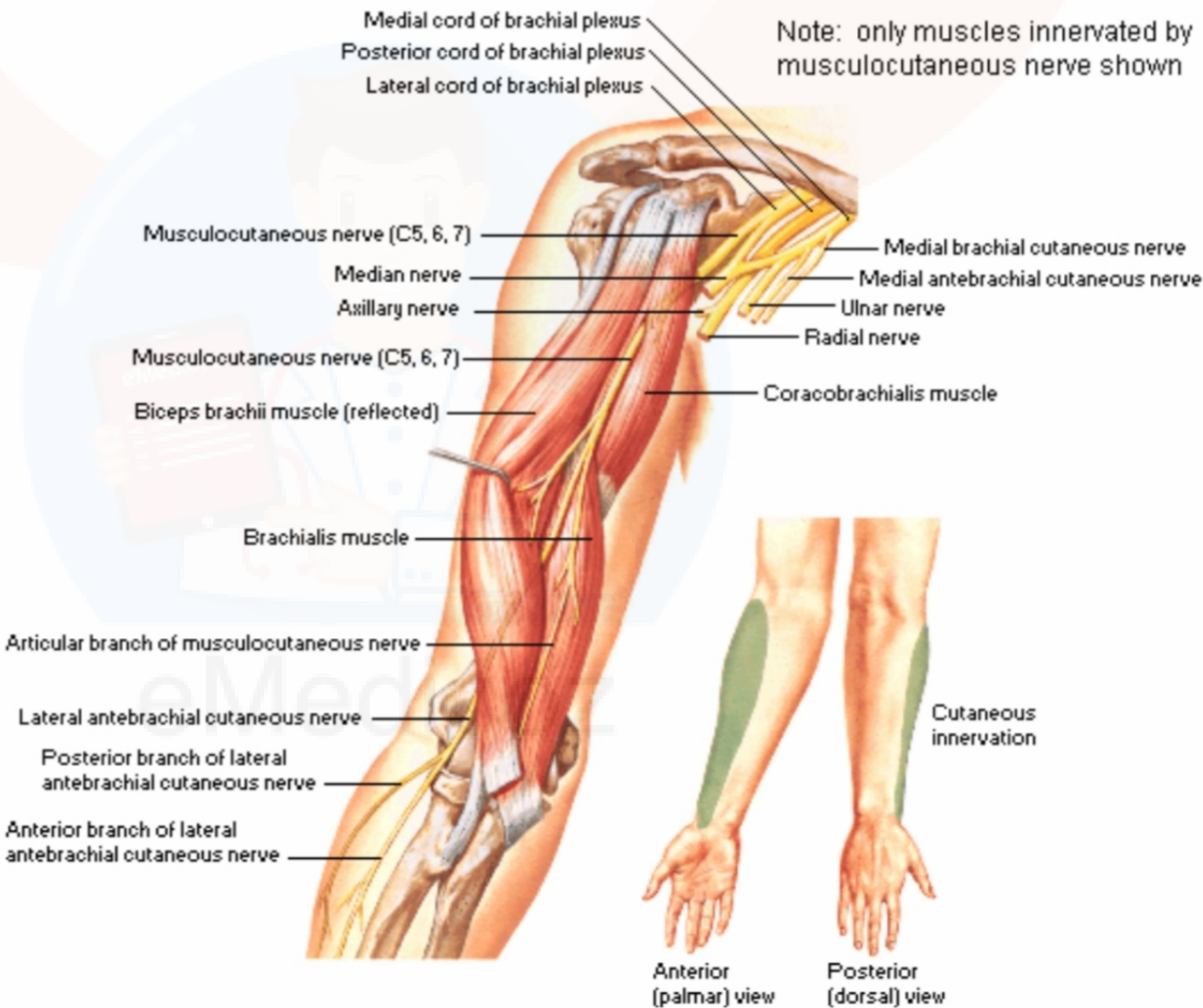

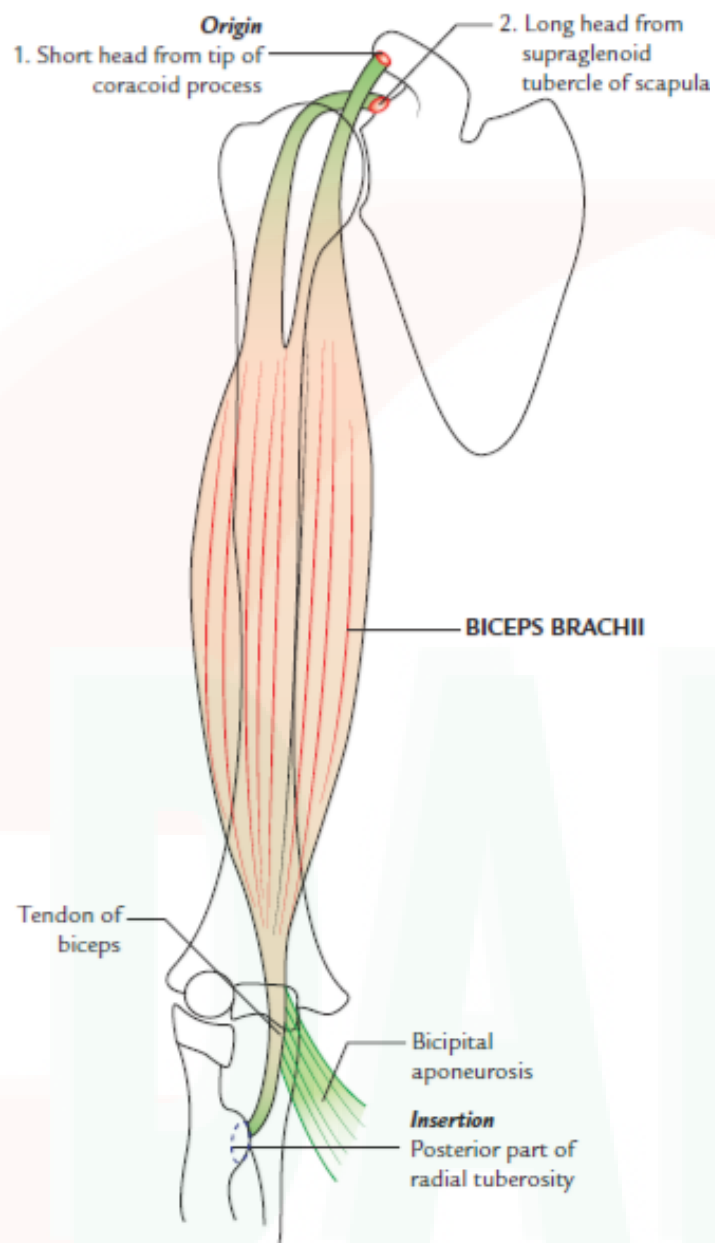

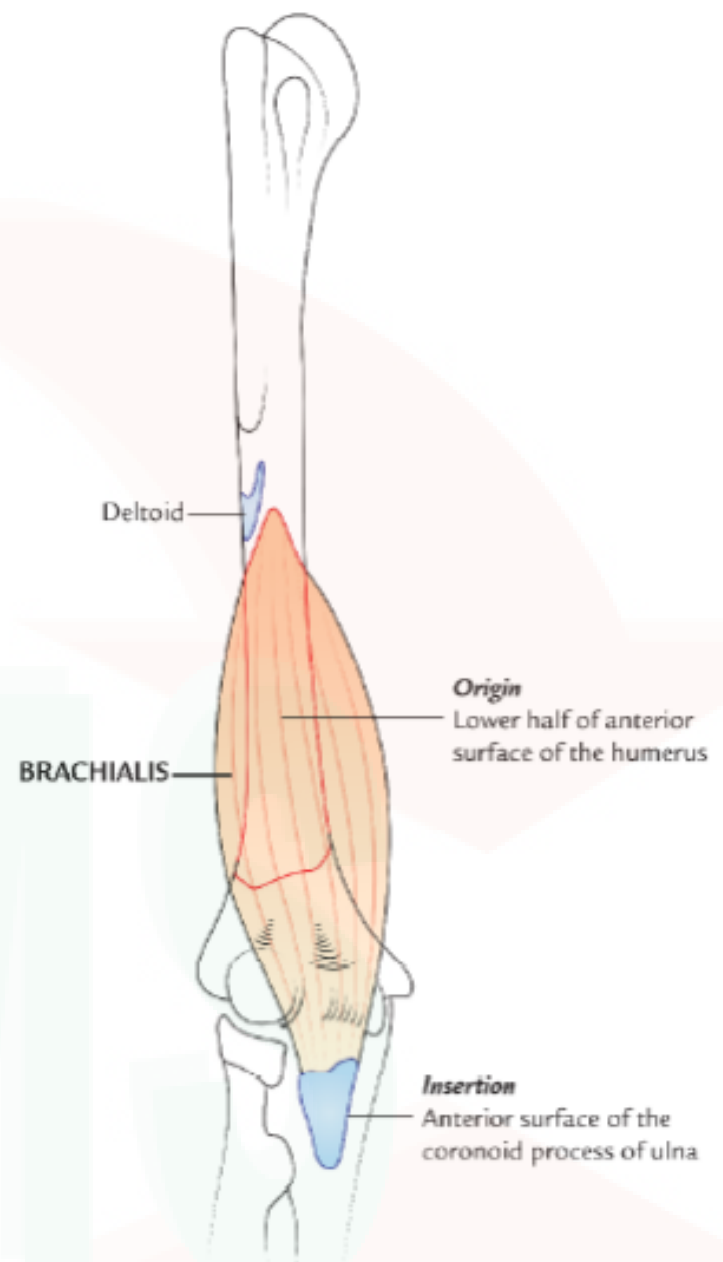

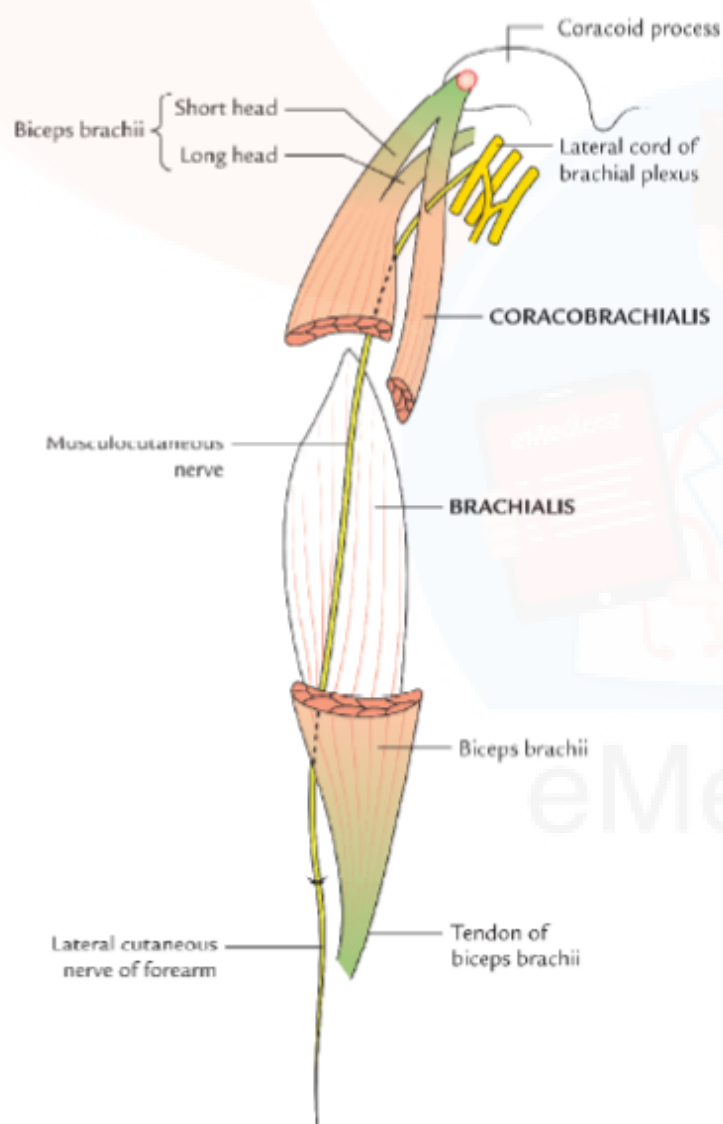

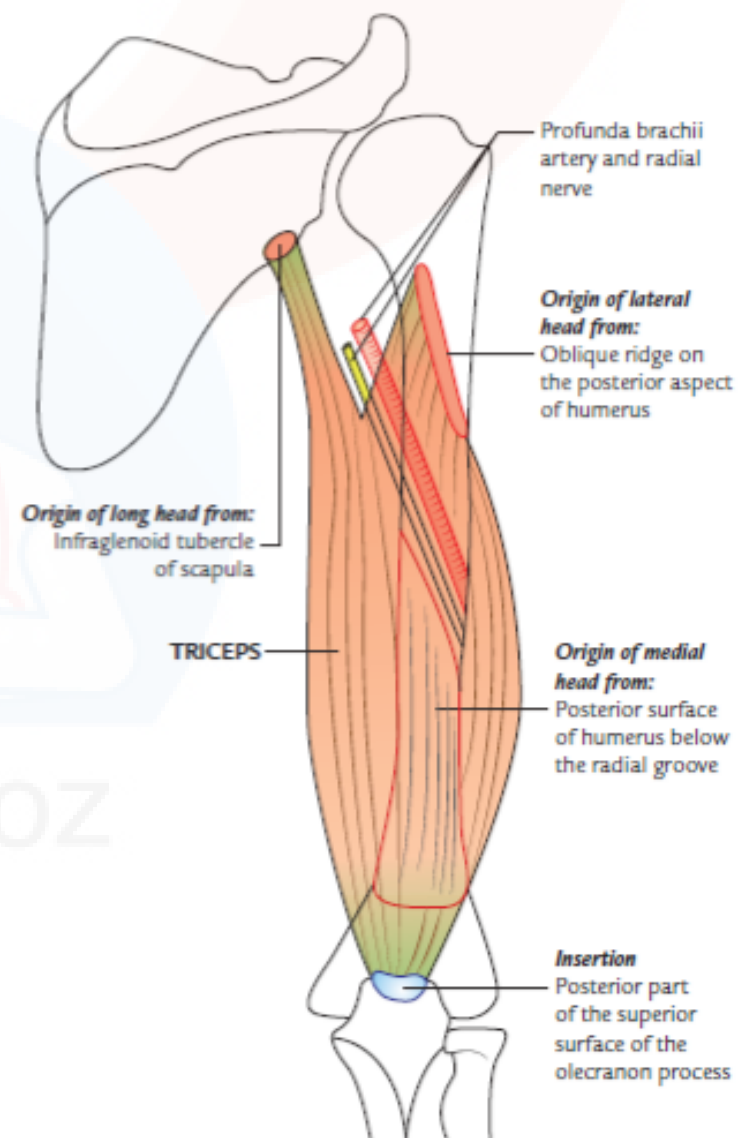

CUBITAL FOSSA





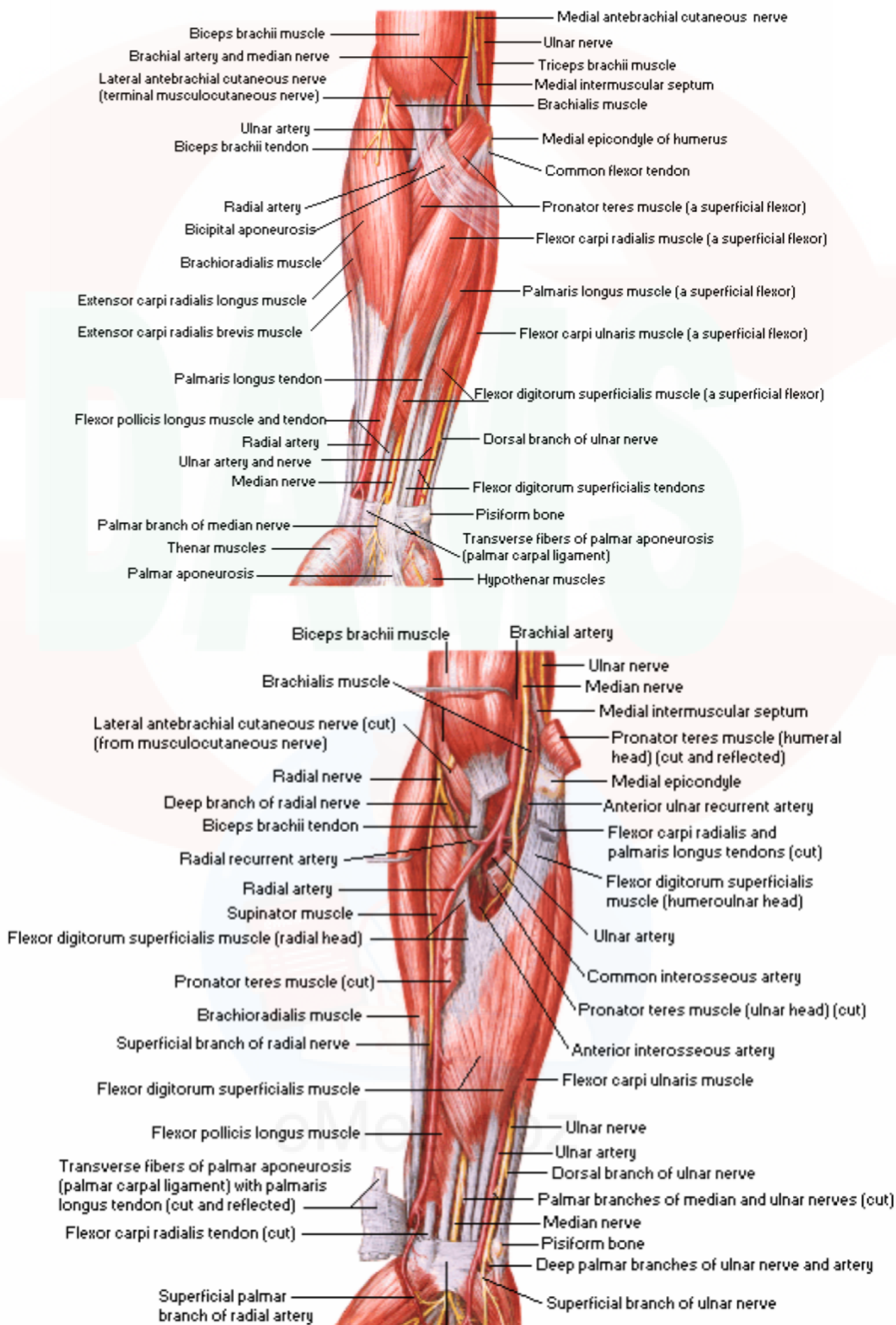

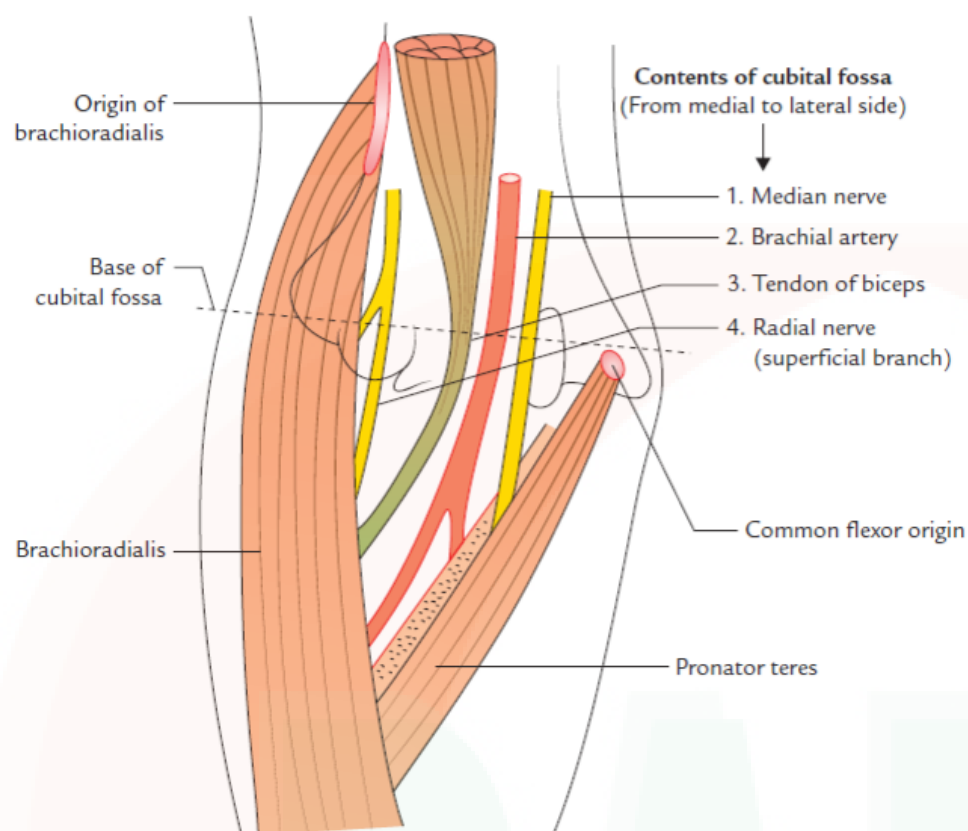

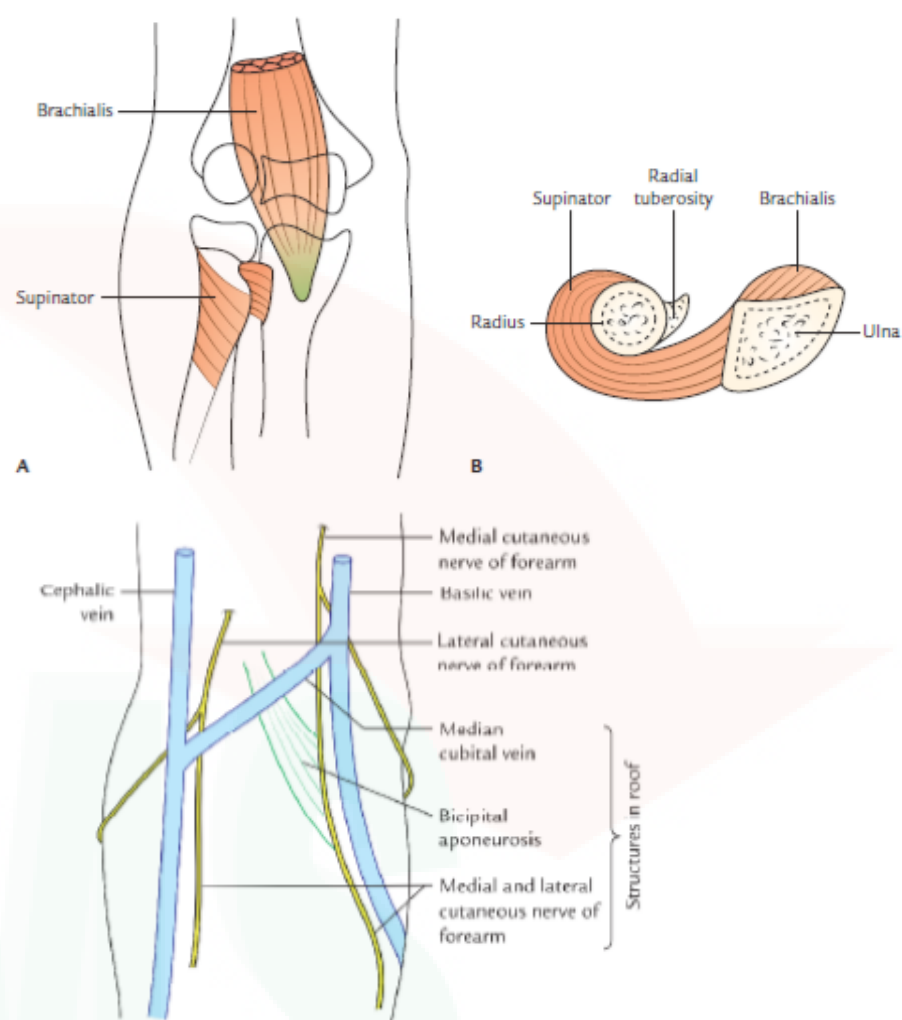

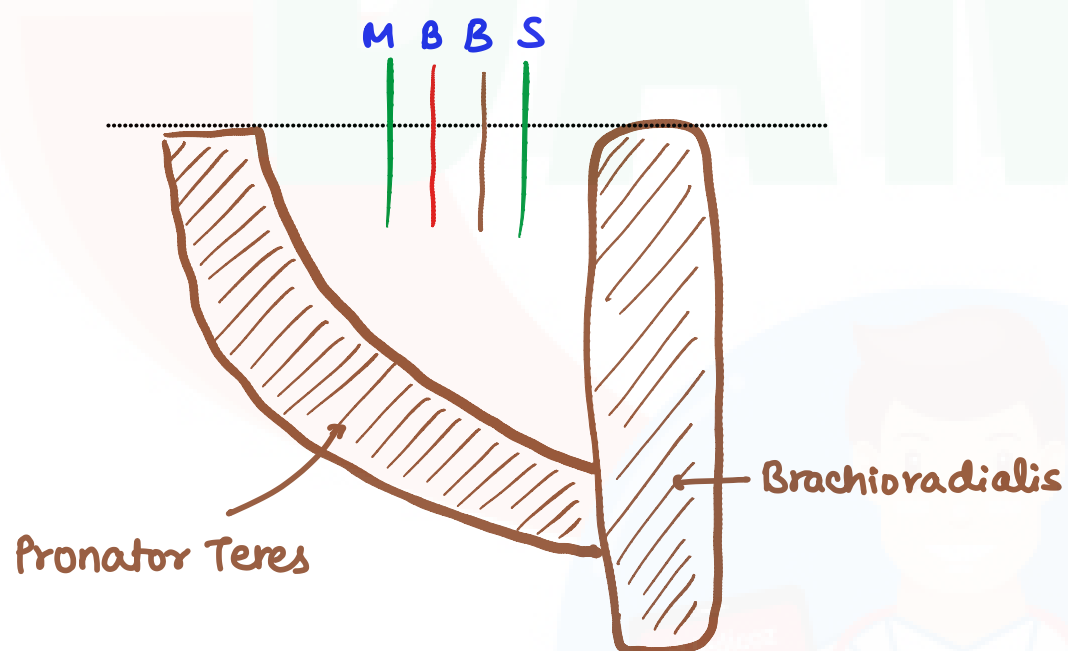

→ Contents :-

(M → L)

- M Median Nerve
- B Brachial Artery
- B Biceps Tendon
- S Superficial branch of Radial nerve

→ Floor :-

- Brachialis
- Supinator

→ Roof :-

- Median cubital vein