SQUAMOUS CELL CARCINOMA



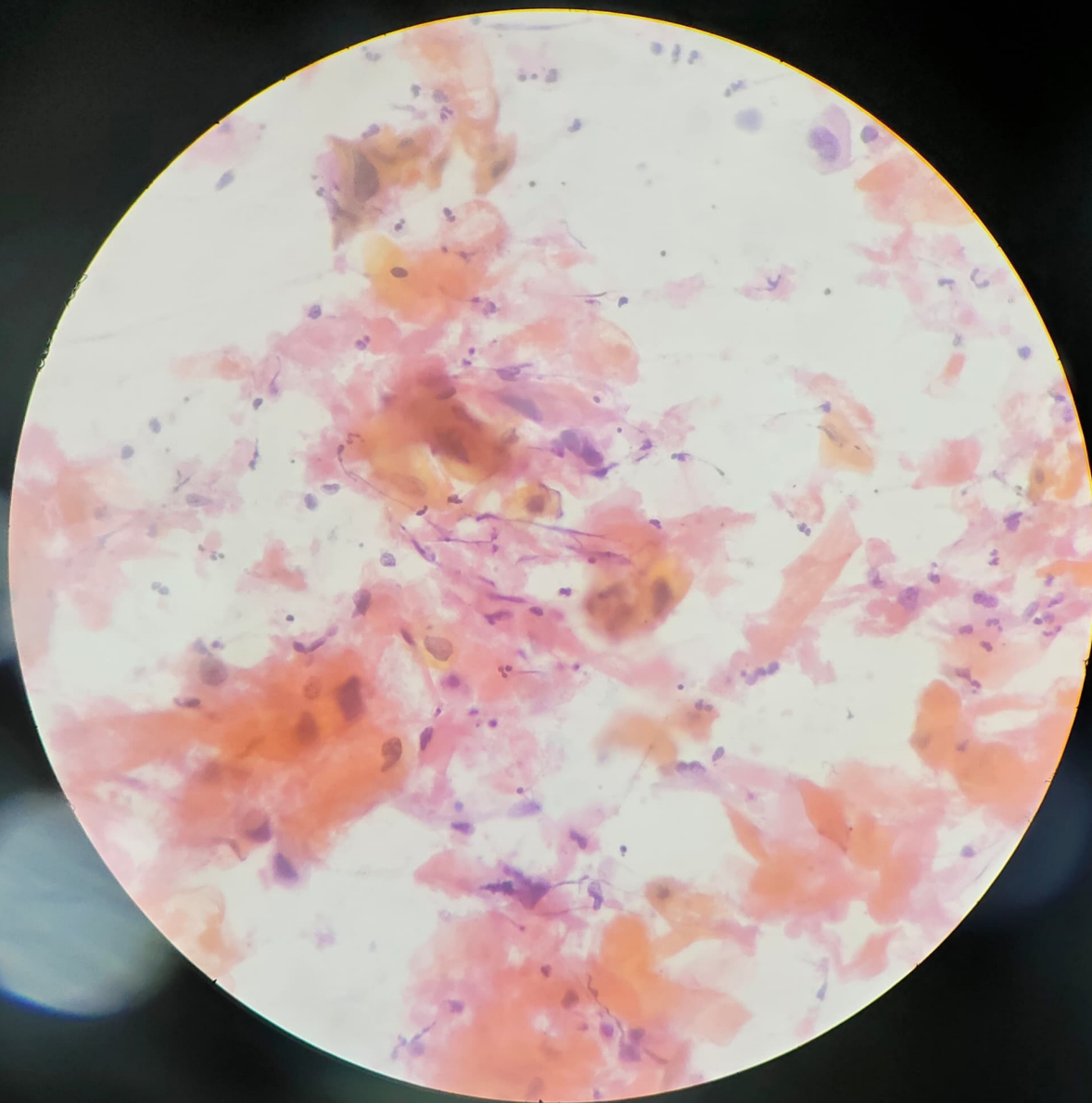

LABOMED



ATHEROMA



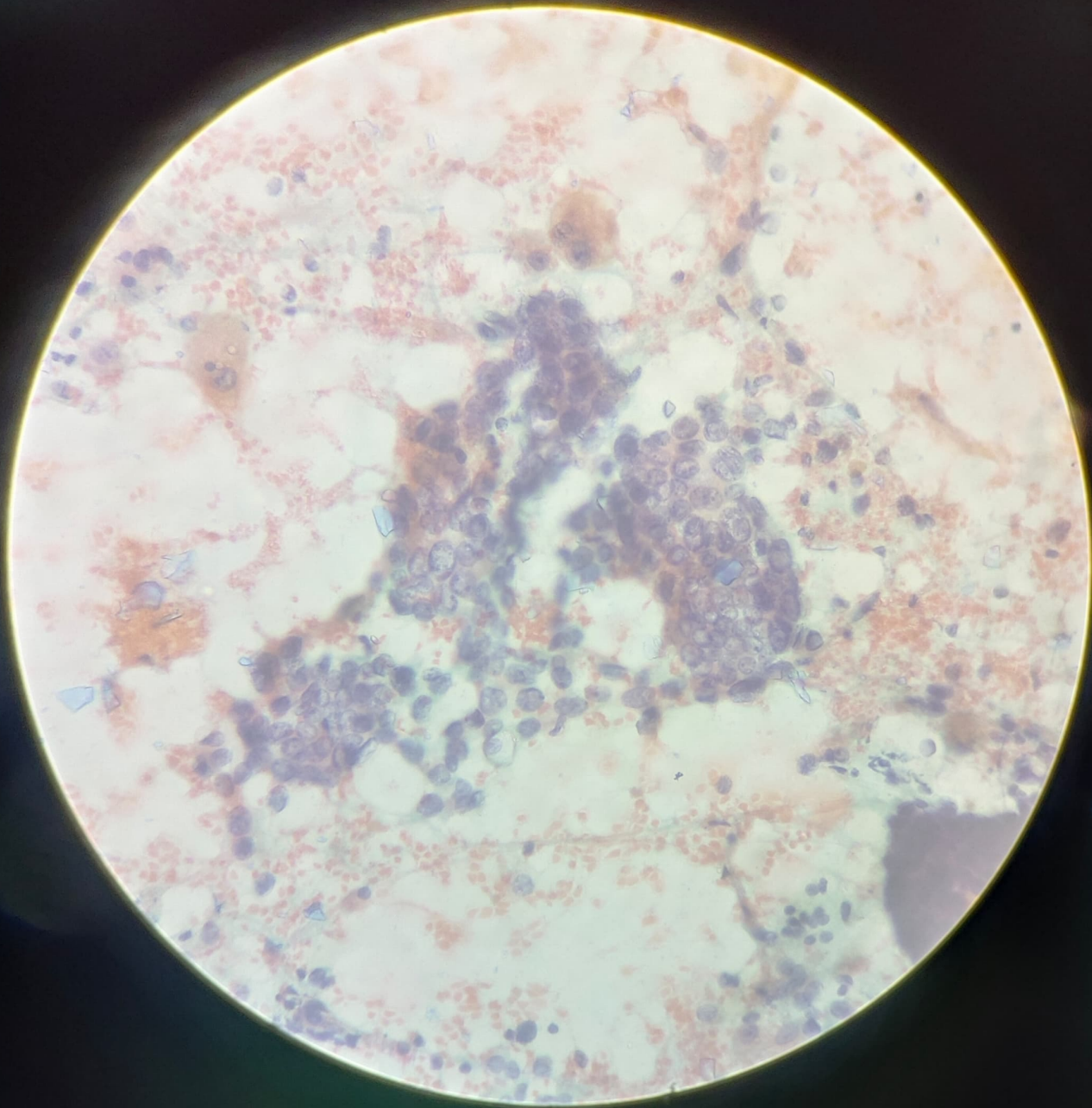

PAPILLARY
CARCINOMA
THYROID



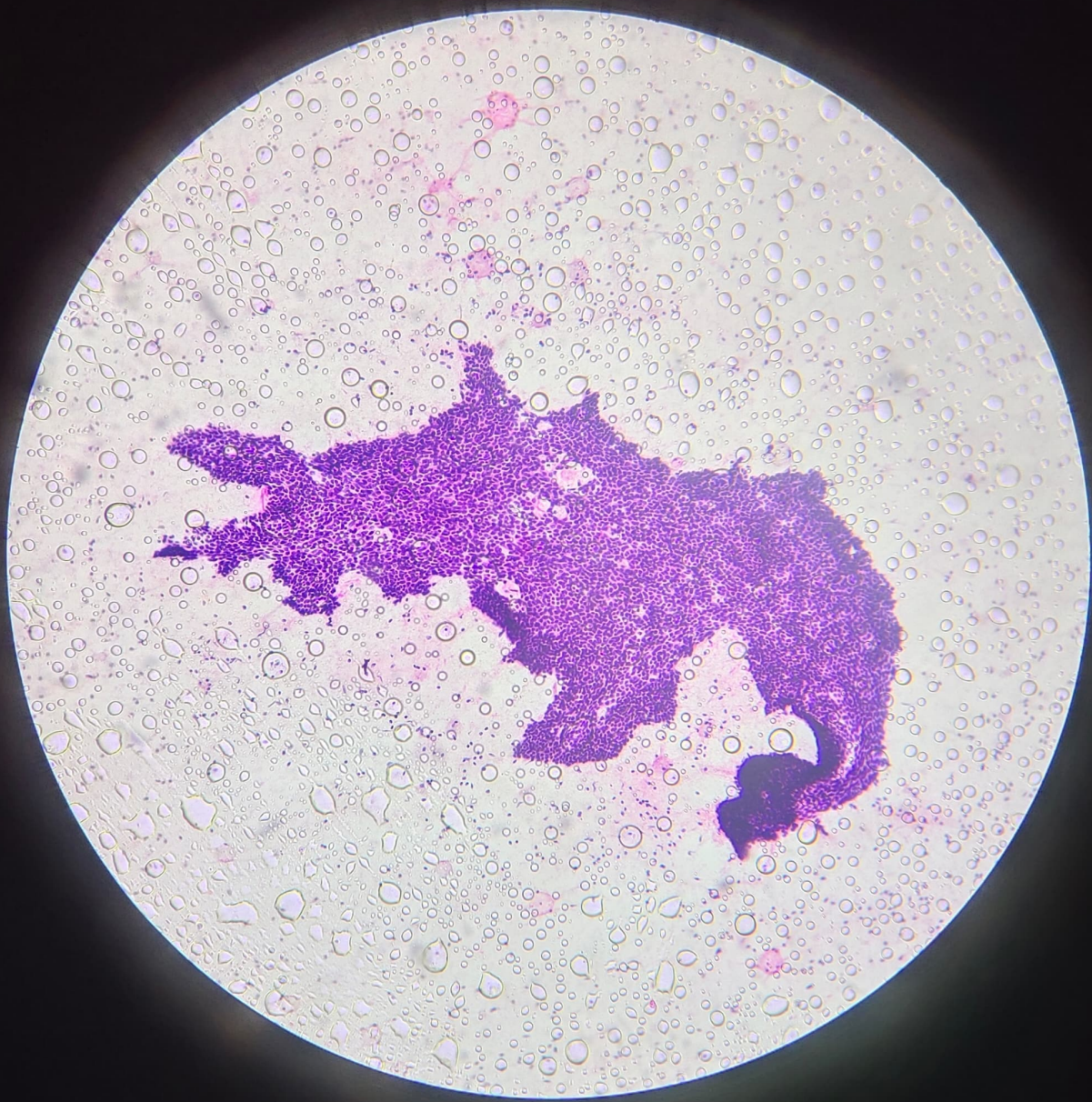

**FIBROADENOMA
BREAST**



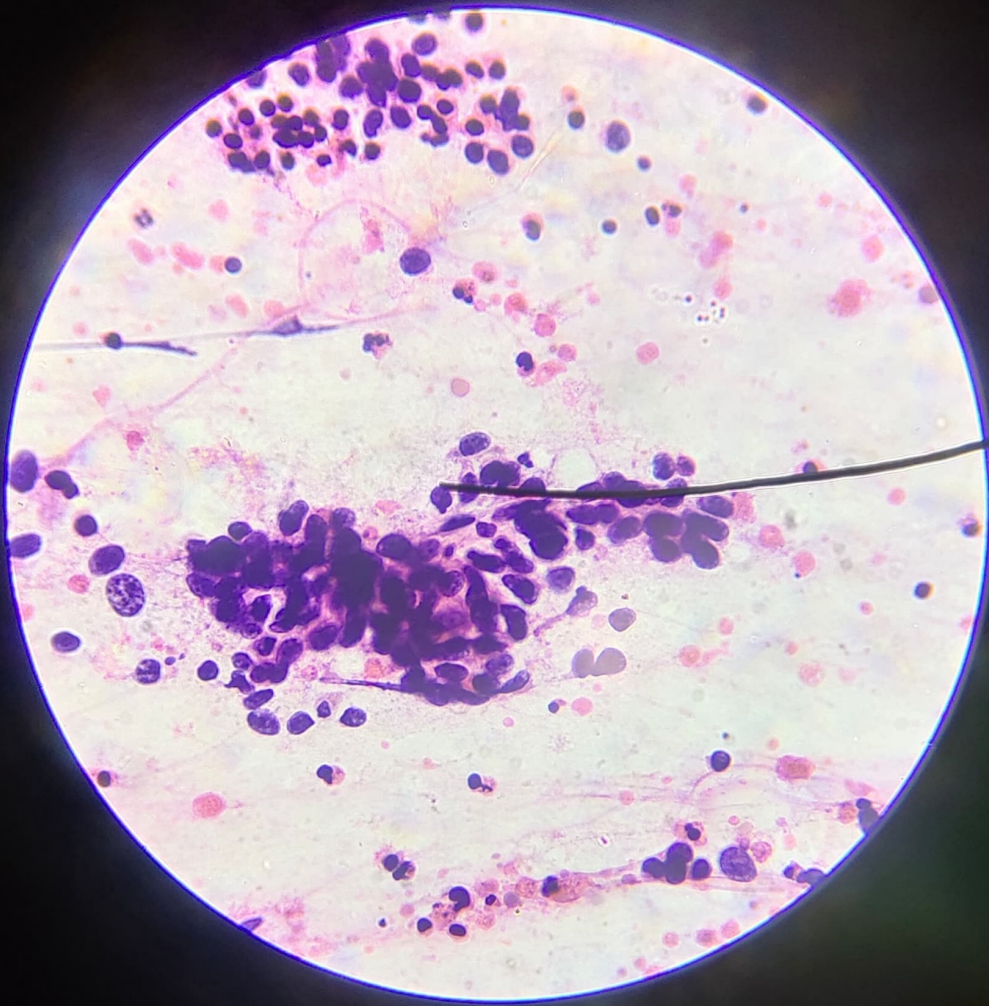

CARCINOMA BREAST

WET GANGRENE-
INTESTINE



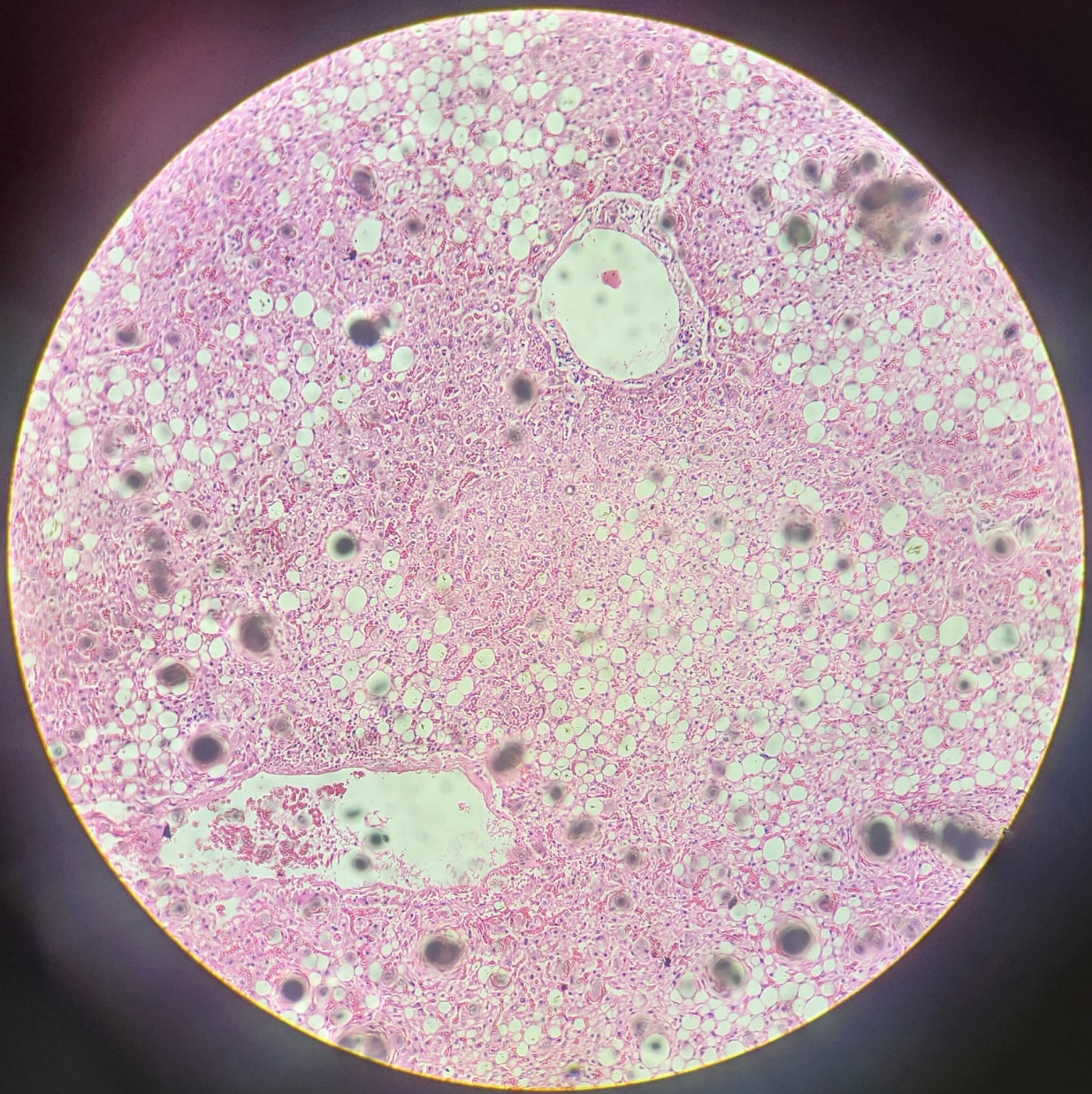

FATTY LIVER

CALCINOSIS CUTIS





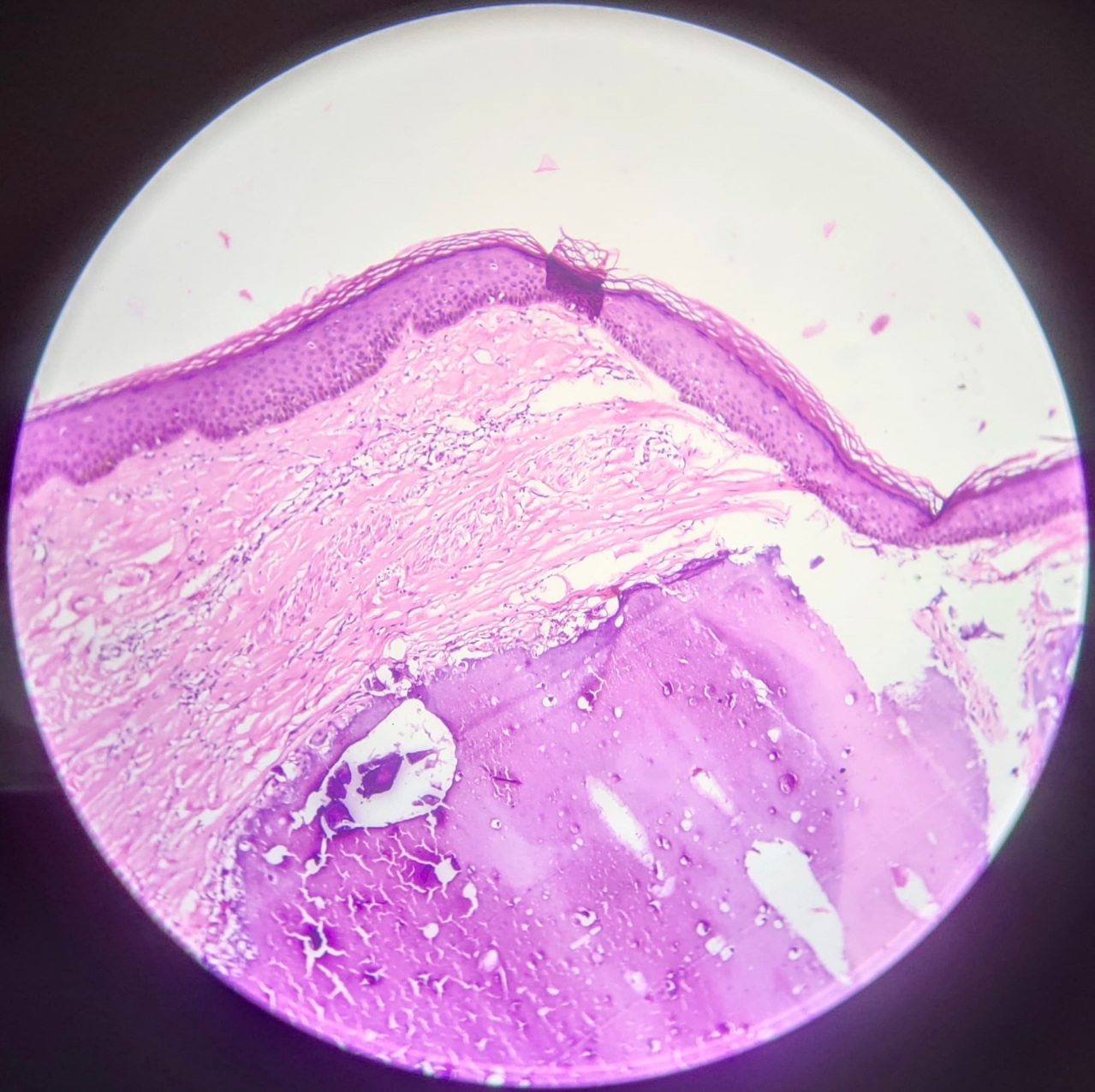

CALCINOSIS CUTIS



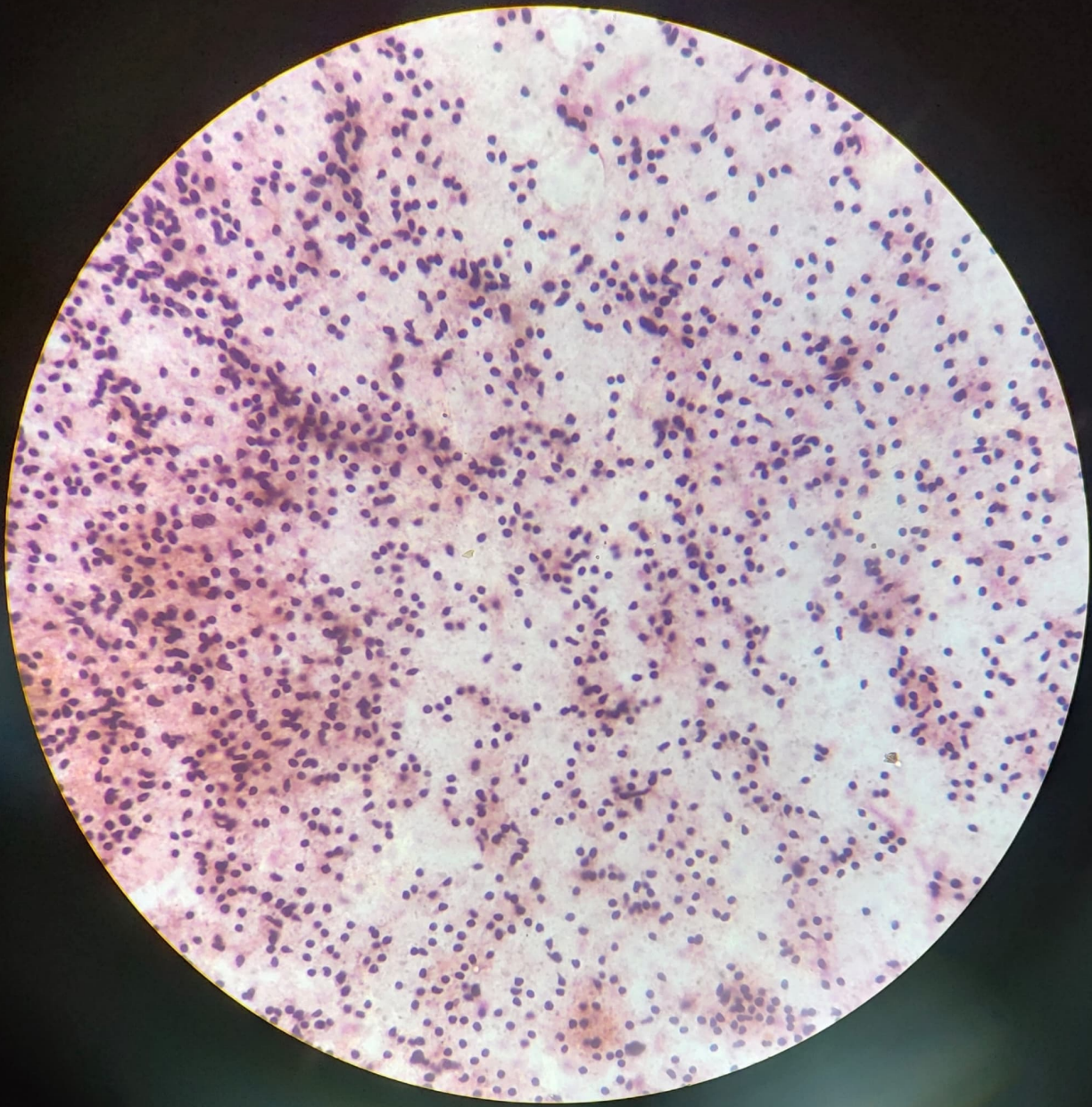

GRANULOMA
LYMPH NODE

A4

SMC KO HI
1/2 1/2 1/2

TUBERCULOUS
LYMPHADENITIS



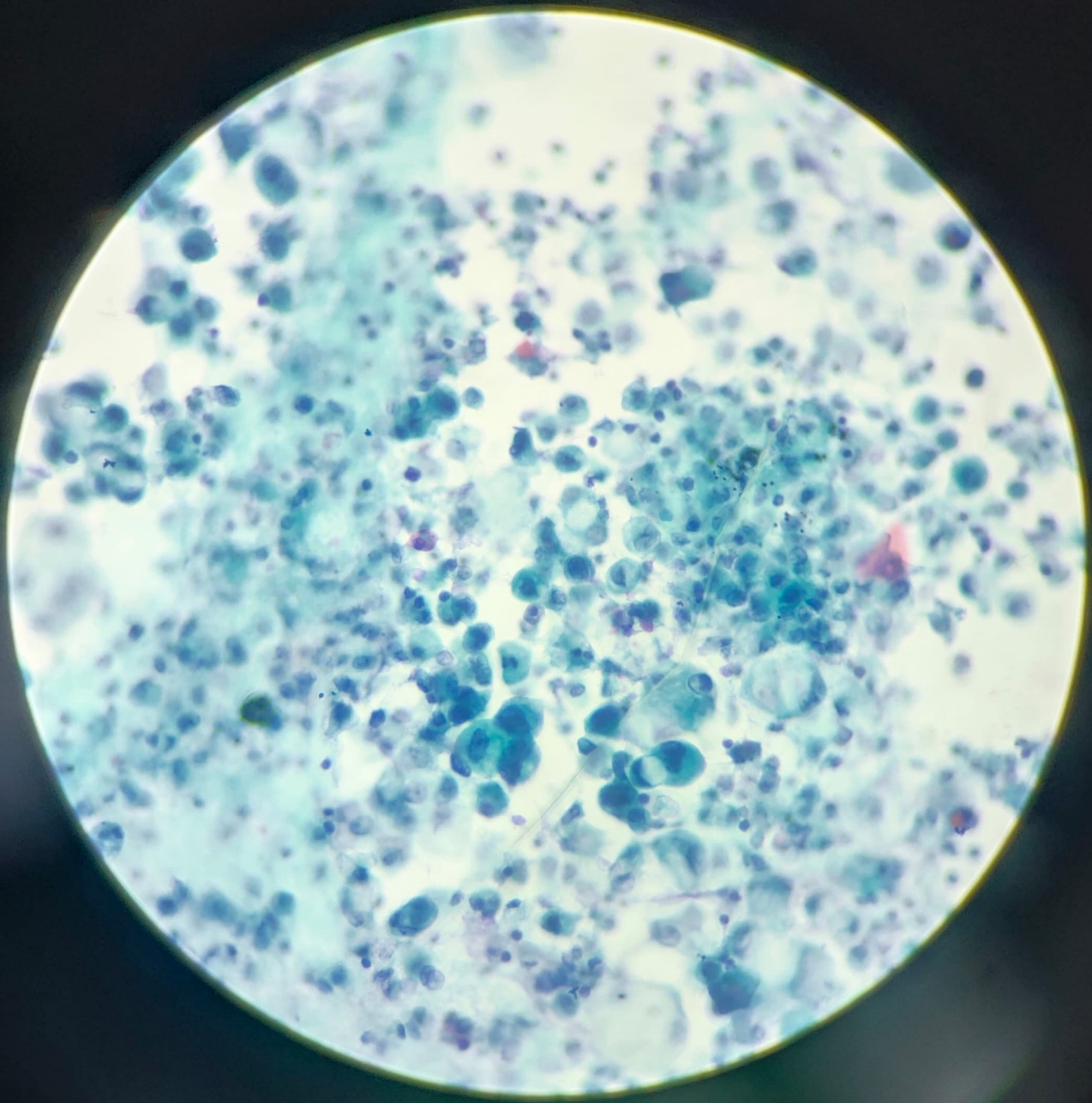

ADENOCARCINOMA



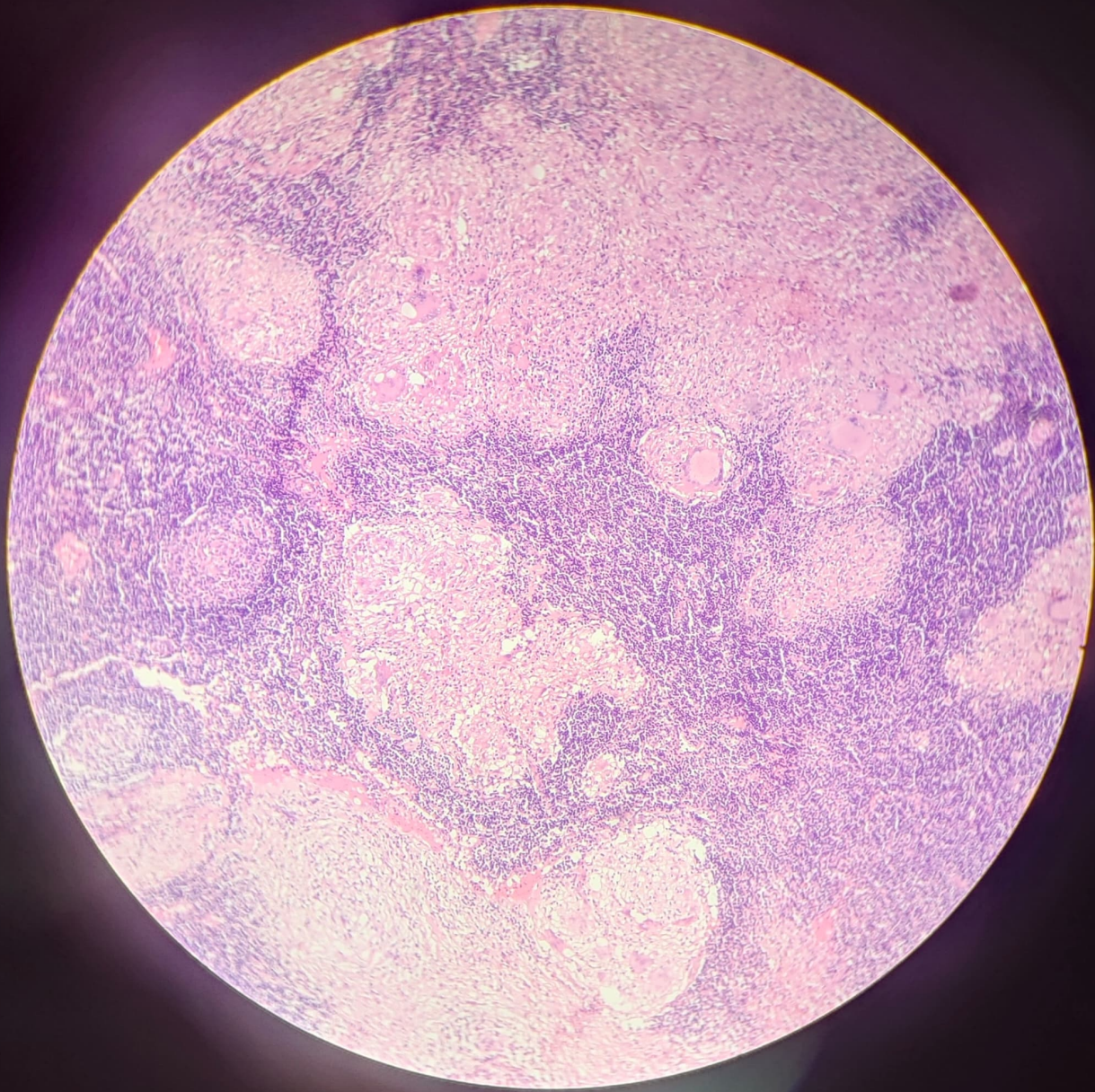

TUBERCULOUS
LYMPH NODE



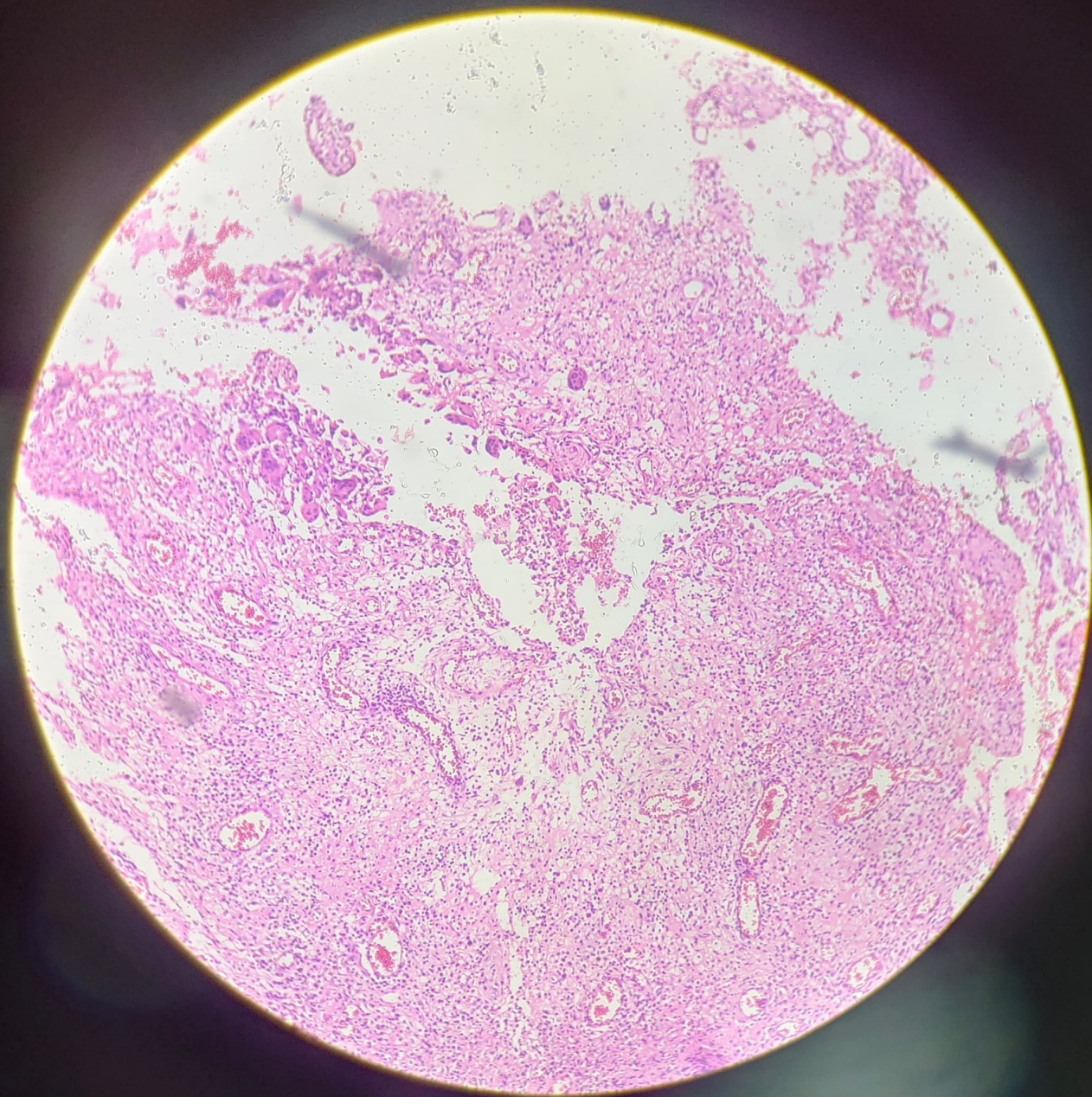

GRANULATION
TISSUE



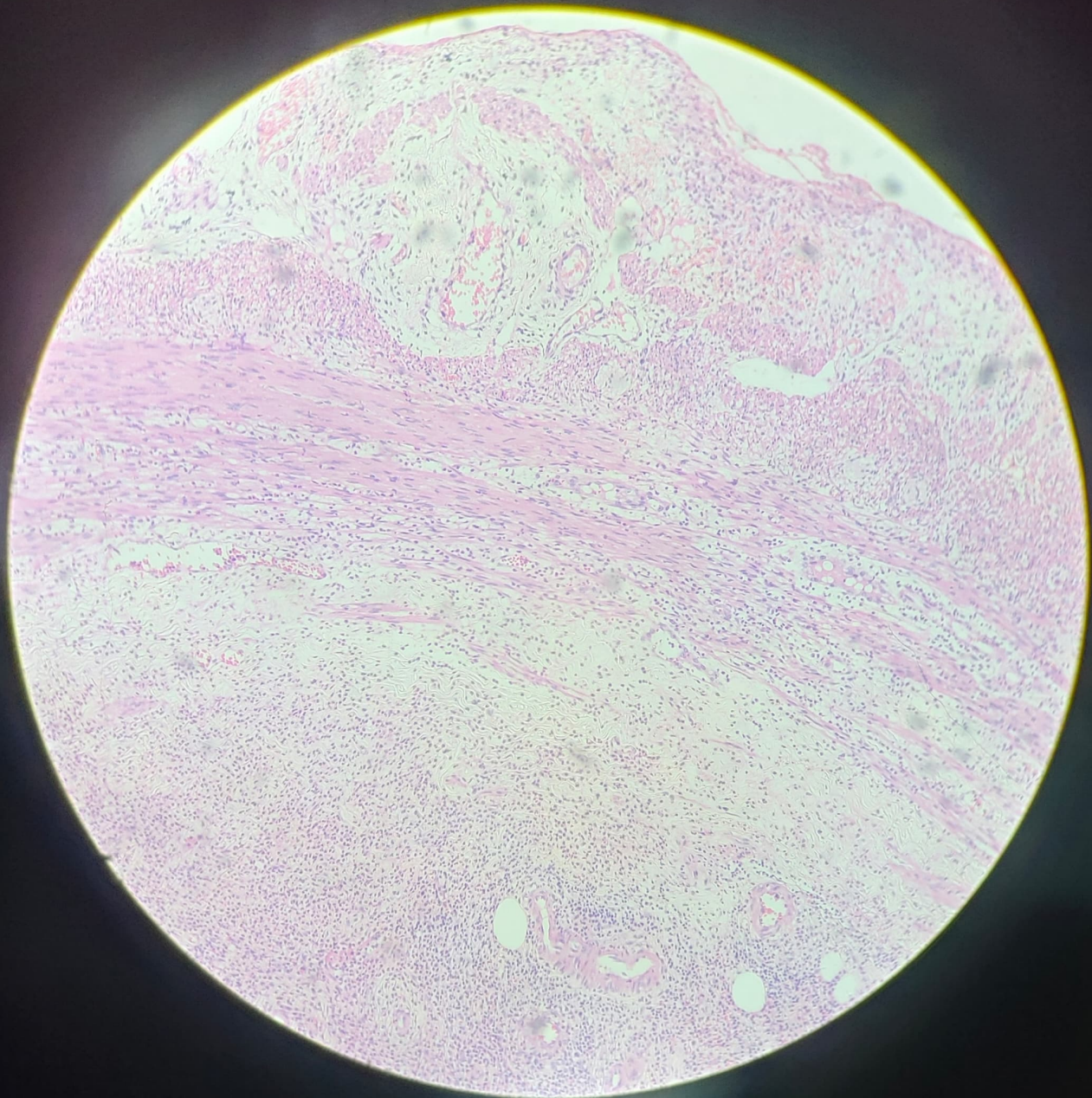

ACUTE
APPENDICITIS

80

LABORATORY



**ACUTE
APPENDICITIS**



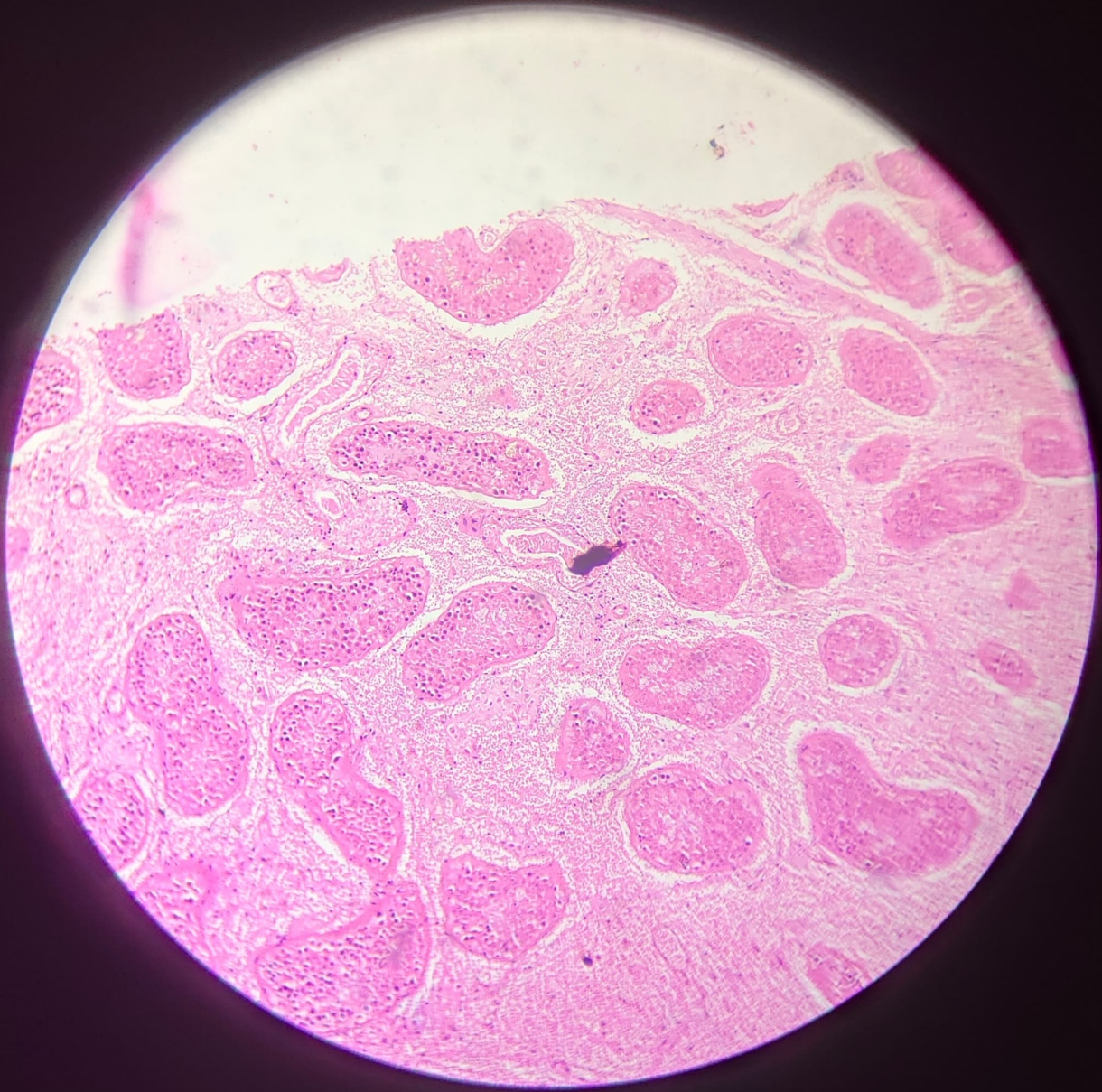

COAGULATIVE
NECROSIS IN
TORSION TESTIS

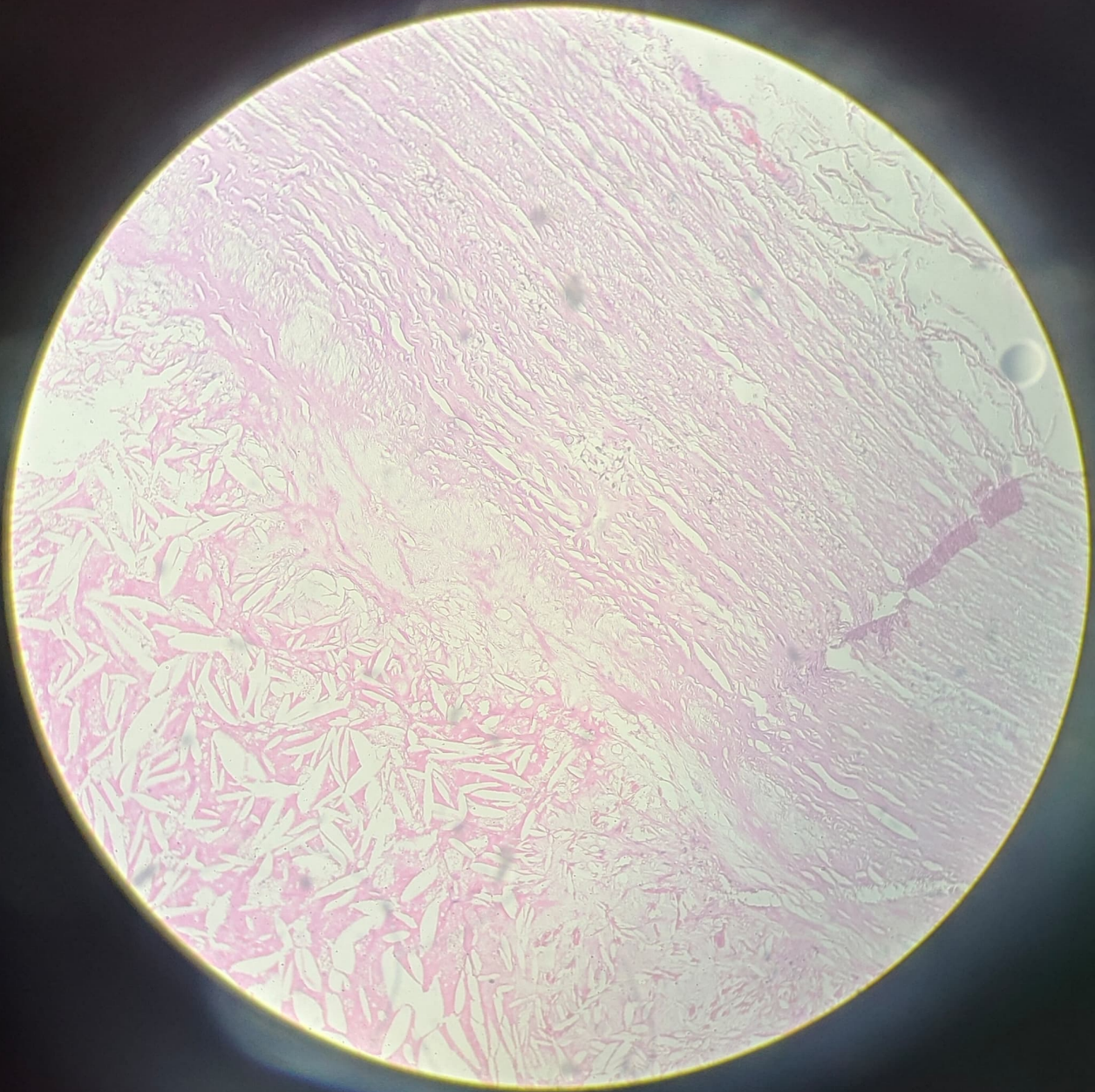

ATHEROMA

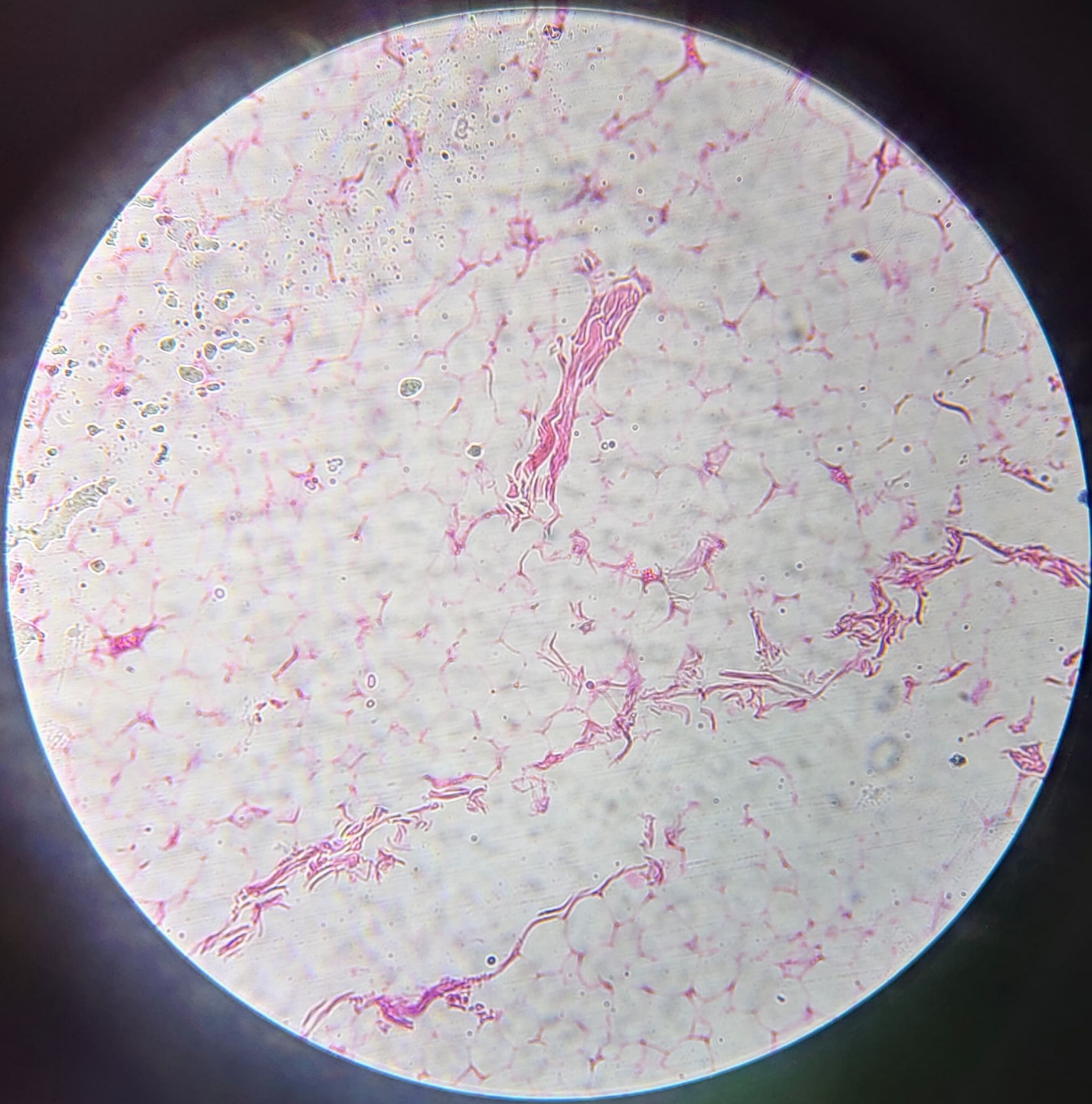

LIPOMA

lipoma
scar
ted



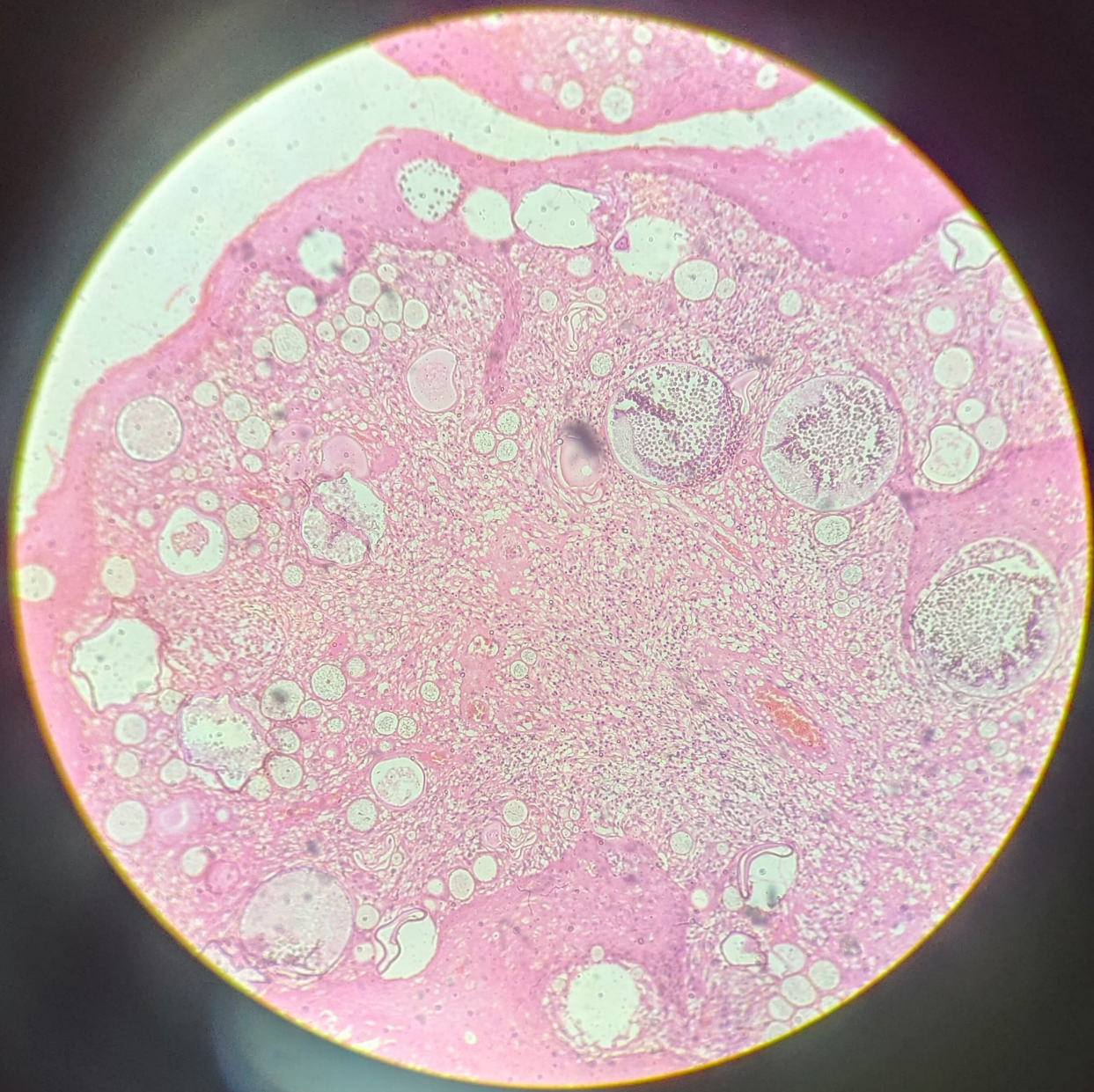

RHINOSPORIDIOSIS

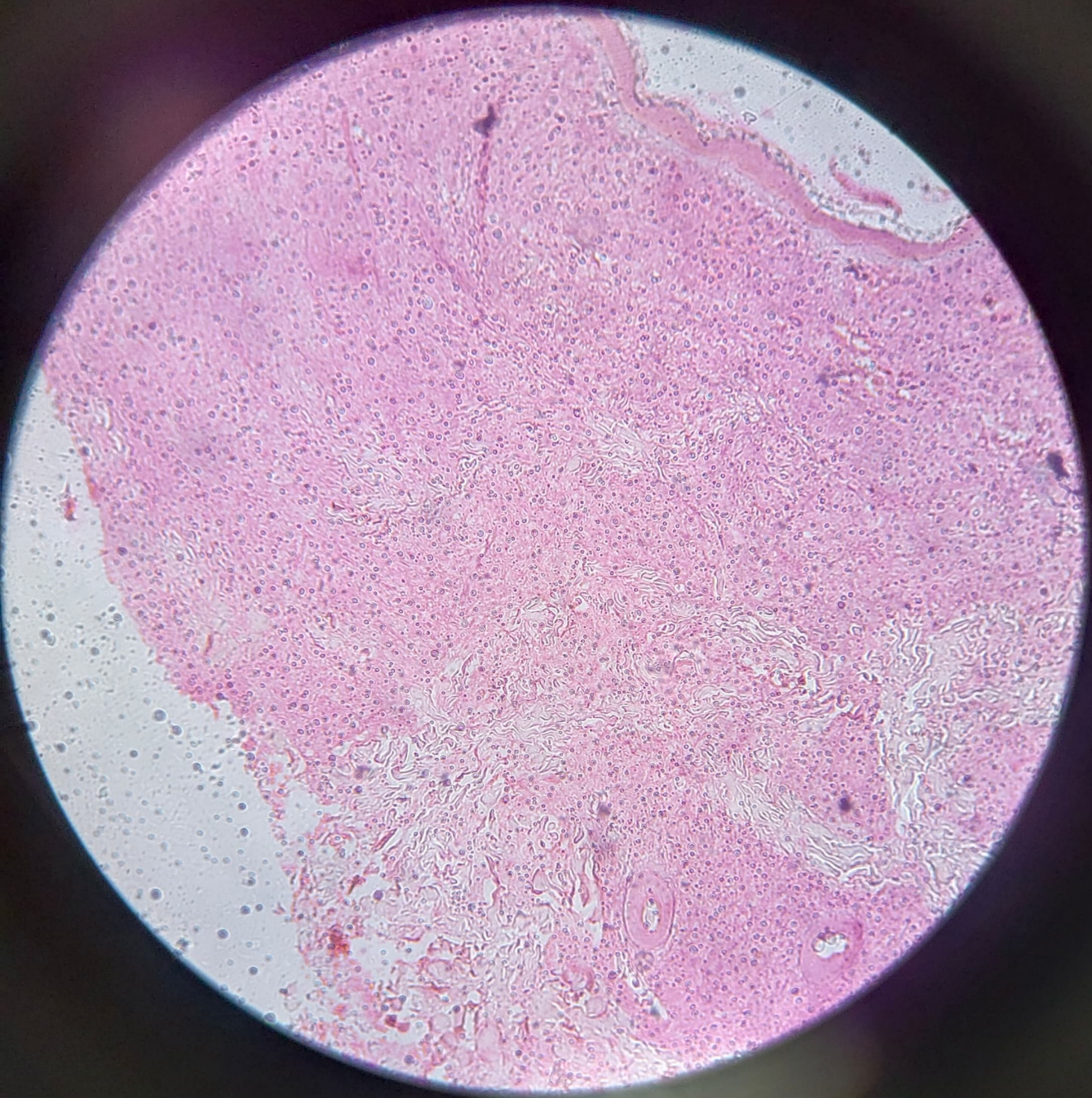

LEPROMATOUS
LEPROSY



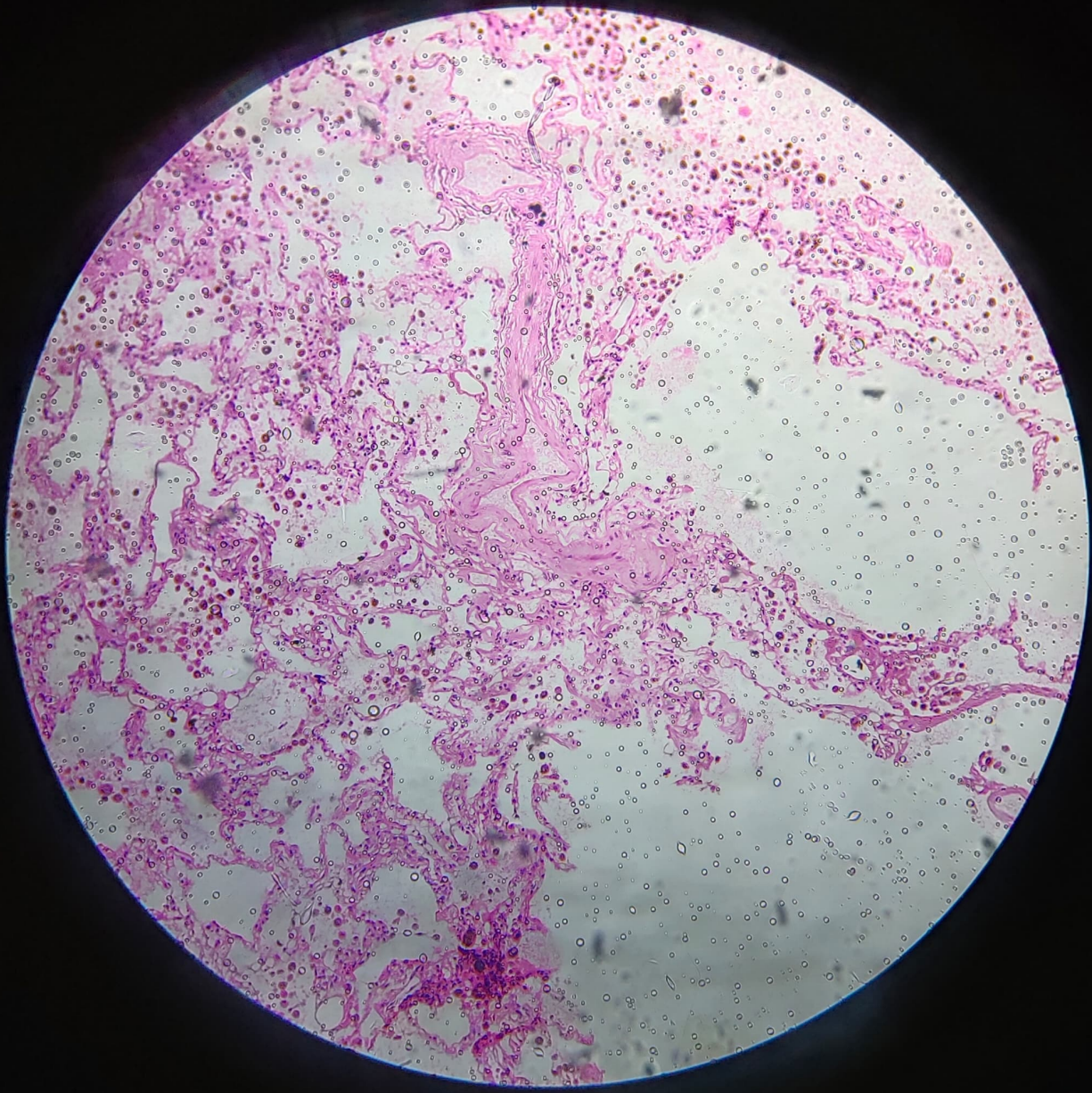

CVC LUNG

SEVERE INFLAMMATORY
NOTED IN THE
PULMONARY LUNG



LIPOMA